



โรงพยาบาลวชิรสารมี

HN : 0026159

AN :

1 หมู่ที่ 13 ตำบล บ้านนา อำเภอลำลูกกา จังหวัดปทุมธานี
พ.จ. 66140

Name : นางสมปอง อินทร์กัน

Age : 01-01-1965 (60 ปี)

Gender: Female

Location :

โครงการคัดกรองมะเร็งลำไส้

(Colonoscopy Screening)

Operation Date : 27-03-2568 15:05:58

Treatment Coverage :

Screening Report (Colonoscopy)

ENDOSCOPIST

นพ.ธิตินันท์ เพชรดี

ASSISTANTS

N/A

ATTENDENT

PATIENT IN: 15:05:58

OPERATION TIME : 15:05:58 - 15:14:39 (8 Minutes)

WITHDRAWAL TIME : - 15:14:39 (914 Minutes)

INSERTION TIME : 15:05:58 - 00000000 (905 Minutes)

PLACE :

ENDOSCOPE USED : medica SN 00000 [medica]

BRIEF HISTORY :

INDICATION : CRC screening

ANESTHESIA : IV sedation

MEDICATION : Propofol 80 mg.

Dormicum 1 mg.

Fentanyl 50 mcg.

BOWEL PREPARATION : None

TECHNIQUE : None

FINDINGS:

Anal canal:

Normal

Rectum:

Normal

Sigmoid Colon:

Normal

Descending Colon:

Normal

Splenic flexure:

Normal

Transverse Colon:

Normal

Hepatic flexure:

Normal

Ascending Colon:

Normal

Appendiceal Orifice:

Normal

Cecum:

Normal

Terminal ileum:

Normal

POST-DIAGNOSTIC

Normal Colonoscopy

PROCEDURE

4523 Colonoscopy

COMPLICATION : None Complication

ESTIMATED BLOOD LOSS : N/A

BLOOD TRANSFUSION : N/A

PLAN : N/A



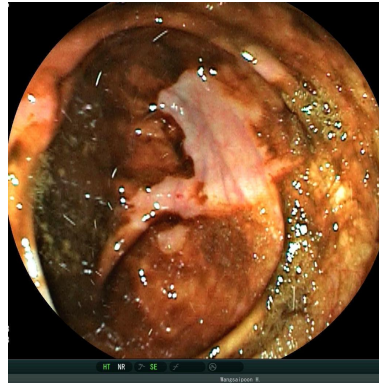

[1]Cecum



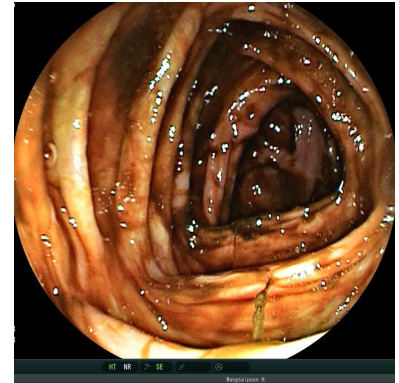

[2]Ascending Colon



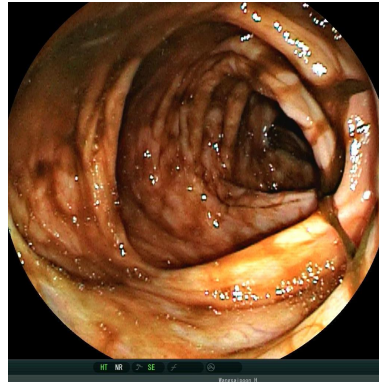

[3]Transverse Colon



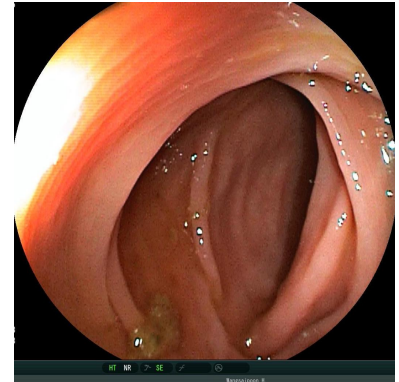

[4]Descending Colon



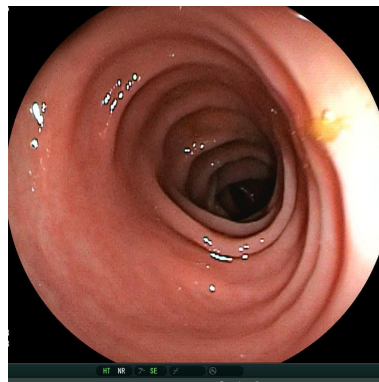

[5]Sigmoid Colon



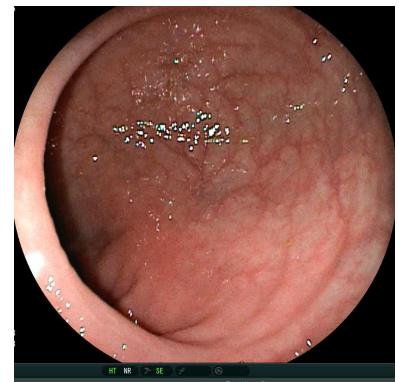

[6]Rectum



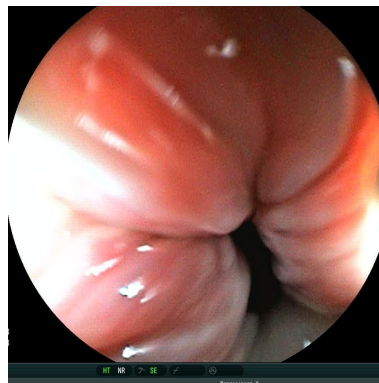

[7]Anal canal

Signature _____ นพ.ธิตินันท์ เพชรดี

Reported by EndoCAPTURE