



โรงพยาบาลวชิรสารี

HN : 0027169

AN :

1 หมู่ที่ 13 ตำบล บ้านนา อำเภอลำลูกกา จังหวัดปทุมธานี
พิจิตร 66140

Name : นายสมพงษ์ คงมัน
Age : 01-01-1959 (66 ปี)

Gender: Male
Location :

โครงการคัดกรองมะเร็งลำไส้
(Colonoscopy Screening)

Operation Date : 27-03-2568 11:38:56
Treatment Coverage :

Screening Report (Colonoscopy)

ENDOSCOPIST

นพ.ร.วิน ชาญมนต์

ASSISTANTS

N/A

ATTENDENT

PATIENT IN: 11:38:56

OPERATION TIME : 11:38:56 - 12:31:30 (52 Minutes)

WITHDRAWAL TIME : - 12:31:30 (751 Minutes)

INSERTION TIME : 11:38:56 - 00000000 (698 Minutes)

PLACE : Station 1

ENDOSCOPE USED : medica SN 00000 [medica]

BRIEF HISTORY : FIT test positive

INDICATION : CRC screening

ANESTHESIA : IV sedation

MEDICATION : Propofol 220 mg.
Dormicum 1.5 mg.
Fentanyl 25 mcg.

PRE-DIAGNOSTIC : FIT test positive

BOWEL PREPARATION : Fair

TECHNIQUE : None

FINDINGS:

Anal canal:

Normal

Rectum:

Normal

Sigmoid Colon:

Multiple pedunculated polyp upto 10 mm at 30 cm from AV --> cannot polypectomy due to no adequate exposure, biopsy x III was done
Multiple sessile polyp upto 3 mm at 20 cm from AV --> hot snare polypectomy was done

Descending Colon:

Normal

Splenic flexure:

Normal

Transverse Colon:

Normal

Hepatic flexure:

Normal

Ascending Colon:

Normal

Appendiceal Orifice:

Normal

Cecum:

Sessile polyp 7mm --> polypectomy with metallic clip was done

Terminal ileum:

Normal

POST-DIAGNOSTIC

K635 Colonic polyp

PROCEDURE

4523 Colonoscopy

4542 Polypectomy

Hemoclip 3 pcs. 4525 Biopsy

COMPLICATION : None Complication

ESTIMATED BLOOD LOSS : N/A

BLOOD TRANSFUSION : N/A

PLAN : recolonoscopy or subtotal colectomy



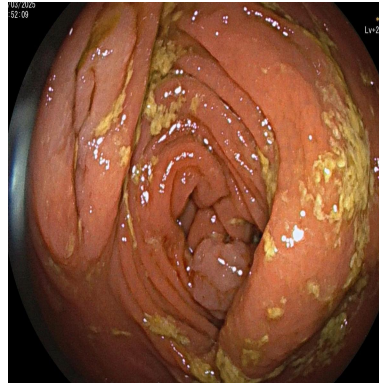

[1]Cecum



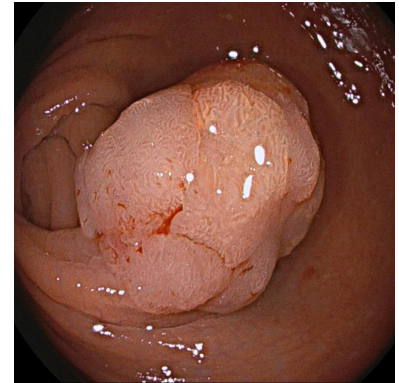

[2]Cecum



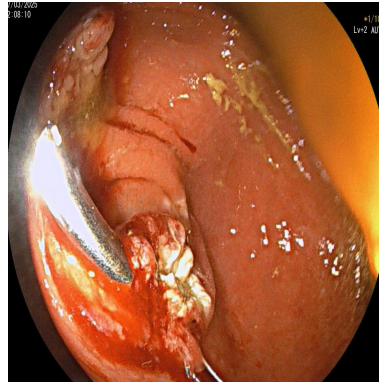

[3]Cecum



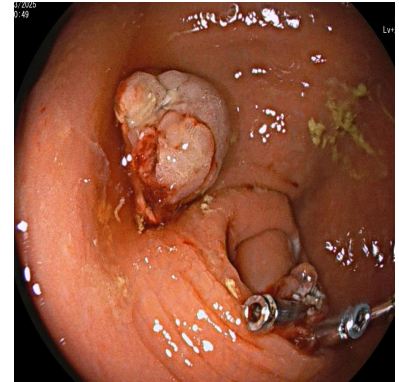

[4]Cecum



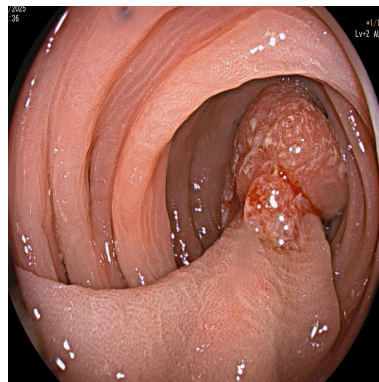

[5]Sigmoid Colon



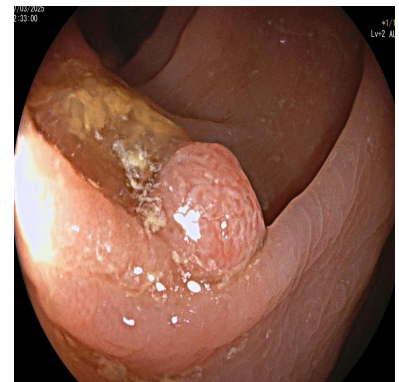

[6]Sigmoid Colon



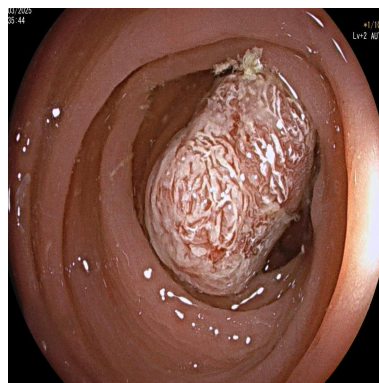

[7]Sigmoid Colon



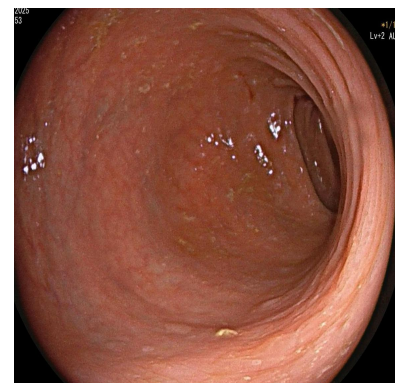

[8]Rectum

Signature

ร.วิน

นพ.ร.วิน ชาญมนต์

Reported by EndoCAPTURE