



โรงพยาบาลวชิรรมารมี

HN : 0030039

AN :

1 หมู่ที่ 13 ตำบล บ้านนา อำเภอลำลูกกา จังหวัดปทุมธานี
พ.ร.บ. 66140

Name : นายทอง กักดีโต
Age : 01-01-1964 (61 ปี)

Gender: Male
Location :

โครงการคัดกรองมะเร็งลำไส้
(Colonoscopy Screening)

Operation Date : 27-03-2568 12:50:15
Treatment Coverage :

Screening Report (Colonoscopy)

ENDOSCOPIST

นพ.ธิตวัฒน์ เพชรภักดิ์

ASSISTANTS

N/A

ATTENDENT

PATIENT IN: 12:50:15

OPERATION TIME : 12:50:15 - 13:20:17 (30 Minutes)

WITHDRAWAL TIME : - 13:20:17 (800 Minutes)

INSERTION TIME : 12:50:15 - 00000000 (770 Minutes)

PLACE : Station02

ENDOSCOPE USED : medica SN 00000 [medica]

BRIEF HISTORY :

INDICATION : CRC screening

ANESTHESIA : IV sedation

MEDICATION : Propofol 80 mg.
Dormicum 1.5 mg.
Fentanyl 25 mcg.

BOWEL PREPARATION : Good

TECHNIQUE : None

FINDINGS:

Anal canal: Normal
Rectum: sessile polyps 0.2-0.3 cm
(30 cm from AV) s/p
biopsy + polypectomy

Sigmoid Colon: Normal
Descending Colon: Normal
Splenic flexure: Normal
Transverse Colon: Normal
Hepatic flexure: Normal
Ascending Colon: Normal
Appendiceal Orifice: Normal
Cecum: Normal
Terminal ileum: Normal

POST-DIAGNOSTIC

K635 Colonic polyp

PROCEDURE

4523 Colonoscopy

4542 Polypectomy

4525 Biopsy

SPECIMEN : sigmoid colonic polyp 2 Bottle

COMPLICATION : None Complication

ESTIMATED BLOOD LOSS : N/A

BLOOD TRANSFUSION : N/A

PLAN : N/A



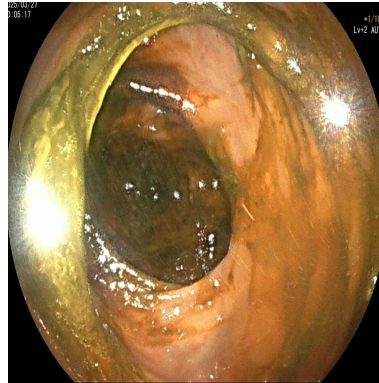

[1]Cecum



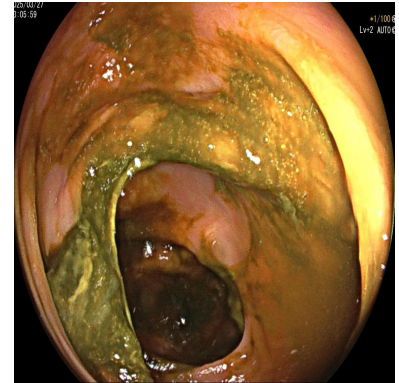

[2]Ascending Colon



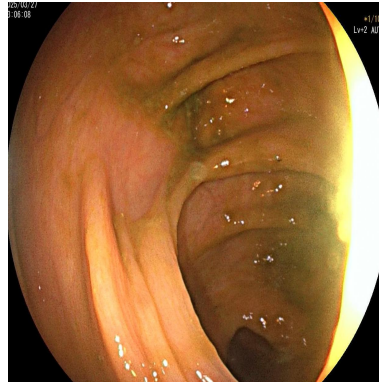

[3]Transverse Colon



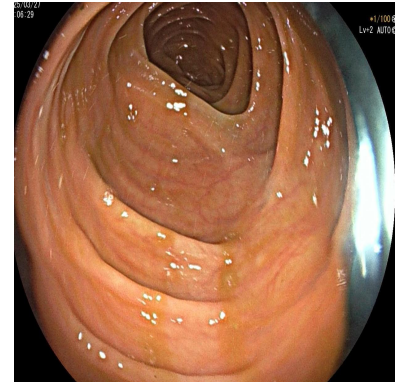

[4]Descending Colon



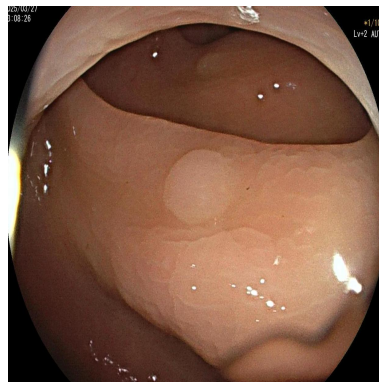

[5]Sigmoid Colon



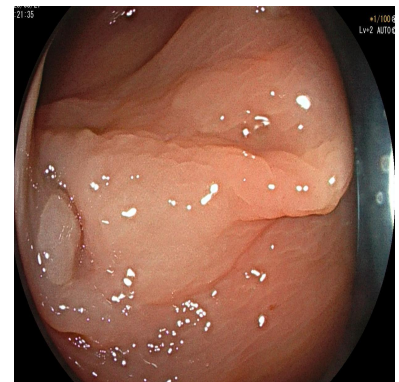

[6]Sigmoid Colon



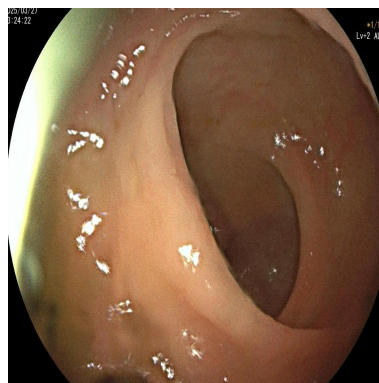

[7]Rectum



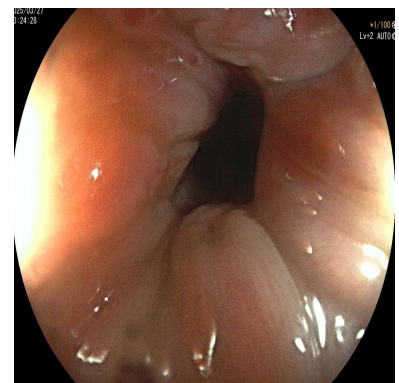

[8]Anal canal

Signature

นพ.ธิตวัฒน์ เพชรภักดิ์

นพ.ธิตวัฒน์ เพชรภักดิ์

Reported by EndoCAPTURE