



โรงพยาบาลวชิรสารมี

HN : 0030914

AN :

1 หมู่ที่ 13 ตำบล บ้านนา อำเภอลำลูกกา จังหวัดปทุมธานี  
พิกัด 66140

Name : นางสาวจรรยา นองบัว

Gender: Female

Age : 01-01-1959 ( 66 ปี )

Location :

โครงการคัดกรองมะเร็งลำไส้

Operation Date : 27-03-2568 11:13:44

(Colonoscopy Screening)

Treatment Coverage :

Screening Report (Colonoscopy)

#### ENDOSCOPIST

นพ.ปวีร์ ทองธารณ์

#### ASSISTANTS

N/A

#### ATTENDENT

PATIENT IN: 11:13:44

OPERATION TIME : 11:13:44 - 11:20:42 ( 6 Minutes )

WITHDRAWAL TIME : - 11:20:42 (680 Minutes)

INSERTION TIME : 11:13:44 - 00000000 ( 673 Minutes )

PLACE : Station 1

ENDOSCOPE USED : medica SN 00000 [medica]

BRIEF HISTORY : Fit Positive

INDICATION : Fit Positive

ANESTHESIA : IV sedation

MEDICATION : Propofol 90 mg.

Dormicum 1.5 mg.

Fentanyl 45 mcg.

PRE-DIAGNOSTIC : Fit Positive

BOWEL PREPARATION : Excellent

TECHNIQUE : None

#### FINDINGS:

|                      |        |
|----------------------|--------|
| Anal canal:          | Normal |
| Rectum:              | Normal |
| Sigmoid Colon:       | Normal |
| Descending Colon:    | Normal |
| Splenic flexure:     | Normal |
| Transverse Colon:    | Normal |
| Hepatic flexure:     | Normal |
| Ascending Colon:     | Normal |
| Appendiceal Orifice: | Normal |
| Cecum:               | Normal |
| Terminal ileum:      | Normal |

#### POST-DIAGNOSTIC

Normal Colonoscopy

#### PROCEDURE

4523 Colonoscopy

COMPLICATION : No Immediate Complication

ESTIMATED BLOOD LOSS : N/A

BLOOD TRANSFUSION : N/A

PLAN : N/A



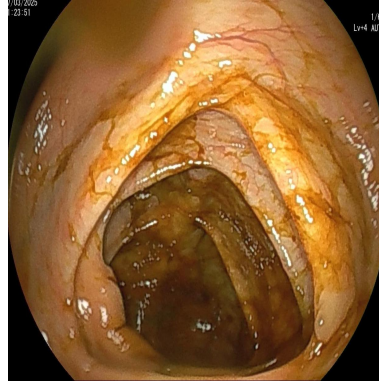

[1]



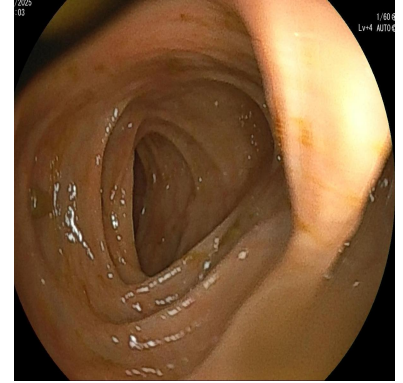

[2]



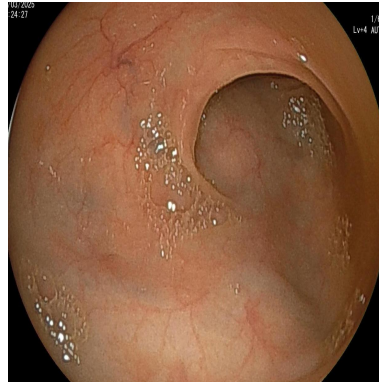

[3]



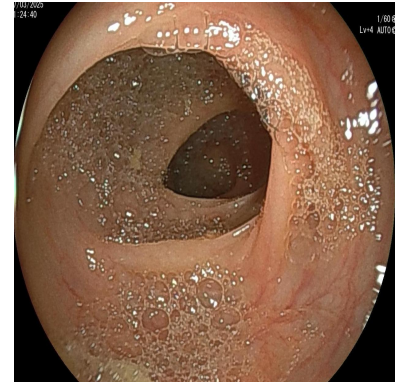

[4]



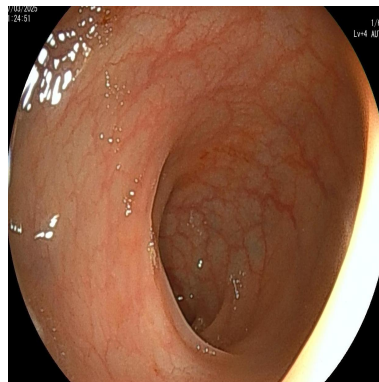

[5]



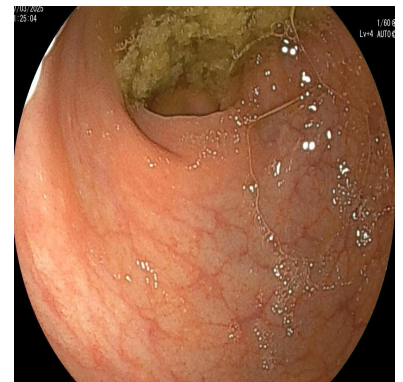

[6]



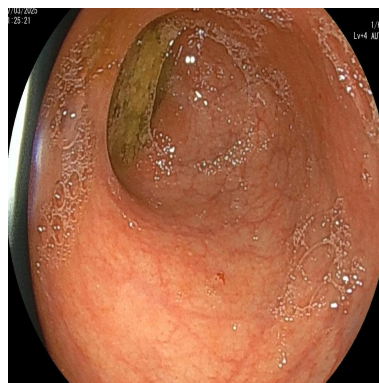

[7]

Signature

✓

นพ.ปวีร์ ทองธารณ์

Reported by EndoCAPTURE