



โรงพยาบาลวชิรสารมี

HN : 0031612

AN :

1 หมู่ที่ 13 ตำบล บ้านนา อำเภอลำลูกกา จังหวัดปทุมธานี  
พิกัด 66140

Name : นางสำรอง บุญมา  
Age : 01-01-1959 ( 66 ปี )

Gender: Female  
Location :

โครงการคัดกรองมะเร็งลำไส้  
(Colonoscopy Screening)

Operation Date : 27-03-2568 10:19:25  
Treatment Coverage :

Screening Report (Colonoscopy)

ENDOSCOPIST

นพ.ปวีร์ ทองอาจรณ์

ASSISTANTS

N/A

ATTENDENT

PATIENT IN: 10:19:25

OPERATION TIME : 10:19:25 - 10:36:23 ( 16 Minutes )

WITHDRAWAL TIME : - 10:36:23 (636 Minutes)

INSERTION TIME : 10:19:25 - 00000000 ( 619 Minutes )

PLACE : Station02

ENDOSCOPE USED : medica SN 00000 [medica]

BRIEF HISTORY : Fit Positive

INDICATION : Fit Positive

ANESTHESIA : N/A

MEDICATION : Propofol 60 mg.  
Dormicum 1 mg.  
Fentanyl 50 mcg.

PRE-DIAGNOSTIC : Fit Positive

BOWEL PREPARATION : Excellent

TECHNIQUE : None

FINDINGS:

Anal canal: Normal  
Rectum: Normal  
Sigmoid Colon: Normal  
Descending Colon: pedunculated NICE II size  
1 cm at 120 cm from AV --  
> hot snair polypectomy  
was done

Splenic flexure: Normal  
Transverse Colon: Normal  
Hepatic flexure: Normal  
Ascending Colon: Normal  
Appendiceal Orifice: Normal  
Cecum: Normal  
Terminal ileum: Normal

POST-DIAGNOSTIC

K635 Colonic polyp

PROCEDURE

4523 Colonoscopy

4542 Polypectomy

COMPLICATION : None Complication

ESTIMATED BLOOD LOSS : N/A

BLOOD TRANSFUSION : N/A

PLAN : N/A



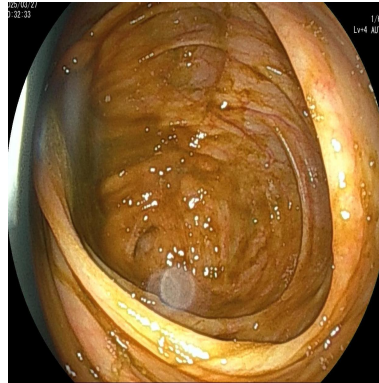

[1]



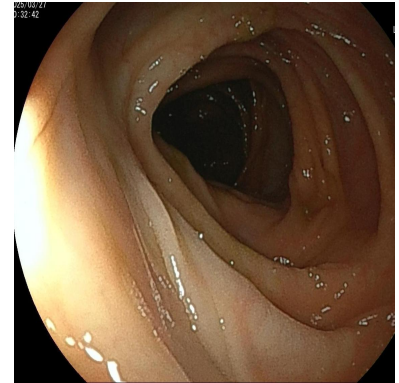

[2]



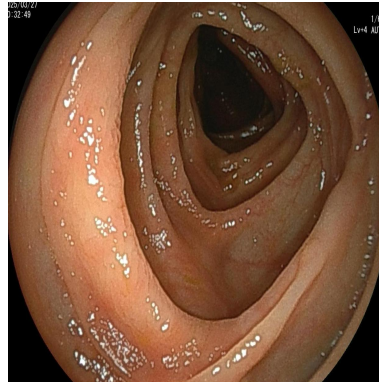

[3]



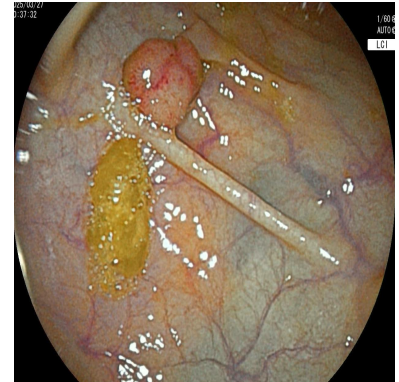

[4]



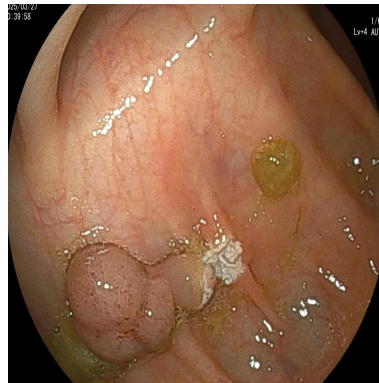

[5]



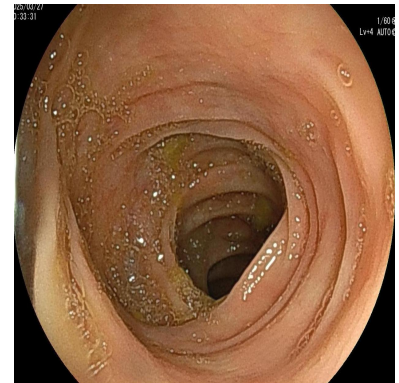

[6]



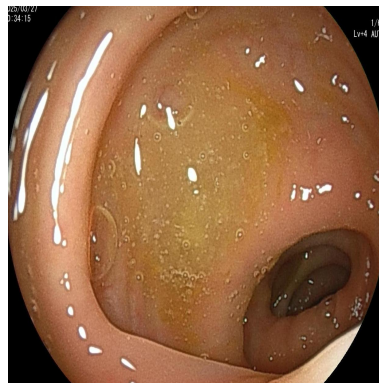

[7]



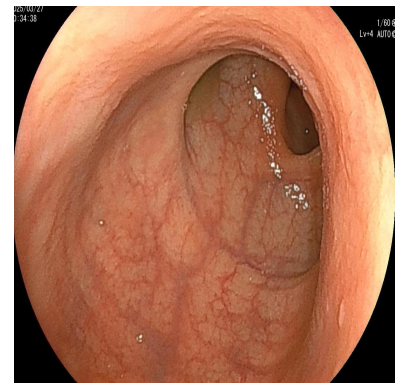

[8]

Signature

✓

นพ.ปวีร์ ทองอาจรณ์

Reported by EndoCAPTURE