



โรงพยาบาลวชิรสารมี

HN : 0031612

AN :

1 หมู่ที่ 13 ตำบล บ้านนา อำเภอลำลูกกา จังหวัดปทุมธานี
พิกัด 66140

Name : นางสำรอง บุญมา
Age : 01-01-1959 (66 ปี)

Gender: Female
Location :

โครงการคัดกรองมะเร็งลำไส้
(Colonoscopy Screening)

Operation Date : 27-03-2568 10:19:25
Treatment Coverage :

Screening Report (Colonoscopy)

ENDOSCOPIST

พว.ปวีร ทองอาจรณ์

ASSISTANTS

N/A

ATTENDENT

PATIENT IN: 10:19:25

OPERATION TIME : 10:19:25 - 10:36:23 (16 Minutes)

WITHDRAWAL TIME : - 10:36:23 (636 Minutes)

INSERTION TIME : 10:19:25 - 00000000 (619 Minutes)

PLACE : Station02

ENDOSCOPE USED : medica SN 00000 [medica]

BRIEF HISTORY : Fit Positive

INDICATION : Fit Positive

ANESTHESIA : N/A

MEDICATION : Propofol 60 mg.
Dormicum 1 mg.
Fentanyl 50 mcg.

PRE-DIAGNOSTIC : Fit Positive

BOWEL PREPARATION : Excellent

TECHNIQUE : None

FINDINGS:

Anal canal: Normal
Rectum: Normal
Sigmoid Colon: Normal
Descending Colon: pedunculated NICE II size
1 cm at 120 cm from AV --
> hot snair polypectomy
was done

Splenic flexure: Normal
Transverse Colon: Normal
Hepatic flexure: Normal
Ascending Colon: Normal
Appendiceal Orifice: Normal
Cecum: Normal
Terminal ileum: Normal

POST-DIAGNOSTIC

K635 Colonic polyp

PROCEDURE

4523 Colonoscopy

4542 Polypectomy

COMPLICATION : None Complication

ESTIMATED BLOOD LOSS : N/A

BLOOD TRANSFUSION : N/A

PLAN : N/A



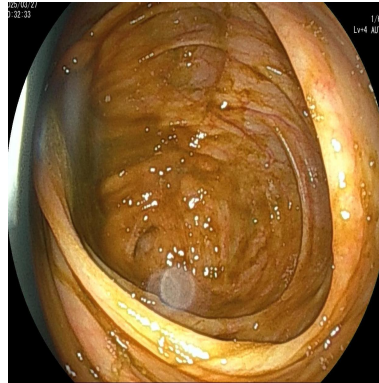

[1]



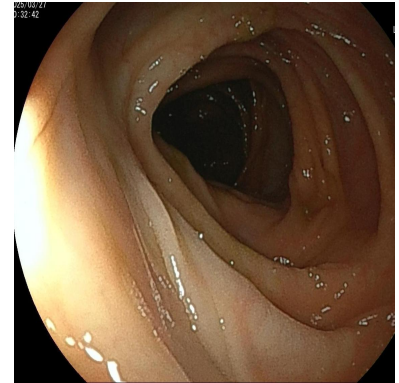

[2]



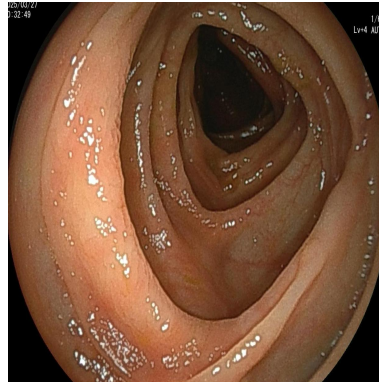

[3]



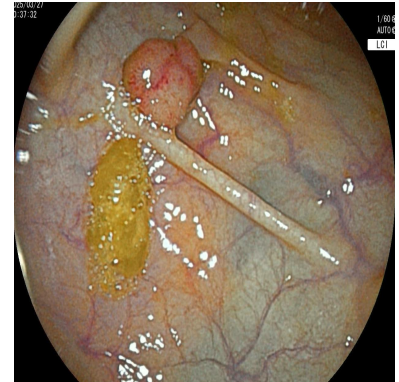

[4]



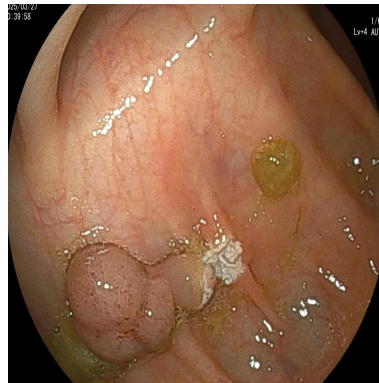

[5]



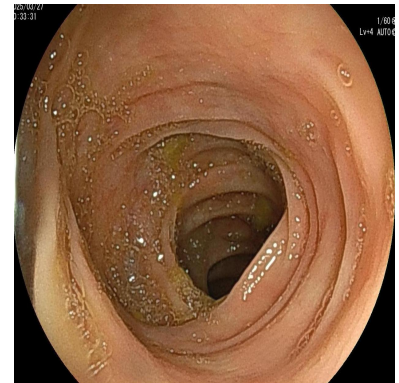

[6]



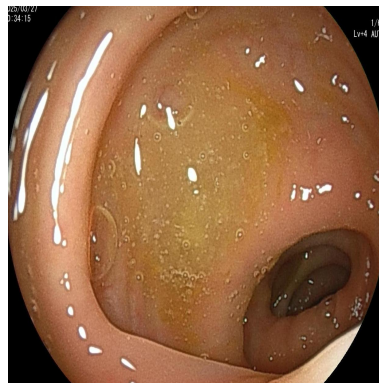

[7]



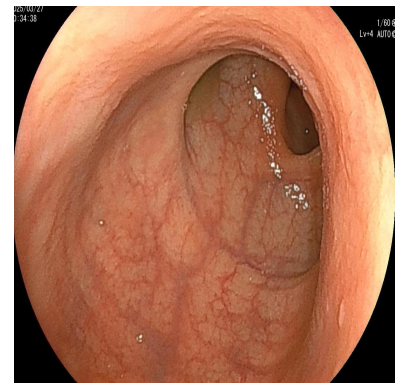

[8]

Signature

✓

พว.ปวีร ทองอาจรณ์

Reported by EndoCAPTURE