



โรงพยาบาลวชิรรมารมี

HN : 0033188

AN :

1 หมู่ที่ 13 ตำบล บ้านนา อำเภอสว่างวีรกรรม
พัชร 66140

Name : นายปรีดา รอดกล่อม

Gender: Male

Age : 01-01-1966 (59 ปี)

Location :

โครงการคัดกรองมะเร็งลำไส้

Operation Date : 27-03-2568 12:52:56

(Colonoscopy Screening)

Treatment Coverage :

Screening Report (Colonoscopy)

ENDOSCOPIST

นพ.ร.วิน ชาญมนตรี

ASSISTANTS

N/A

ATTENDENT

PATIENT IN: 12:52:56

OPERATION TIME : 12:52:56 - 13:16:12 (23 Minutes)

WITHDRAWAL TIME : - 13:16:12 (796 Minutes)

INSERTION TIME : 12:52:56 - 00000000 (772 Minutes)

PLACE : Station 1

ENDOSCOPE USED : medica SN 00000 [medica]

BRIEF HISTORY : FIT test positive

INDICATION : CRC screening

ANESTHESIA : IV sedation

MEDICATION : Propofol 40 mg.

Diazepam 1.5 mg.

Fentanyl 25 mcg.

PRE-DIAGNOSTIC : FIT test positive

BOWEL PREPARATION : Fair

TECHNIQUE : None

FINDINGS:

Anal canal:	Normal
Rectum:	Normal
Sigmoid Colon:	Normal
Descending Colon:	Normal
Splenic flexure:	Normal
Transverse Colon:	Normal
Hepatic flexure:	Normal
Ascending Colon:	Normal
Appendiceal Orifice:	Normal
Cecum:	Normal
Terminal ileum:	Normal

POST-DIAGNOSTIC

Normal Colonoscopy

PROCEDURE

4523 Colonoscopy

COMPLICATION : None Complication

ESTIMATED BLOOD LOSS : N/A

BLOOD TRANSFUSION : N/A

PLAN : N/A



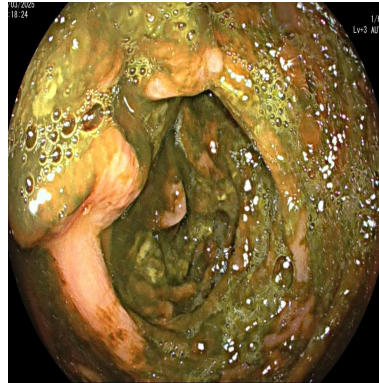

[1]Cecum



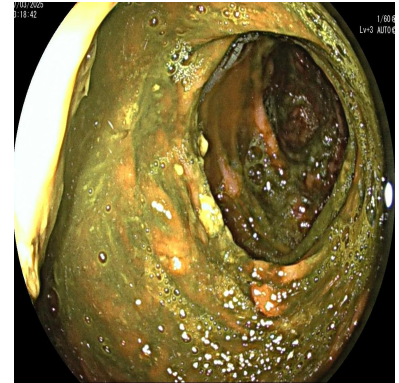

[2]Cecum



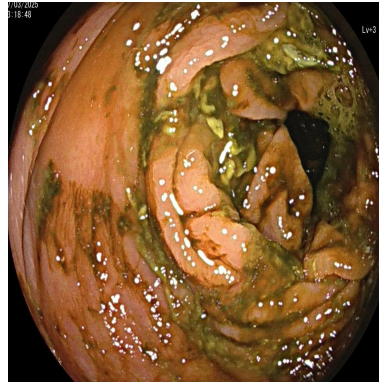

[3]Ascending Colon



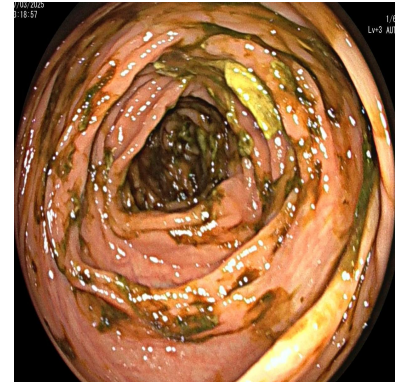

[4]Transverse Colon



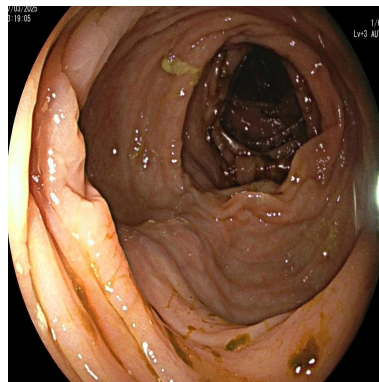

[5]Descending Colon



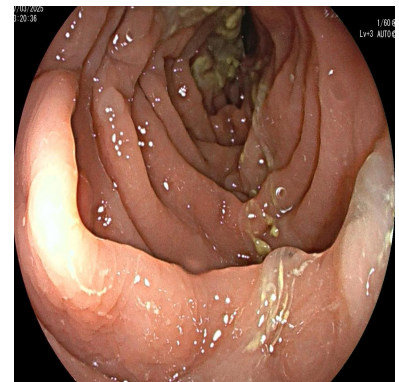

[6]Descending Colon



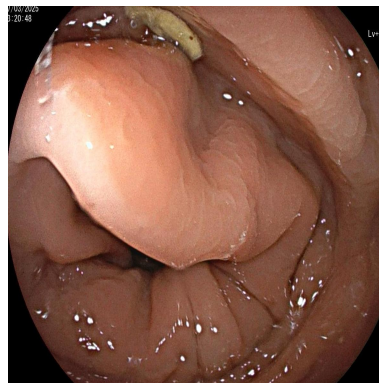

[7]Rectum



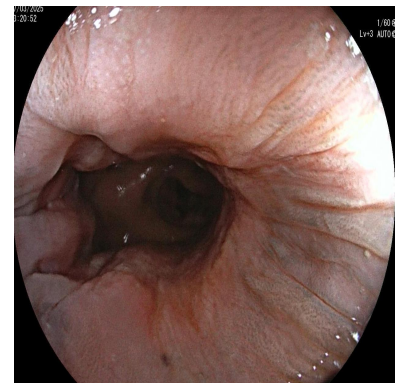

[8]Anal canal

Signature

ร.วิน

นพ.ร.วิน ชาญมนตรี

Reported by EndoCAPTURE