



โรงพยาบาลวชิรารมี

1 หมู่ที่ 13 ตำบล บ้านนา อำเภอลำลูกกา จังหวัดปทุมธานี 11140

HN : 0037945

Name : นางสมพร นวลแดง

Age : 01-01-1958 (67 ปี)

AN :

Gender: Female

Location :

โครงการคัดกรองมะเร็งลำไส้

(Colonoscopy Screening)

Operation Date : 27-03-2568 09:44:18

Treatment Coverage :

Screening Report (Colonoscopy)

ENDOSCOPIST

นพ.ปวีร์ ทองธารณ์

ASSISTANTS

N/A

ATTENDENT

PATIENT IN: 09:44:18

OPERATION TIME : 09:44:18 - 09:54:47 (10 Minutes)

WITHDRAWAL TIME : - 09:54:47 (594 Minutes)

INSERTION TIME : 09:44:18 - 00000000 (584 Minutes)

PLACE :

ENDOSCOPE USED : medica SN 00000 [medica]

BRIEF HISTORY : Fit Positive

INDICATION : Fit Positive

ANESTHESIA : IV sedation

MEDICATION : Propofol 60 mg.
Dormicum 1 mg.
Fentanyl 50 mcg.

PRE-DIAGNOSTIC : Fit Positive

BOWEL PREPARATION : Fair

TECHNIQUE : None

FINDINGS:

Anal canal:	Normal
Rectum:	Normal
Sigmoid Colon:	Normal
Descending Colon:	Normal
Splenic flexure:	Normal
Transverse Colon:	Normal
Hepatic flexure:	Normal
Ascending Colon:	Normal
Appendiceal Orifice:	Normal
Cecum:	Normal
Terminal ileum:	Normal

POST-DIAGNOSTIC

Normal Colonoscopy

PROCEDURE

4523 Colonoscopy

COMPLICATION : No Immediate Complication

ESTIMATED BLOOD LOSS : N/A

BLOOD TRANSFUSION : N/A

PLAN : N/A



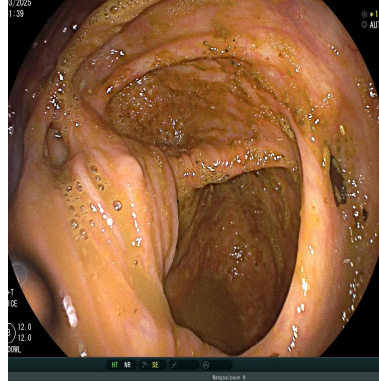

[1]



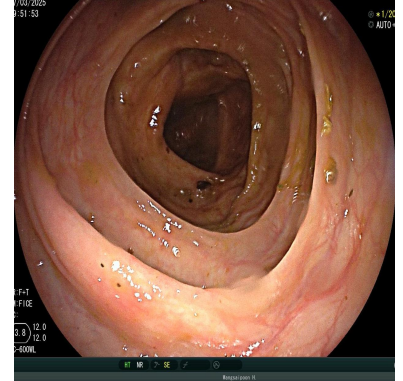

[2]



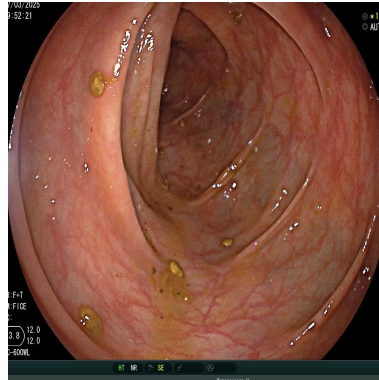

[3]



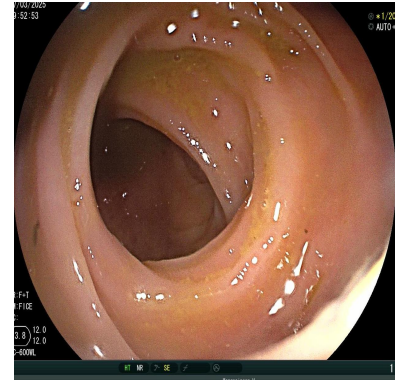

[4]



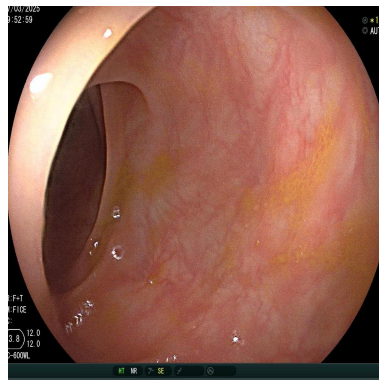

[5]



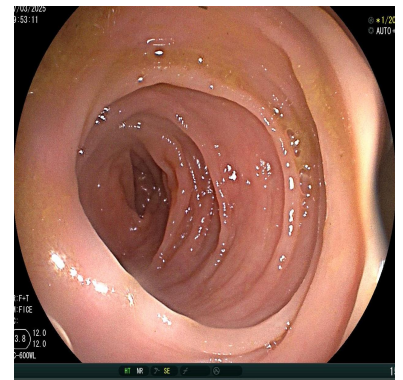

[6]



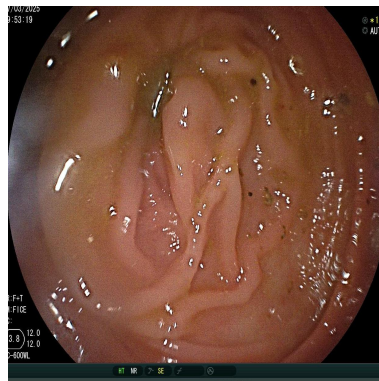

[7]



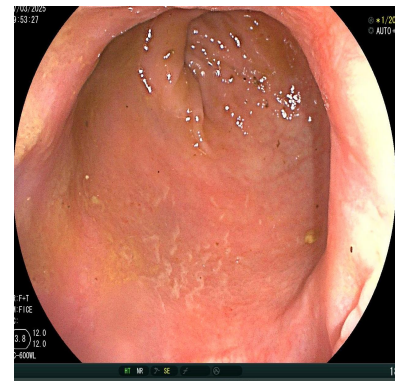

[8]

Signature _____ นพ.ปวีร์ ทองธารณ์

Reported by EndoCAPTURE