



โรงพยาบาลวชิรรมณี

HN : 0040294

AN :

1 หมู่ที่ 13 ตำบล บ้านนา อำเภอลำลูกเกด จังหวัด เชียงใหม่
พ.จ.ร. 66140

Name : นายประภาส แจ่มศิริ

Gender: Male

Age : 01-01-1962 (63 ปี)

Location :

โครงการคัดกรองมะเร็งลำไส้
(Colonoscopy Screening)

Operation Date : 27-03-2568

Treatment Coverage :

Screening Report (Colonoscopy)

ENDOSCOPIST

พญ.อชิฎาพร พานเทียน

ASSISTANTS

N/A

ATTENDENT

PATIENT IN: -

OPERATION TIME : -

WITHDRAWAL TIME : -

INSERTION TIME : -

PLACE :

ENDOSCOPE USED :

BRIEF HISTORY :

INDICATION : CRC screening

ANESTHESIA : IV sedation

MEDICATION : Propofol 70 mg.

Dormicum 1.5 mg.

Fentanyl 25 mcg.

BOWEL PREPARATION : Good

TECHNIQUE : None

FINDINGS:

Anal canal:

Normal

Rectum:

Normal

Sigmoid Colon:

Normal

Descending Colon:

Normal

Splenic flexure:

Normal

Transverse Colon:

few diverticulosis

Hepatic flexure:

Normal

Ascending Colon:

few diverticulosis

Appendiceal Orifice:

Normal

Cecum:

Normal

Terminal ileum:

Normal

POST-DIAGNOSTIC

K573 Diverticulitis/Diverticulosis/Diverticulum

PROCEDURE

4523 Colonoscopy

COMPLICATION : None Complication

ESTIMATED BLOOD LOSS : N/A

BLOOD TRANSFUSION : N/A

PLAN : N/A



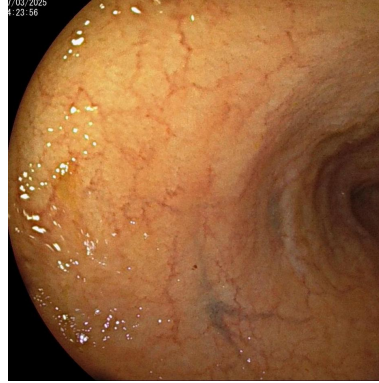

[1]



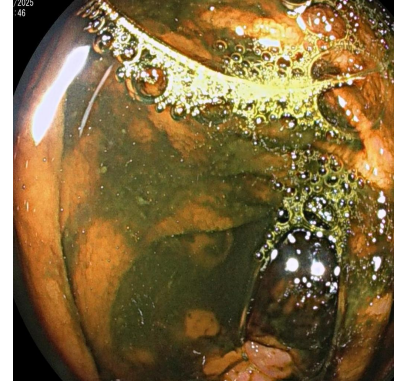

[2]



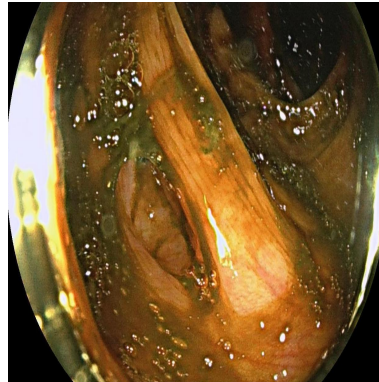

[3]



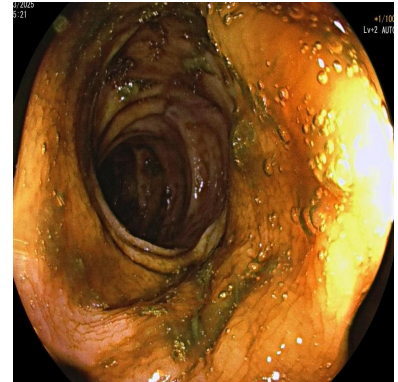

[4]



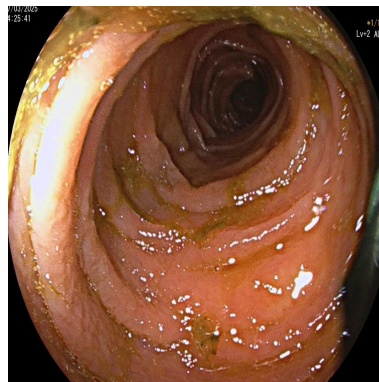

[5]



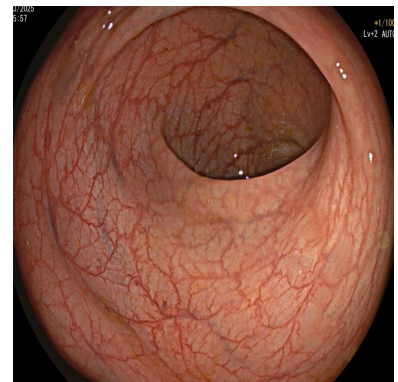

[6]



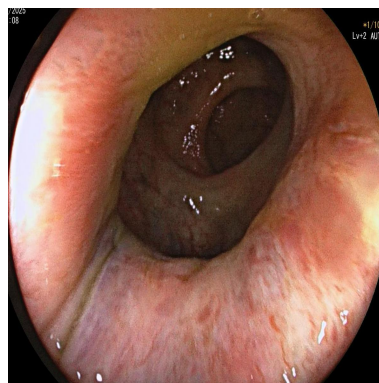

[7]

Signature

พญ.อชิฎาพร พานเทียน

Reported by EndoCAPTURE