



โรงพยาบาลวชิรสารมี

HN : 0040306

AN :

1 หมู่ที่ 13 ตำบล บ้านนา อำเภอลำลูกเกด จังหวัด เชียงใหม่  
พ.ศ. 66140

Name : นางสาวคำแพง มั่นใจ

Gender: Female

Age : 01-01-1969 ( 56 ปี )

Location :

โครงการคัดกรองมะเร็งลำไส้

Operation Date : 27-03-2568 15:13:20

(Colonoscopy Screening)

Treatment Coverage :

Screening Report (Colonoscopy)

#### ENDOSCOPIST

นพ.ประทีป จันทรสิงห์

#### ASSISTANTS

N/A

#### ATTENDENT

PATIENT IN: 15:13:20

OPERATION TIME : 15:13:20 - 15:23:02 ( 9 Minutes )

WITHDRAWAL TIME : - 15:23:02 (923 Minutes)

INSERTION TIME : 15:13:20 - 00000000 ( 913 Minutes )

PLACE : Station02

ENDOSCOPE USED : medica SN 00000 [medica]

#### BRIEF HISTORY :

INDICATION : Constipation

Fit Positive

ANESTHESIA : IV sedation

MEDICATION : Propofol 50 mg.

Dormicum 1 mg.

Fentanyl 50 mcg.

BOWEL PREPARATION : None

TECHNIQUE : None

#### FINDINGS:

|                      |              |
|----------------------|--------------|
| Anal canal:          | Unremarkable |
| Rectum:              | Unremarkable |
| Sigmoid Colon:       | Unremarkable |
| Descending Colon:    | Unremarkable |
| Splenic flexure:     | Unremarkable |
| Transverse Colon:    | Unremarkable |
| Hepatic flexure:     | Unremarkable |
| Ascending Colon:     | Unremarkable |
| Appendiceal Orifice: | Unremarkable |
| Cecum:               | Unremarkable |
| Terminal ileum:      | Unremarkable |

#### POST-DIAGNOSTIC

Normal Colonoscopy

#### PROCEDURE

4523 Colonoscopy

COMPLICATION : No Immediate Complication

ESTIMATED BLOOD LOSS : N/A

BLOOD TRANSFUSION : N/A

PLAN : N/A



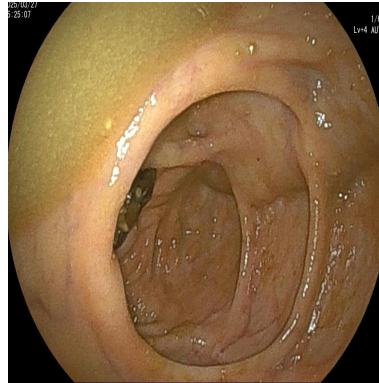

[1]



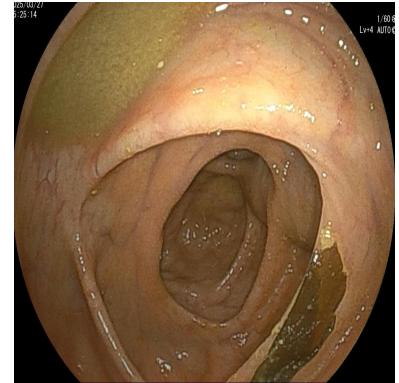

[2]



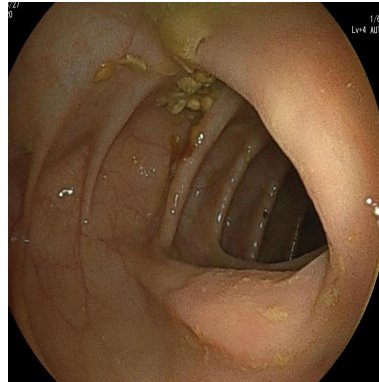

[3]



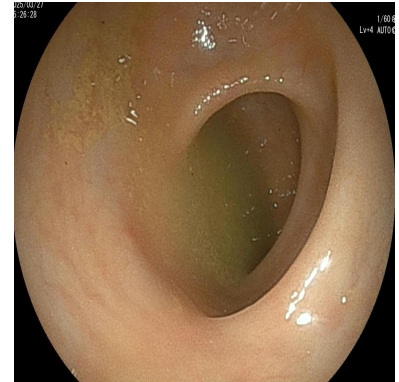

[4]



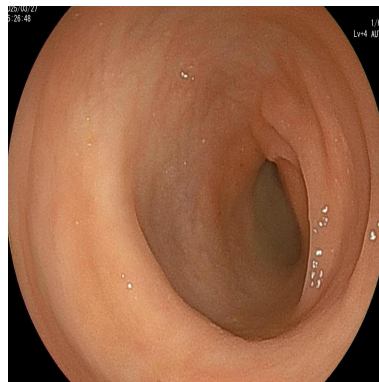

[5]



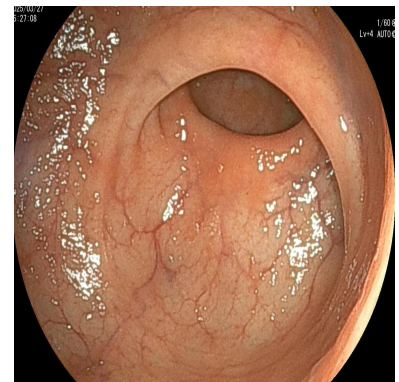

[6]

Signature \_\_\_\_\_ นพ.ประทีป จันทรสิงห์

Reported by EndoCAPTURE