



โรงพยาบาลวชิรรมารมี

HN : 0055670

AN :

1 หมู่ที่ 13 ตำบล บ้านนา อำเภอลำลูกกา จังหวัดปทุมธานี
พ.ร.บ. 66140

Name : นายสุเทพ คงมี
Age : 01-01-1960 (65 ปี)

Gender: Male
Location :

โครงการคัดกรองมะเร็งลำไส้
(Colonoscopy Screening)

Operation Date : 27-03-2568 10:41:46
Treatment Coverage :

Screening Report (Colonoscopy)

ENDOSCOPIST

นพ.ธิตินันท์ เพชรภักดิ์

ASSISTANTS

N/A

ATTENDENT

PATIENT IN: 10:41:46

OPERATION TIME : 10:41:46 - 10:57:47 (16 Minutes)

WITHDRAWAL TIME : - 10:57:47 (657 Minutes)

INSERTION TIME : 10:41:46 - 00000000 (641 Minutes)

PLACE : Station 1

ENDOSCOPE USED : medica SN 00000 [medica]

BRIEF HISTORY :

INDICATION : CRC screening

ANESTHESIA : N/A

MEDICATION : Propofol 60 mg.
Dormicum 1.5 mg.
Fentanyl 25 mcg.
Diazepam

BOWEL PREPARATION : Good

TECHNIQUE : None

FINDINGS:

Anal canal: Normal

Rectum: Normal

Sigmoid Colon: Normal

Descending Colon: Normal

Splenic flexure: Normal

Transverse Colon: sessile polyp 0.3 cm (70 cm from AV) s/p EMR + polypectomy x 1

Hepatic flexure: Normal

Ascending Colon: Normal

Appendiceal Orifice: Normal

Cecum: Normal

Terminal ileum: Normal

POST-DIAGNOSTIC

K635 Colonic polyp

PROCEDURE

4523 Colonoscopy

4542 Polypectomy

4836 EMR

SPECIMEN : transverse colonic polyp Bottle

COMPLICATION : None Complication

ESTIMATED BLOOD LOSS : N/A

BLOOD TRANSFUSION : N/A

PLAN : N/A



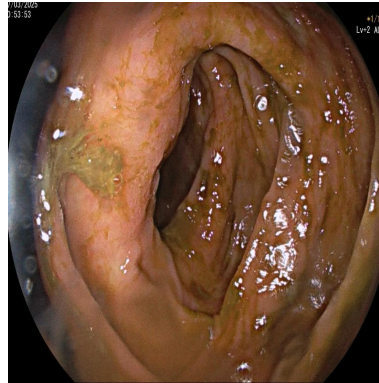

[1]Cecum



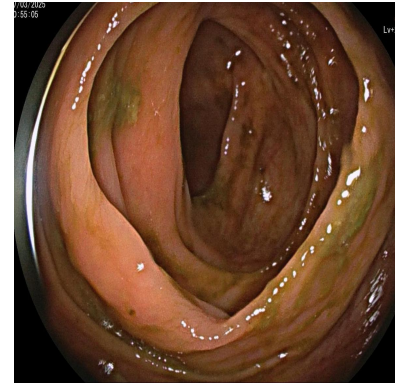

[2]Ascending Colon



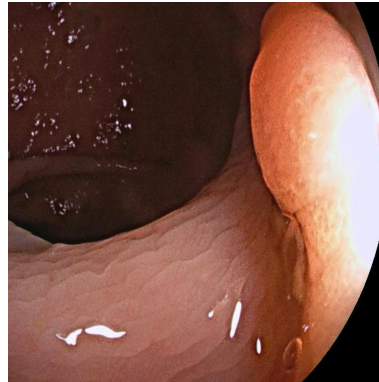

[3]Transverse Colon



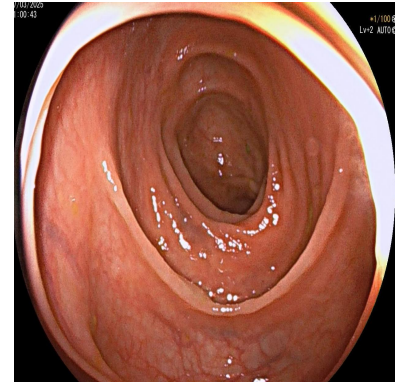

[4]Descending Colon



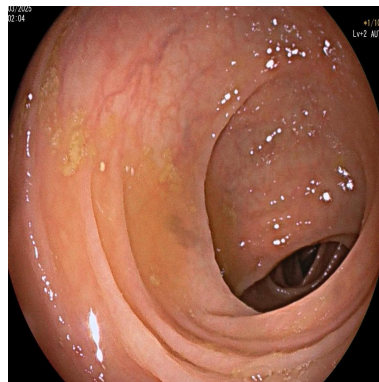

[5]Sigmoid Colon



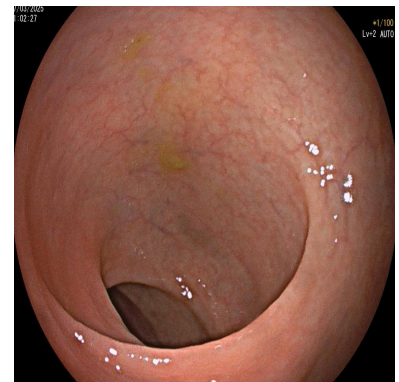

[6]Rectum



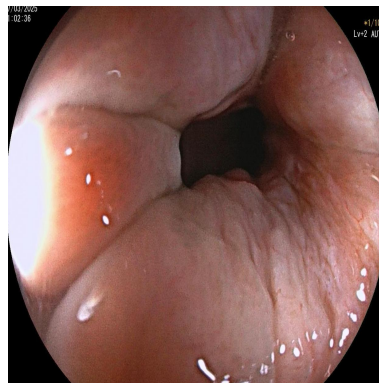

[7]Anal canal

Signature

นพ.ธิตินันท์ เพชรภักดิ์

นพ.ธิตินันท์ เพชรภักดิ์

Reported by EndoCAPTURE