โรงพยาบาลวชิรบารมี

1 หมู่ที 13 ตำบล บ้านนา อำเภอวชิรบารมี พิจิตร 66140

โครงการคัดกรองมะเร็งลำไส้ (Colonoscopy Screening)

Screening Report (Colonoscopy)

HN : 0055785

Name : นายเชิด มูลทองคำ

Age : 01-01-1966 (59 ปี)

Operation Date : 27-03-2568 09:31:01

Treatment Coverage :

AN :

Gender: Male

Location :

ENDOSCOPIST
นพ.ประทีป จันทร์สิงห์

ASSISTANTS
N/A

ATTENDENT

PATIENT IN: 09:31:01
OPERATION TIME : 09:31:01 - 09:44:14 (13 Minutes)
WITHDRAWAL TIME : - 09:44:14 (584 Minutes)
INSERTION TIME : 09:31:01 - 00000000 (571 Minutes)
PLACE : Station 1
ENDOSCOPE USED : medica SN 00000 [medica]
BRIEF HISTORY :
INDICATION :
ANESTHESIA : IV sedation
MEDICATION : Propofol 50 mg.
Dormicum 1 mg.
Fentanyl 25 mcg.
BOWEL PREPARATION : Good picopep
TECHNIQUE : None
FINDINGS:

Anal canal:	Normal
Rectum:	Normal
Sigmoid Colon:	Normal
Descending Colon:	small polyp 1 cm
Splenic flexure:	Normal
Transverse Colon:	Normal
Hepatic flexure:	Normal
Ascending Colon:	Normal
Appendiceal Orifice:	Normal
Cecum:	Normal
Terminal ileum:	Normal

POST-DIAGNOSTIC
K635 Colonic polyp
PROCEDURE
4523 Colonoscopy
4542 Polypectomy
SPECIMEN : polyp 1 Bottle
COMPLICATION : No Immediate Complication
ESTIMATED BLOOD LOSS : N/A
BLOOD TRANSFUSION : N/A
PLAN : N/A

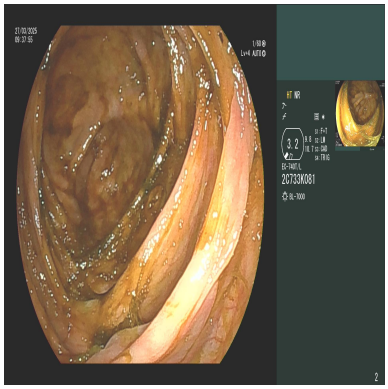
[1]

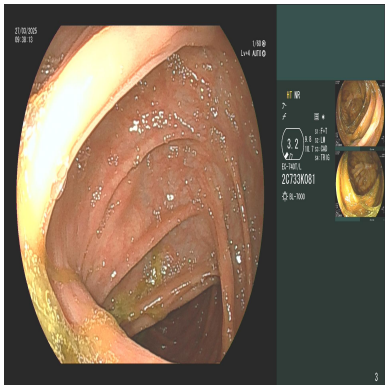
[2]

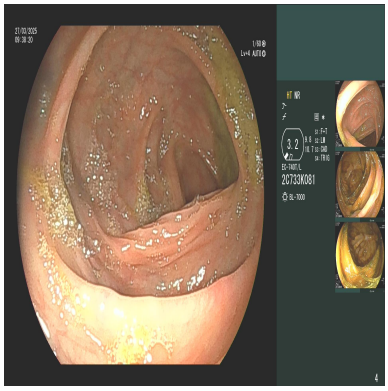
[3]

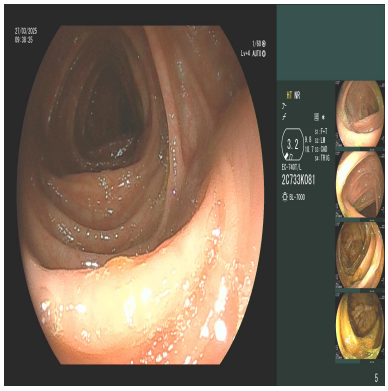
[4]

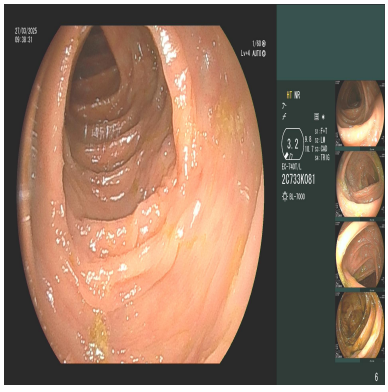
[5]

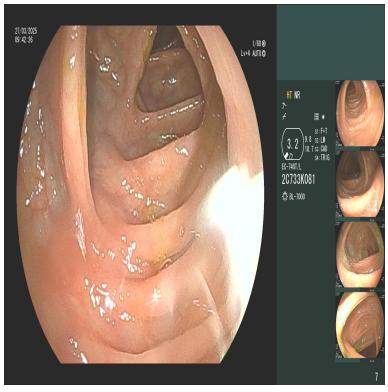
[6]

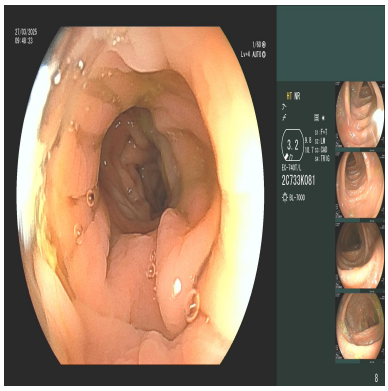
[7]

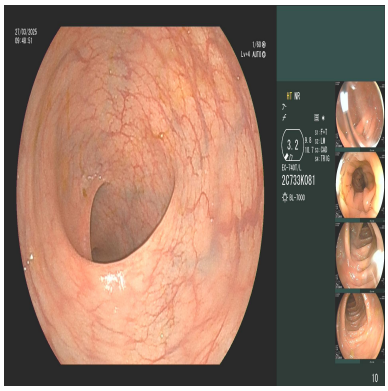
[8]

Signature นพ.ประทีป จันทร์สิงห์ **Reported by EndoCAPTURE**