



โรงพยาบาลวชิรสารมี

HN : 0055785

AN :

1 หมู่ที่ 13 ตำบล บ้านนา อำเภอลำลูกกา จังหวัดปทุมธานี  
พิจิตร 66140

Name : นายเชิด มูลทองคำ

Age : 01-01-1966 ( 59 ปี )

Gender: Male

Location :

โครงการคัดกรองมะเร็งลำไส้

(Colonoscopy Screening)

Operation Date : 27-03-2568 09:31:01

Treatment Coverage :

Screening Report (Colonoscopy)

#### ENDOSCOPIST

นพ.ประทีป จันทรสิงห์

#### ASSISTANTS

N/A

#### ATTENDENT

PATIENT IN: 09:31:01

OPERATION TIME : 09:31:01 - 09:44:14 ( 13 Minutes )

WITHDRAWAL TIME : - 09:44:14 (584 Minutes)

INSERTION TIME : 09:31:01 - 00000000 ( 571 Minutes )

PLACE : Station 1

ENDOSCOPE USED : medica SN 00000 [medica]

BRIEF HISTORY :

INDICATION :

ANESTHESIA : IV sedation

MEDICATION : Propofol 50 mg.

Dormicum 1 mg.

Fentanyl 25 mcg.

BOWEL PREPARATION : Good picopep

TECHNIQUE : None

FINDINGS:

Anal canal:

Normal

Rectum:

Normal

Sigmoid Colon:

Normal

Descending Colon:

small polyp 1 cm

Splenic flexure:

Normal

Transverse Colon:

Normal

Hepatic flexure:

Normal

Ascending Colon:

Normal

Appendiceal Orifice:

Normal

Cecum:

Normal

Terminal ileum:

Normal

POST-DIAGNOSTIC

K635 Colonic polyp

PROCEDURE

4523 Colonoscopy

4542 Polypectomy

SPECIMEN : polyp 1 Bottle

COMPLICATION : No Immediate Complication

ESTIMATED BLOOD LOSS : N/A

BLOOD TRANSFUSION : N/A

PLAN : N/A



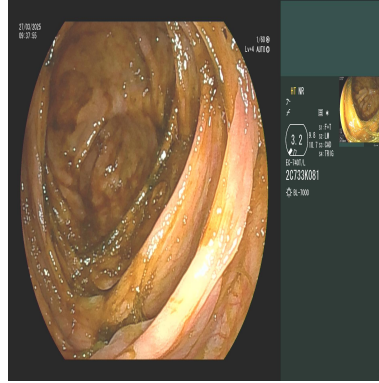

[1]



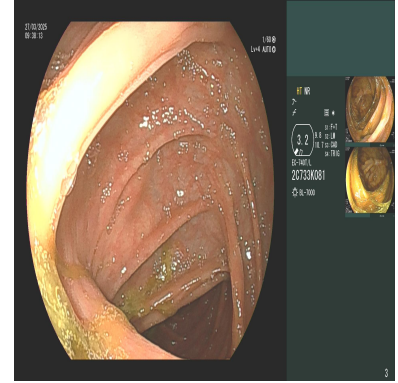

[2]



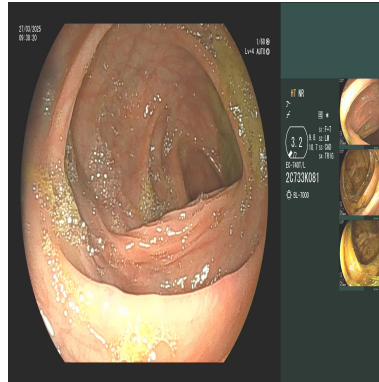

[3]



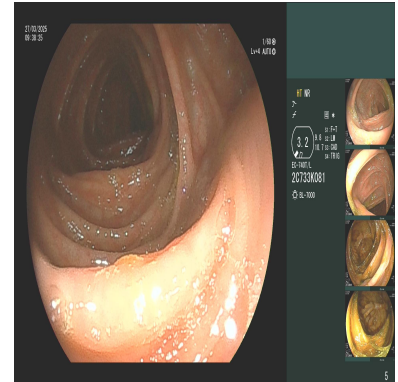

[4]



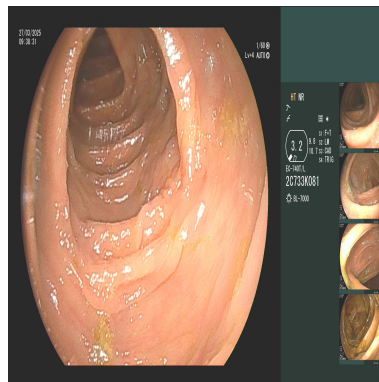

[5]



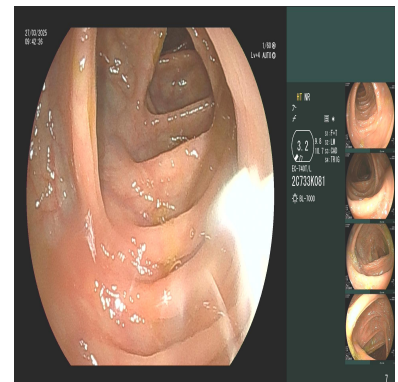

[6]



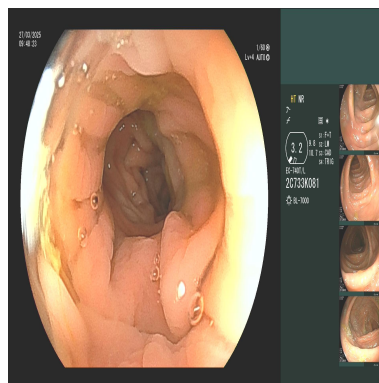

[7]



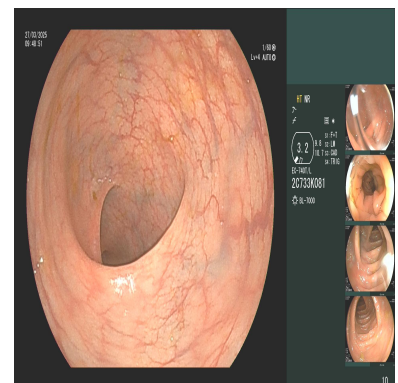

[8]

Signature

Sh Sh

นพ.ประทีป จันทรสิงห์

Reported by EndoCAPTURE