



โรงพยาบาลวชิรรมารมี

HN : 0055785

AN :

1 หมู่ที่ 13 ตำบล บ้านนา อำเภอลำลูกกา จังหวัดปทุมธานี
พิจิตร 66140

Name : นายเชิด มูลทองคำ
Age : 01-01-1966 (59 ปี)

Gender: Male
Location :

โครงการคัดกรองมะเร็งลำไส้
(Colonoscopy Screening)

Operation Date : 27-03-2568 09:31:01
Treatment Coverage :

Screening Report (Colonoscopy)

ENDOSCOPIST

นพ.ประทีป จันทรสิงห์

ASSISTANTS

N/A

ATTENDENT

PATIENT IN: 09:31:01

OPERATION TIME : 09:31:01 - 09:44:14 (13 Minutes)

WITHDRAWAL TIME : - 09:44:14 (584 Minutes)

INSERTION TIME : 09:31:01 - 00000000 (571 Minutes)

PLACE : Station 1

ENDOSCOPE USED : medica SN 00000 [medica]

BRIEF HISTORY :

INDICATION :

ANESTHESIA : IV sedation

MEDICATION : Propofol 50 mg.

Dormicum 1 mg.

Fentanyl 25 mcg.

BOWEL PREPARATION : Good picopep

TECHNIQUE : None

FINDINGS:

Anal canal:	Normal
Rectum:	Normal
Sigmoid Colon:	Normal
Descending Colon:	small polyp 1 cm
Splenic flexure:	Normal
Transverse Colon:	Normal
Hepatic flexure:	Normal
Ascending Colon:	Normal
Appendiceal Orifice:	Normal
Cecum:	Normal
Terminal ileum:	Normal

POST-DIAGNOSTIC

K635 Colonic polyp

PROCEDURE

4523 Colonoscopy

4542 Polypectomy

SPECIMEN : polyp 1 Bottle

COMPLICATION : No Immediate Complication

ESTIMATED BLOOD LOSS : N/A

BLOOD TRANSFUSION : N/A

PLAN : N/A



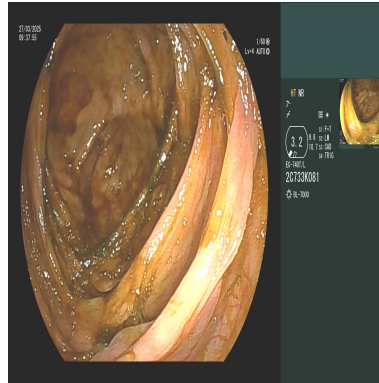

[1]



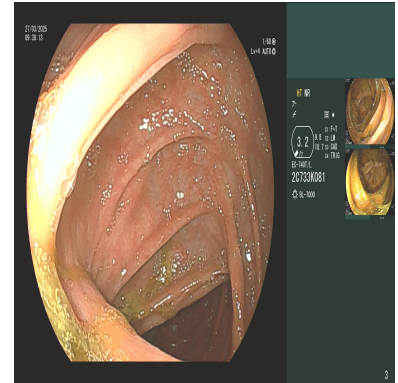

[2]



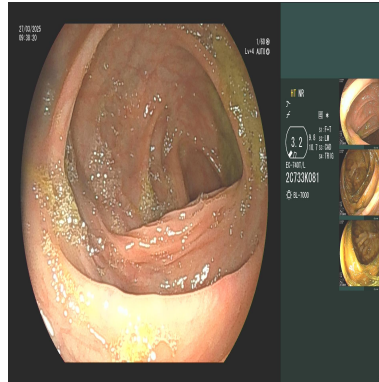

[3]



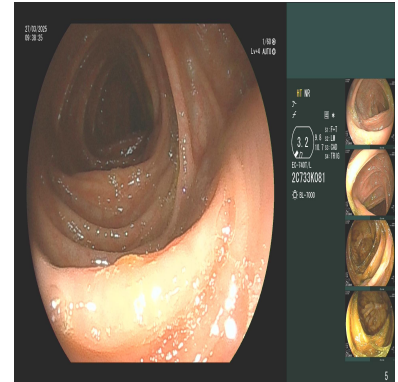

[4]



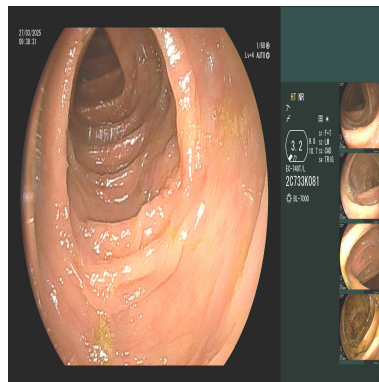

[5]



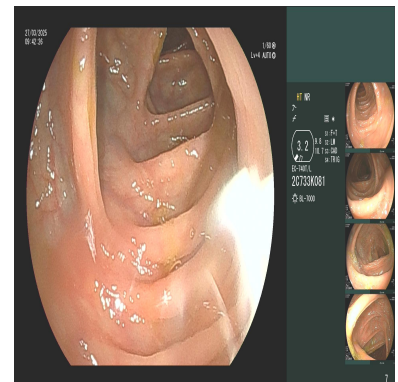

[6]



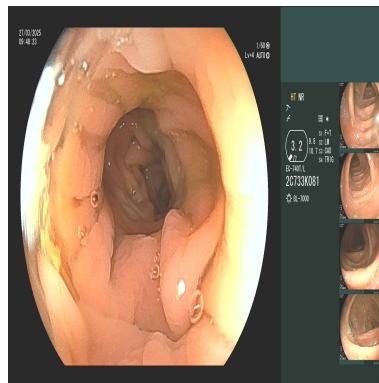

[7]



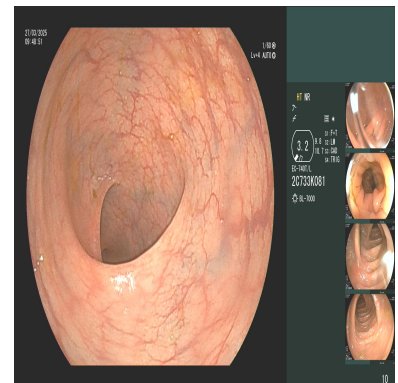

[8]

Signature

Sh Sh

นพ.ประทีป จันทรสิงห์

Reported by EndoCAPTURE