



โรงพยาบาลวชิรารมี

HN : 0057497

AN :

1 หมู่ที่ 13 ตำบล บ้านนา อำเภอลำลูกกา
พิจิตร 66140

Name : น.ส.บุญนาถ มั่นสกุล

Gender: Female

Age : 01-01-1960 (65 ปี)

Location :

โครงการคัดกรองมะเร็งลำไส้

Operation Date : 27-03-2568 10:02:00

(Colonoscopy Screening)

Treatment Coverage :

Screening Report (Colonoscopy)

ENDOSCOPIST

ASSISTANTS

ATTENDENT

นพ.ธิตวัฒน์ เพชรภักดิ์

N/A

PATIENT IN: 10:02:00

OPERATION TIME : 10:02:00 - 10:16:34 (14 Minutes)

WITHDRAWAL TIME : - 10:16:34 (616 Minutes)

INSERTION TIME : 10:02:00 - 00000000 (602 Minutes)

PLACE : Station 1

ENDOSCOPE USED : medica SN 00000 [medica]

BRIEF HISTORY :

INDICATION : CRC screening

ANESTHESIA : IV sedation

MEDICATION : Propofol 70 mg.

Dormicum 1 mg.

Fentanyl 25 mcg.

BOWEL PREPARATION : Good

TECHNIQUE : None

FINDINGS:

Anal canal: Normal

Rectum: Normal

Sigmoid Colon: Normal

Descending Colon: Normal

Splenic flexure: multiple diverticulosis

Transverse Colon: Normal

Hepatic flexure: Normal

Ascending Colon: Normal

Appendiceal Orifice: Normal

Cecum: Normal

Terminal ileum: Normal

POST-DIAGNOSTIC

K573 Diverticulitis/Diverticulosis/Diverticulum

PROCEDURE

4523 Colonoscopy

COMPLICATION : None Complication

ESTIMATED BLOOD LOSS : N/A

BLOOD TRANSFUSION : N/A

PLAN : N/A



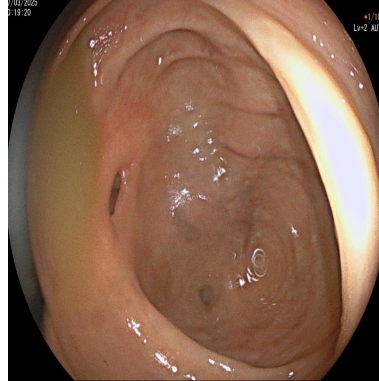

[1]



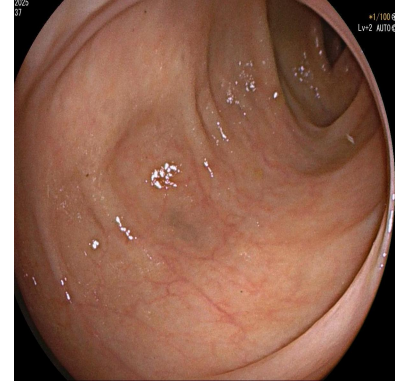

[2]



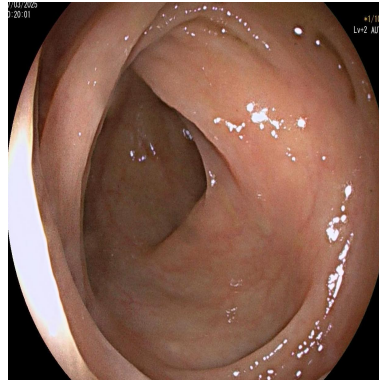

[3]



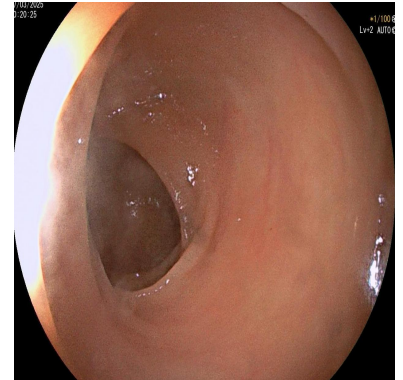

[4]



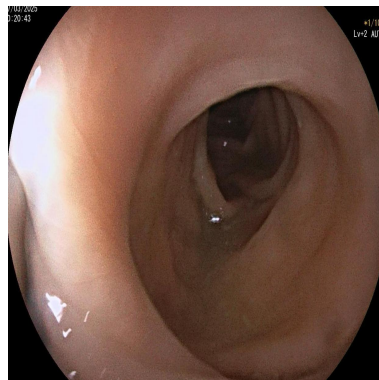

[5]



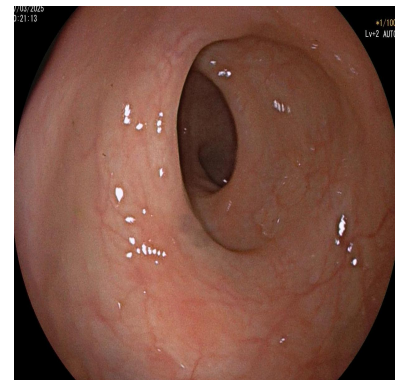

[6]



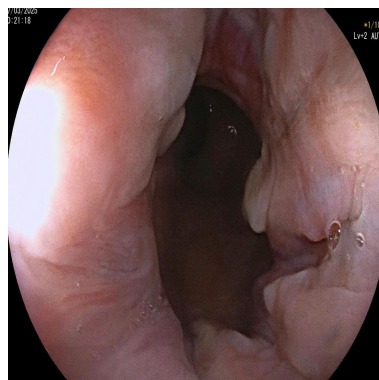

[7]

Signature _____ นพ.ธิตวัฒน์ เพชรภักดิ์

Reported by EndoCAPTURE