



โรงพยาบาลวชิรรมารมี

HN : 0067870

AN :

1 หมู่ที่ 13 ตำบล บ้านนา อำเภอลำลูกกา จังหวัดปทุมธานี
พ.ร.บ. 66140

Name : นายมัน รอดเขียว
Age : 01-01-1974 (51 ปี)

Gender: Male
Location :

โครงการคัดกรองมะเร็งลำไส้
(Colonoscopy Screening)

Operation Date : 27-03-2568 09:58:27
Treatment Coverage :

Screening Report (Colonoscopy)

ENDOSCOPIST

นพ.ระวิน ชาญมนตรี

ASSISTANTS

N/A

ATTENDENT

PATIENT IN: 09:58:27

OPERATION TIME : 09:58:27 - 11:03:13 (64 Minutes)

WITHDRAWAL TIME : - 11:03:13 (663 Minutes)

INSERTION TIME : 09:58:27 - 00000000 (598 Minutes)

PLACE :

ENDOSCOPE USED : medica SN 00000 [medica]

BRIEF HISTORY : FIT test positive

INDICATION : CRC screening

ANESTHESIA : IV sedation

MEDICATION : Propofol 330 mg.

Dormicum 1 mg.

Fentanyl 50 mcg.

PRE-DIAGNOSTIC : FIT test positive

BOWEL PREPARATION : Fair

TECHNIQUE : None

FINDINGS:

Anal canal:	Normal
Rectum:	Normal
Sigmoid Colon:	Normal
Descending Colon:	Normal
Splenic flexure:	Normal
Transverse Colon:	Normal
Hepatic flexure:	Normal
Ascending Colon:	Normal
Appendiceal Orifice:	Normal
Cecum:	Normal
Terminal ileum:	Normal

POST-DIAGNOSTIC

Normal Colonoscopy

PROCEDURE

None Other Procedure

COMPLICATION : None Complication

ESTIMATED BLOOD LOSS : N/A

BLOOD TRANSFUSION : N/A

PLAN : N/A



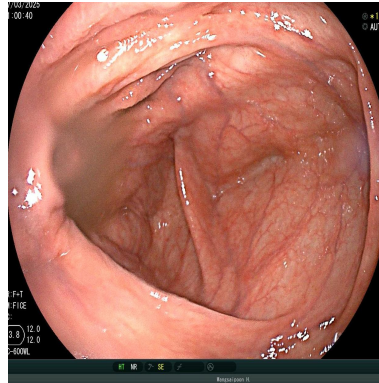

[1]Cecum



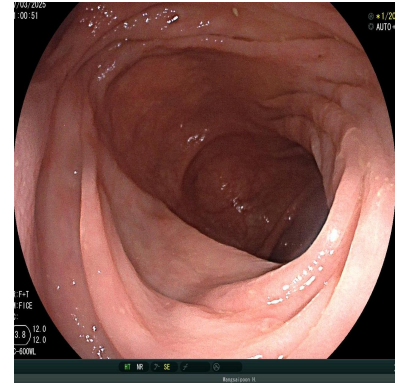

[2]Transverse Colon



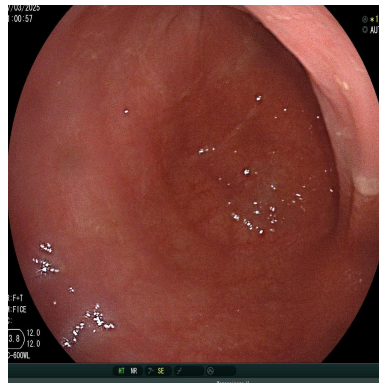

[3]Descending Colon



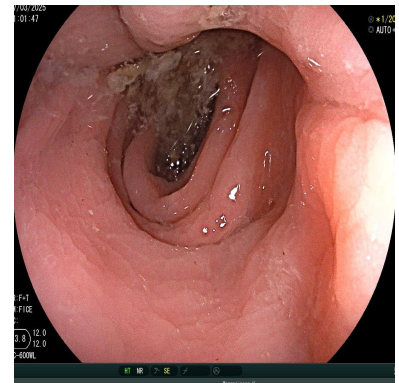

[4]Descending Colon



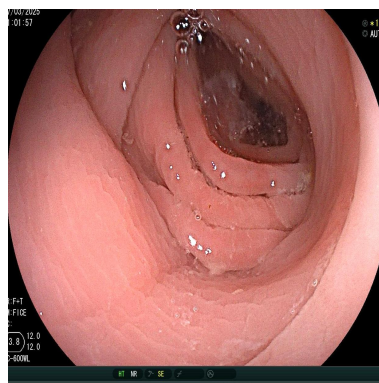

[5]Sigmoid Colon



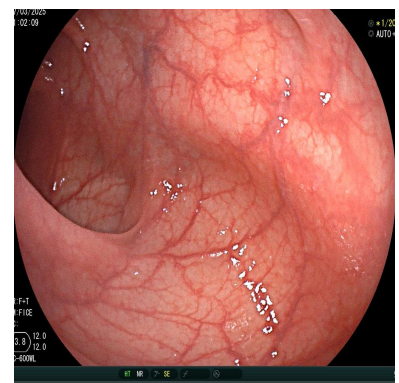

[6]Rectum



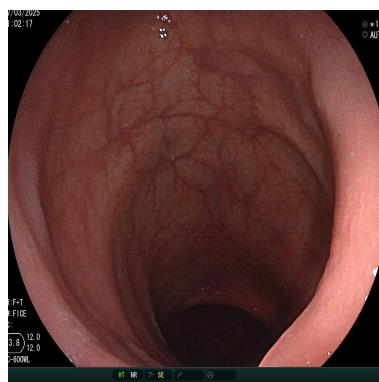

[7]Rectum



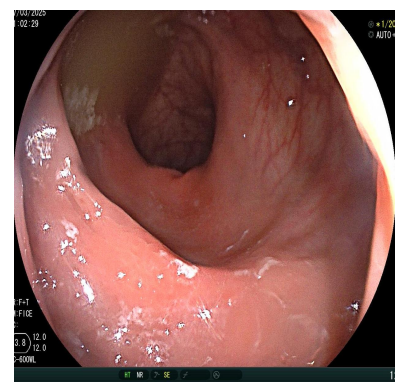

[8]Rectum

Signature

ระวิน

นพ.ระวิน ชาญมนตรี

Reported by EndoCAPTURE