



โรงพยาบาลมะเรียงชลบุรี
หมู่ที่ 2 300 ตำบล เสม็ด
อำเภอเมืองชลบุรี ชลบุรี 20000

HN : 1431-66

Name : นางธัญชนก สุวรรณรงค์

Age : 01-01-1972 (53 ปี)

Operation Date : 04-04-2568 12:58:58

Treatment Coverage :

AN :

Gender: Female

Location :

โครงการคัดกรองมะเร็งลำไส้
(Colonoscopy Screening)

Screening Report (Colonoscopy)

ENDOSCOPIST

พ.ชัชยุทธ สิงห์นิยม

ASSISTANTS

N/A

ATTENDENT

พ.ชัชยุทธ สิงห์นิยม

PATIENT IN: 12:58:58

OPERATION TIME : 12:58:58 - 13:23:50 (24 Minutes)

WITHDRAWAL TIME :

INSERTION TIME :

PLACE :

ENDOSCOPE USED : medica SN 00000 [medica]

BRIEF HISTORY : CRC screening

INDICATION : CRC screening

ANESTHESIA : IV sedation

MEDICATION : N/A

PRE-DIAGNOSTIC : None Pre-Diagnosis

BOWEL PREPARATION : Good

TECHNIQUE : Water Infusion

FINDINGS:

Anal canal: Normal

Rectum: Normal

Sigmoid Colon: Normal

Descending Colon: Focal thickening of mucosa at 60 cm from AV, biopsy was done (x 4 pieces)

Splenic flexure: Normal

Transverse Colon: Normal

Hepatic flexure: Normal

Ascending Colon: Normal

Appendiceal Orifice: Normal

Cecum: Normal

Terminal ileum: N/A

POST-DIAGNOSTIC

K529 Colitis

PROCEDURE

4523 Colonoscopy

4525 Biopsy

SPECIMEN : mucosa at 60 cm Bottle

COMPLICATION : No Immediate Complication

ESTIMATED BLOOD LOSS : N/A

BLOOD TRANSFUSION : N/A

PLAN : N/A

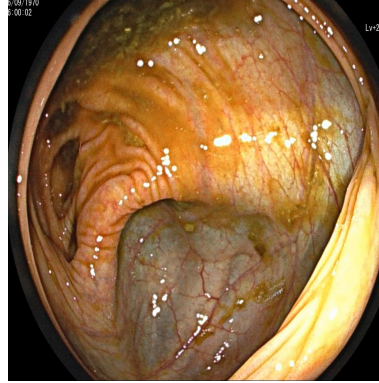

[1]Cecum

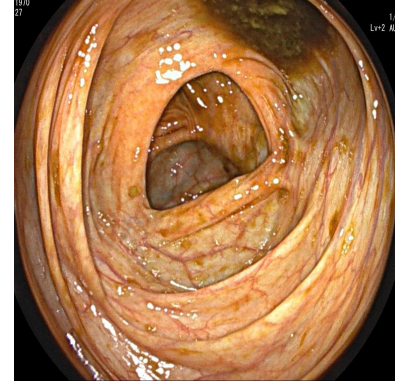

[2]Ascending Colon

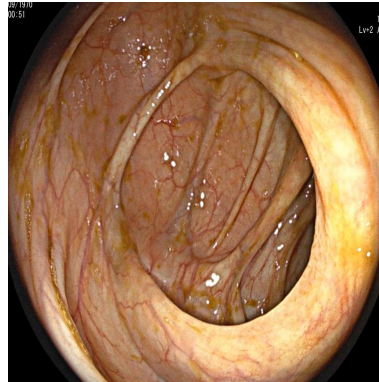

[3]Hepatic flexure

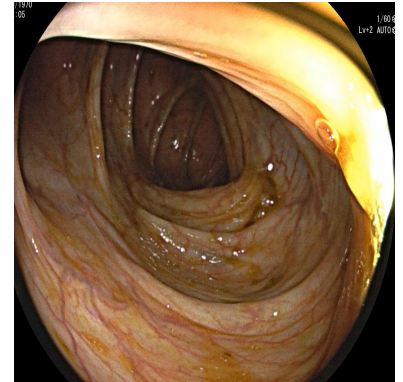

[4]Transverse Colon

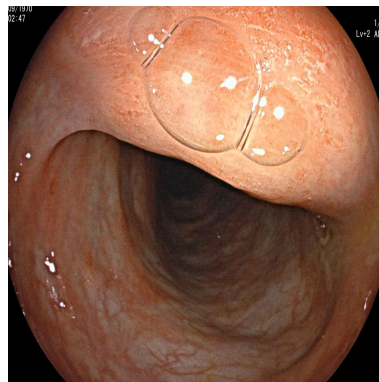

[5]Descending Colon

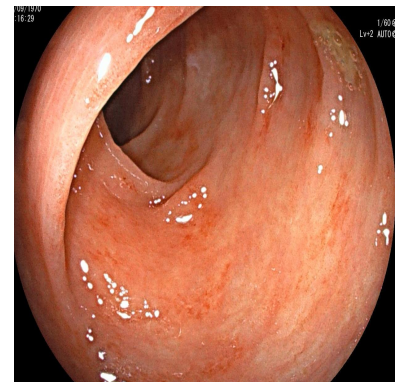

[6]Sigmoid Colon

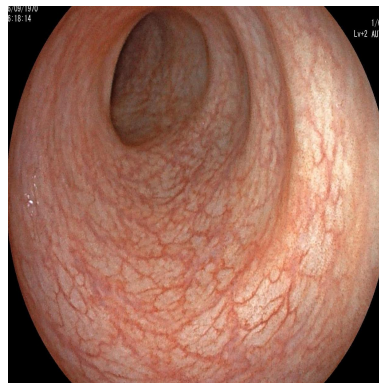

[7]Rectum

Signature _____ พ.ชัชยุทธ สิงห์นิยม

Reported by EndoCAPTURE