



โรงพยาบาลมะเร็งชลบุรี  
หมู่ที่ 2 300 ตำบล เสนีต  
อำเภอเมืองชลบุรี ชลบุรี 20000

HN : 1587-67

Name : นางประจักษ์ ขาวผ่อง

Age : 01-01-1960 ( 65 ปี )

Operation Date : 03-04-2568 10:29:17

Treatment Coverage :

AN :

Gender: Female

Location :

โครงการคัดกรองมะเร็งลำไส้

(Colonoscopy Screening)

Screening Report (Colonoscopy)

#### ENDOSCOPIST

พญพรชนก จารุงศ์วิชย์

#### ASSISTANTS

N/A

#### ATTENDENT

พญพรชนก จารุงศ์วิชย์

PATIENT IN: 10:29:17

OPERATION TIME : 10:29:17 - 11:05:58 ( 36 Minutes )

WITHDRAWAL TIME :

INSERTION TIME :

PLACE :

ENDOSCOPE USED : medica SN 00000 [medica]

BRIEF HISTORY :

INDICATION : CRC screening

ANESTHESIA : N/A

MEDICATION : N/A

BOWEL PREPARATION : Good

TECHNIQUE : None

FINDINGS:

|                      |        |
|----------------------|--------|
| Anal canal:          | Normal |
| Rectum:              | Normal |
| Sigmoid Colon:       | Normal |
| Descending Colon:    | Normal |
| Splenic flexure:     | Normal |
| Transverse Colon:    | Normal |
| Hepatic flexure:     | Normal |
| Ascending Colon:     | Normal |
| Appendiceal Orifice: | Normal |
| Cecum:               | Normal |
| Terminal ileum:      | Normal |

POST-DIAGNOSTIC  
PROCEDURE

4523 Colonoscopy

COMPLICATION : None Complication

ESTIMATED BLOOD LOSS : N/A

BLOOD TRANSFUSION : N/A

PLAN : N/A



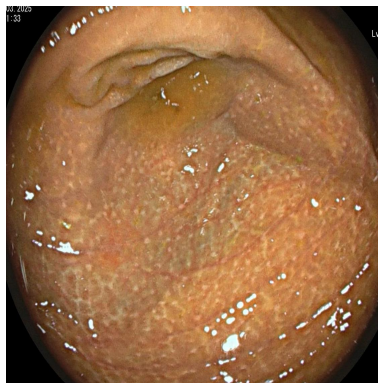

[1]Cecum



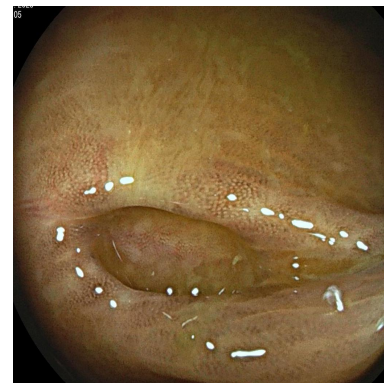

[2]Ascending Colon



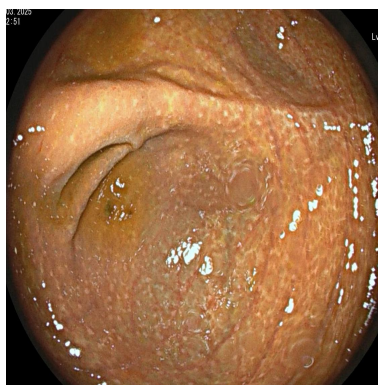

[3]Ascending Colon



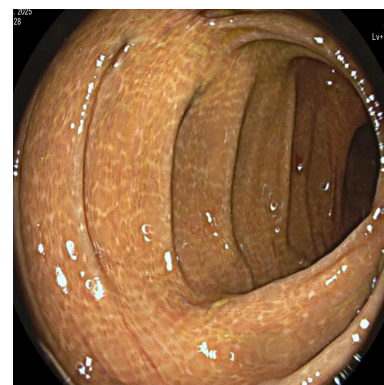

[4]Transverse Colon



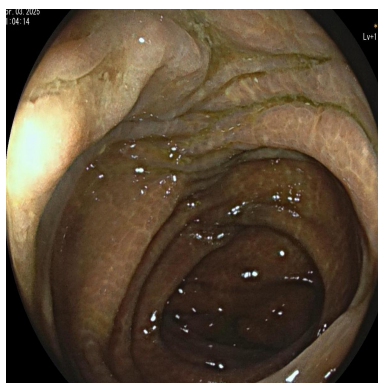

[5]Transverse Colon



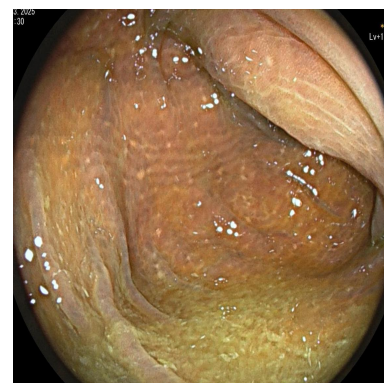

[6]Descending Colon



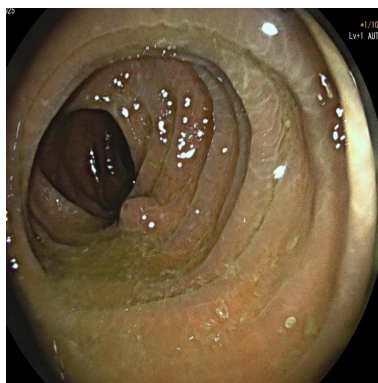

[7]Sigmoid Colon



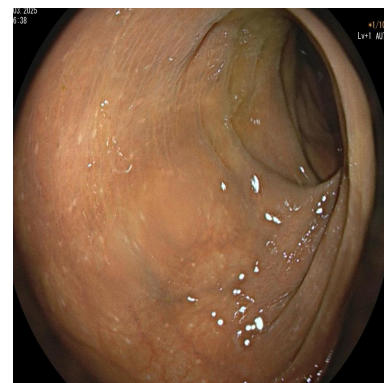

[8]Rectum

Signature \_\_\_\_\_ พญพรชนก จารุงศ์วิชย์

Reported by EndoCAPTURE