



โรงพยาบาลมะเร็งชลบุรี
หมู่ที่ 2 300 ตำบล เสนีถ
อำเภอเมืองชลบุรี ชลบุรี 20000

HN : 1587-67

Name : นางประจักษ์ ขาวผ่อง

Age : 01-01-1960 (65 ปี)

Operation Date : 03-04-2568 10:29:17

Treatment Coverage :

AN :

Gender: Female

Location :

โครงการคัดกรองมะเร็งลำไส้

(Colonoscopy Screening)

Screening Report (Colonoscopy)

ENDOSCOPIST

พญพรชนก จารุงศ์วิชย์

ASSISTANTS

N/A

ATTENDENT

พญพรชนก จารุงศ์วิชย์

PATIENT IN: 10:29:17

OPERATION TIME : 10:29:17 - 11:05:58 (36 Minutes)

WITHDRAWAL TIME :

INSERTION TIME :

PLACE :

ENDOSCOPE USED : medica SN 00000 [medica]

BRIEF HISTORY :

INDICATION : CRC screening

ANESTHESIA : N/A

MEDICATION : N/A

BOWEL PREPARATION : Good

TECHNIQUE : None

FINDINGS:

Anal canal: Normal

Rectum: Normal

Sigmoid Colon: Normal

Descending Colon: Normal

Splenic flexure: Normal

Transverse Colon: Normal

Hepatic flexure: Normal

Ascending Colon: Normal

Appendiceal Orifice: Normal

Cecum: Normal

Terminal ileum: Normal

POST-DIAGNOSTIC

PROCEDURE

4523 Colonoscopy

COMPLICATION : None Complication

ESTIMATED BLOOD LOSS : N/A

BLOOD TRANSFUSION : N/A

PLAN : N/A



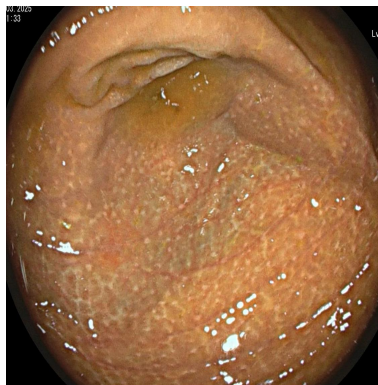

[1]Cecum



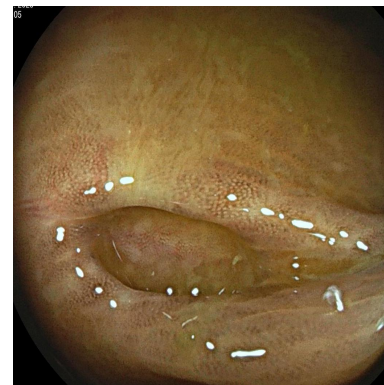

[2]Ascending Colon



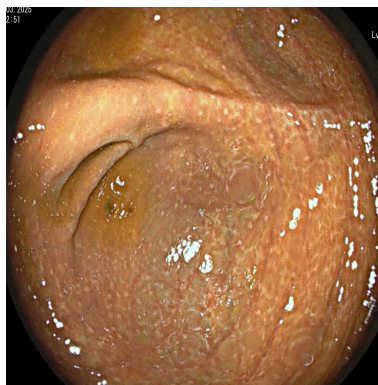

[3]Ascending Colon



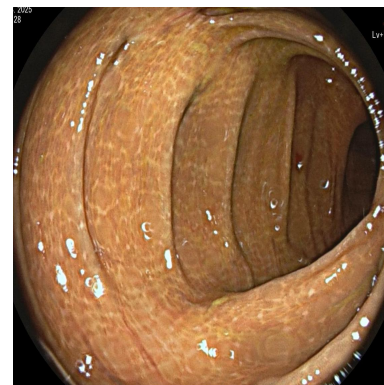

[4]Transverse Colon



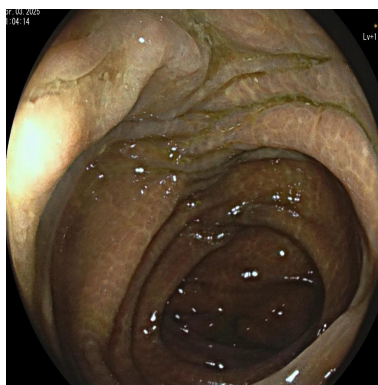

[5]Transverse Colon



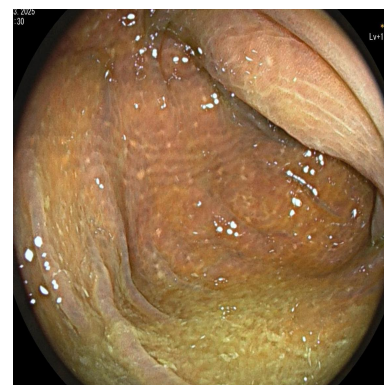

[6]Descending Colon



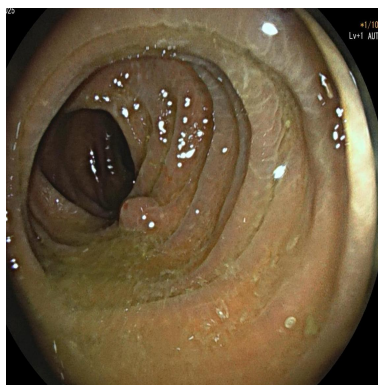

[7]Sigmoid Colon



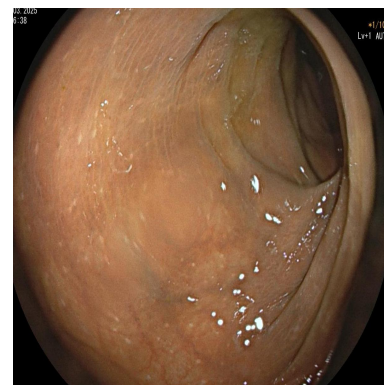

[8]Rectum

Signature _____ พญพรชนก จารุงศ์วิชย์

Reported by EndoCAPTURE