โรงพยาบาลมะเร็งชลบุรี

หมู่ที่ 2 300 ตำบล เสม็ด
อำเภอเมืองชลบุรี ชลบุรี 20000

HN : 1607-50

Name : นางสาวพิชญาภา พิชะยะ
Age : 01-01-1968 (57 ปี)
Operation Date : 04-04-2568 08:05:15
Treatment Coverage :

AN :

Gender: Female
Location :

โครงการคัดกรองมะเร็งลำไส้
(Colonoscopy Screening)
Screening Report (Colonoscopy)

ENDOSCOPIST
พญ.ธิดารัตน์ สุขสีดา

ASSISTANTS
N/A

ATTENDENT

PATIENT IN: 08:05:15
OPERATION TIME : 08:05:15 - 08:28:00 (22 Minutes)
WITHDRAWAL TIME :
INSERTION TIME :
PLACE :
ENDOSCOPE USED : medica SN 00000 [medica]
BRIEF HISTORY :
INDICATION : CRC screening
ANESTHESIA : IV sedation
MEDICATION : N/A
PRE-DIAGNOSTIC : None Pre-Diagnosis
BOWEL PREPARATION : Good
TECHNIQUE : None
FINDINGS:

Anal canal:	Normal
Rectum:	Normal
Sigmoid Colon:	Normal
Descending Colon:	Normal
Splenic flexure:	Normal
Transverse Colon:	Normal
Hepatic flexure:	Normal
Ascending Colon:	Normal
Appendiceal Orifice:	Normal
Cecum:	Normal
Terminal ileum:	Normal

POST-DIAGNOSTIC PROCEDURE
4523 Colonoscopy

COMPLICATION : None Complication
ESTIMATED BLOOD LOSS : N/A
BLOOD TRANSFUSION : N/A
PLAN : N/A

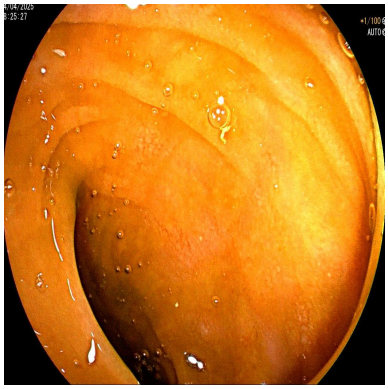
[1]

[2]

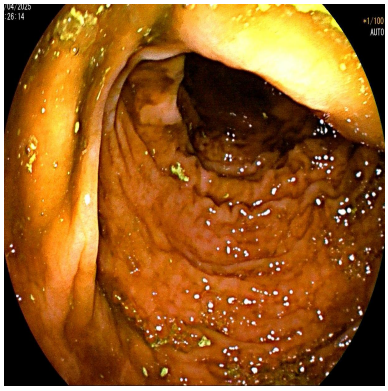
[3]

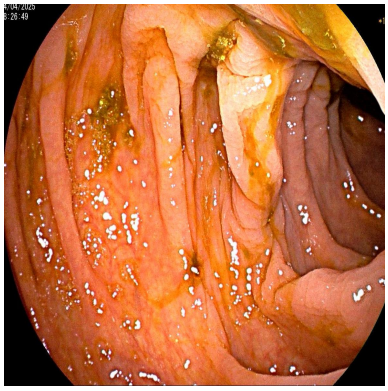
[4]

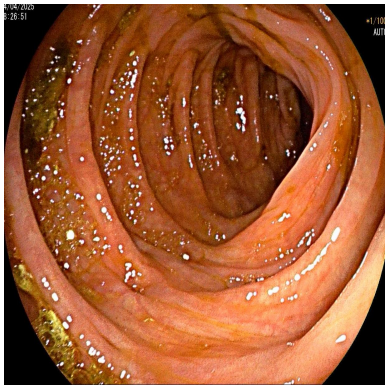
[5]

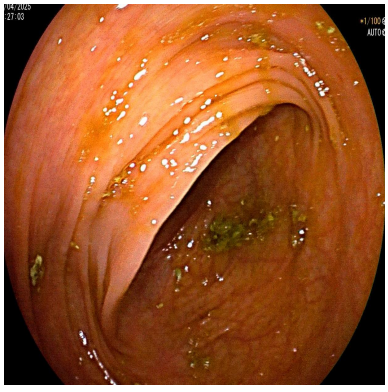
[6]

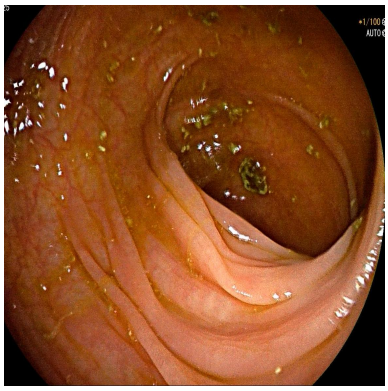
[7]

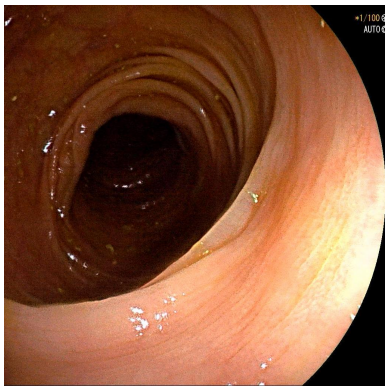
[8]

Signature_____ พญ.ธิดารัตน์ สุขสีดา

Reported by EndoCAPTURE

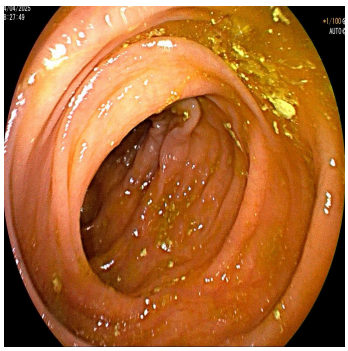

[9]

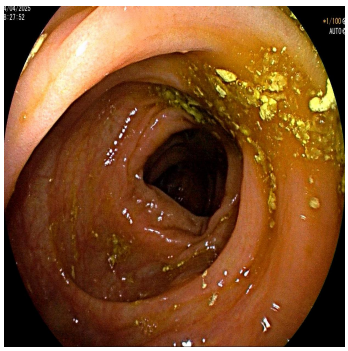

[10]

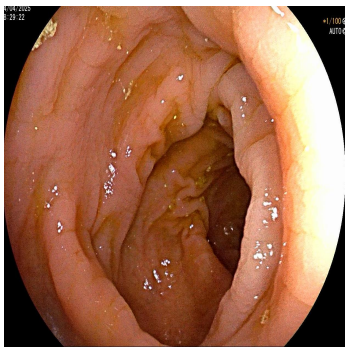

[11]

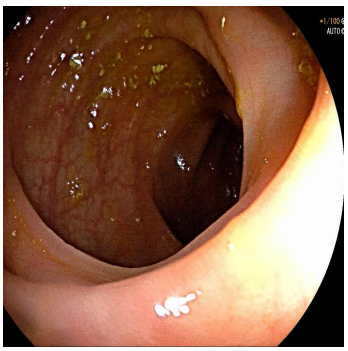

[12]

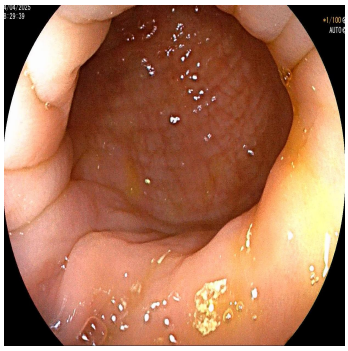

[13]

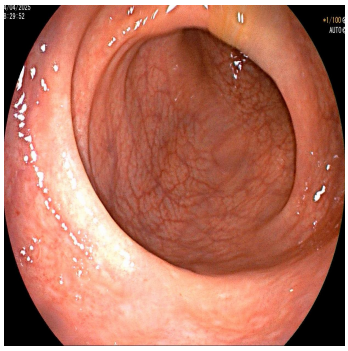

[14]