โรงพยาบาลมะเร็งชลบุรี

หมู่ที 2 300 ตำบล เสม็ด
อำเภอเมืองชลบุรี ชลบุรี 20000

HN : 1639-68

Name : นายสุรเชษฐ์ ทองจันทร์
Age : 01-01-1958 (67 ปี)
Operation Date : 03-04-2568 13:09:54
Treatment Coverage :

AN :

Gender: Male
Location :

โครงการคัดกรองมะเร็งลำไส้
(Colonoscopy Screening)
Screening Report (Colonoscopy)

ENDOSCOPIST
นพ.ชัยยุทธ สิงหนิยม

ASSISTANTS
N/A

ATTENDENT

PATIENT IN: 13:09:54
OPERATION TIME : 13:09:54 - 13:33:20 (23 Minutes)
WITHDRAWAL TIME :
INSERTION TIME :
PLACE :
ENDOSCOPE USED : medica SN 00000 [medica]
BRIEF HISTORY : CRC screening
INDICATION : CRC screening
ANESTHESIA : IV sedation
MEDICATION : N/A
PRE-DIAGNOSTIC : CRC screening
BOWEL PREPARATION : Excellent
TECHNIQUE : None
FINDINGS:

Anal canal:	Normal
Rectum:	Sessile polyp 1 cm at lower rectum -- s/p polypectomy with hemoclip
Sigmoid Colon:	Normal
Descending Colon:	Sessile polyp 1 cm at descending colon -- s/p polypectomy with hemoclip
Splenic flexure:	Normal
Transverse Colon:	Normal
Hepatic flexure:	Normal
Ascending Colon:	Normal
Appendiceal Orifice:	Normal
Cecum:	Normal
Terminal ileum:	Normal

POST-DIAGNOSTIC
Sessile polyp at descending colon and lower rectum
PROCEDURE
4523 Colonoscopy
4542 Polypectomy
Hemoclip 2 pcs.
SPECIMEN : sessile polyp 1 cm at descending colon and lower rectum Bottle
COMPLICATION : No Immediate Complication
ESTIMATED BLOOD LOSS : - ml.
BLOOD TRANSFUSION : - ml.
PLAN : N/A

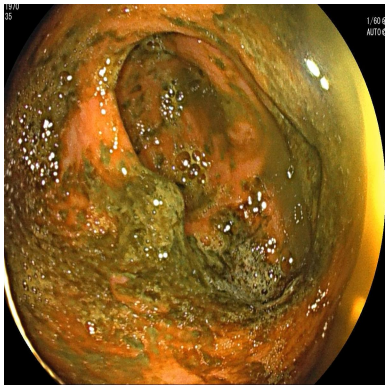
[1]Cecum

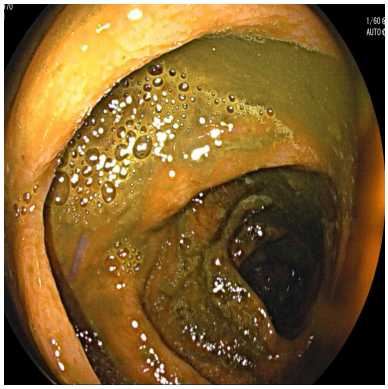
[2]Ascending Colon

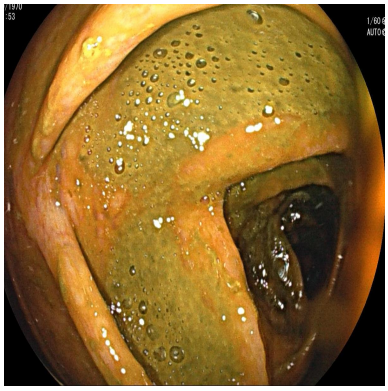
[3]Hepatic flexure

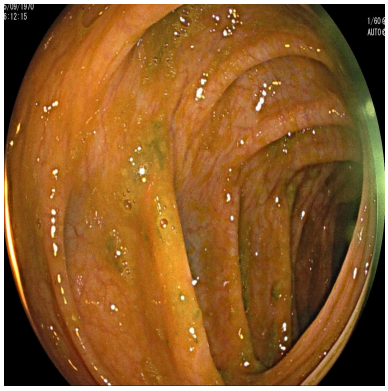
[4]Transverse Colon

[5]Splenic flexure

[6]Descending Colon
Sessile polyp 1 cm at descending colon

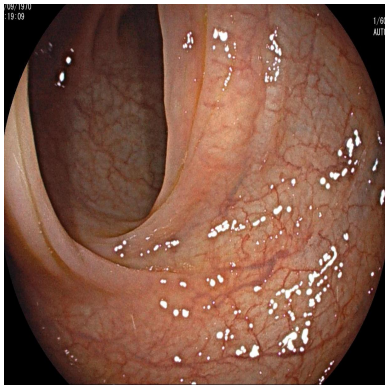

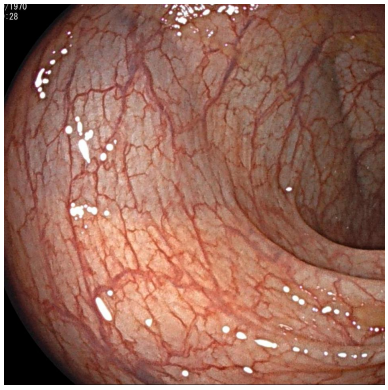

:um

Signature_____ นพ.ชัยยุทธ สิงหนิยม

Reported by EndoCAPTURE

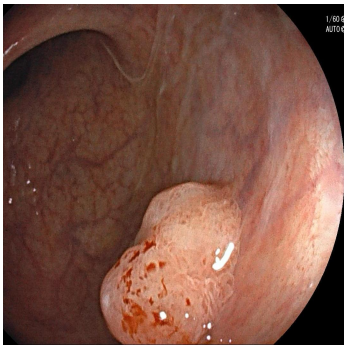

[9] Rectum
Sessile polyp 1 cm at lower rectum