



โรงพยาบาลมะเร็ิงชลบุรี
หมู่ที่ 2 300 ตำบล เสนัด
อำเภอเมืองชลบุรี ชลบุรี 20000

HN : 1769-67

Name : นางสุวณีย์ สารปารัง

Age : 01-01-1974 (51 ปี)

Operation Date : 04-04-2568 13:49:41

Treatment Coverage :

AN :

Gender: Female

Location :

โครงการคัดกรองมะเร็ิงลำไส้

(Colonoscopy Screening)

Screening Report (Colonoscopy)

ENDOSCOPIST

ASSISTANTS

ATTENDENT

นพ.พงศ์พัฒน์ อมรรัตนพงษ์ N/A

PATIENT IN: 13:49:41

OPERATION TIME : 13:49:41 - 14:03:04 (13 Minutes)

WITHDRAWAL TIME :

INSERTION TIME :

PLACE :

ENDOSCOPE USED : medica SN 00000 [medica]

BRIEF HISTORY : FIT test positive

INDICATION : CRC screening

ANESTHESIA : N/A

MEDICATION : N/A

PRE-DIAGNOSTIC :

BOWEL PREPARATION : Fair

TECHNIQUE : None

FINDINGS:

Anal canal:

Normal

Rectum:

Normal

Sigmoid Colon:

Normal

Descending Colon:

Normal

Splenic flexure:

Normal

Transverse Colon:

Normal

Hepatic flexure:

Normal

Ascending Colon:

Normal

Appendiceal Orifice:

Normal

Cecum:

Normal

Terminal ileum:

Normal

POST-DIAGNOSTIC

Normal Colonoscopy

PROCEDURE

4523 Colonoscopy

COMPLICATION : No Immediate Complication

ESTIMATED BLOOD LOSS : N/A

BLOOD TRANSFUSION : N/A

PLAN : N/A



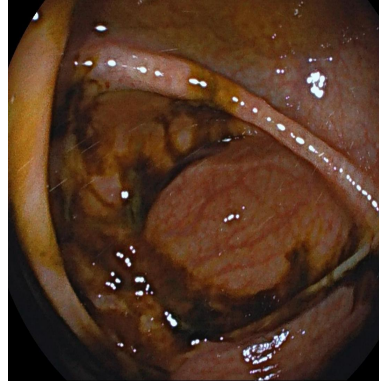

[1]Cecum



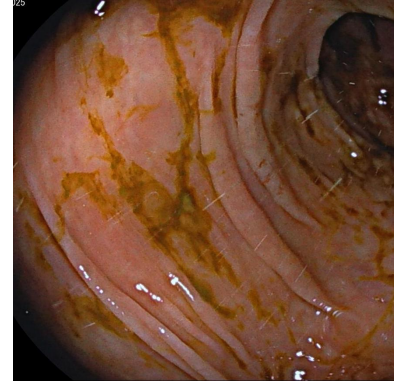

[2]Ascending Colon



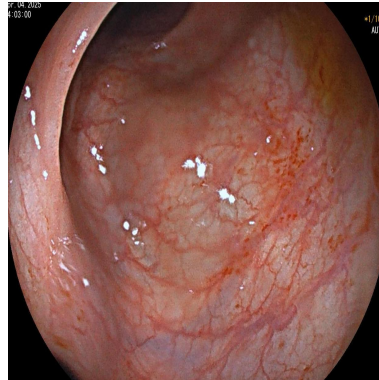

[3]Hepatic flexure



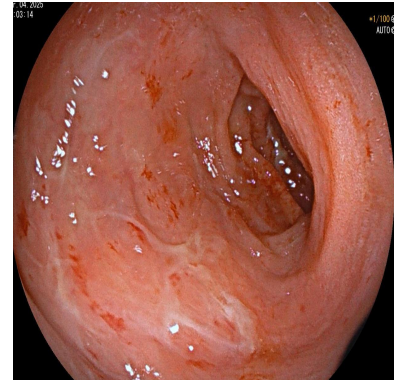

[4]Transverse Colon



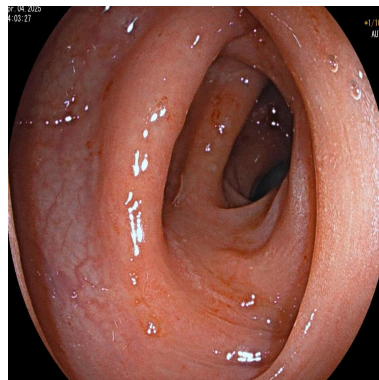

[5]Splenic flexure



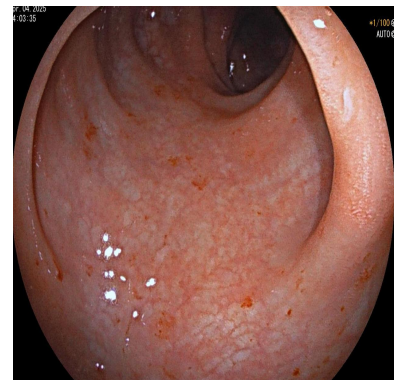

[6]Sigmoid Colon

Signature _____ นพ.พงศ์พัฒน์ อมรรัตนพงษ์

Reported by EndoCAPTURE