



โรงพยาบาลมหาราชนครเชียงใหม่
หมู่ที่ 2 300 ตำบล สดุด
อำเภอเมืองชลบุรี ชลบุรี 20000

HN : 1799-68

Name : นายชวิน ภัทรบุรุษ

Age : 01-01-1970 (55 ปี)

Operation Date : 03-04-2568 13:22:31

Treatment Coverage :

AN :

Gender: Male

Location :

โครงการคัดกรองมะเร็งลำไส้

(Colonoscopy Screening)

Screening Report (Colonoscopy)

ENDOSCOPIST

endocapture

ASSISTANTS

N/A

ATTENDENT

นพ.พงศ์พัฒน์ อมรรัตนพงษ์

PATIENT IN: 13:22:31

OPERATION TIME : 13:22:31 - 13:50:16 (27 Minutes)

WITHDRAWAL TIME :

INSERTION TIME :

PLACE :

ENDOSCOPE USED : medica SN 00000 [medica]

BRIEF HISTORY : CRC screening

INDICATION : CRC screening

ANESTHESIA : IV sedation

MEDICATION : N/A

PRE-DIAGNOSTIC : CRC screening

BOWEL PREPARATION : Good

TECHNIQUE : None

FINDINGS:

Anal canal:

Normal

Rectum:

Normal

Sigmoid Colon:

sessile polyp NICE 2, 4 mm at 30 cm from AV -> EMR + hemoclipx1

Descending Colon:

Normal

Splenic flexure:

Normal

Transverse Colon:

Normal

Hepatic flexure:

Normal

Ascending Colon:

Normal

Appendiceal Orifice:

Normal

Cecum:

Normal

Terminal ileum:

Normal

POST-DIAGNOSTIC

K635 Colonic polyp

PROCEDURE

4523 Colonoscopy

4542 Polypectomy

Hemoclip 1 pcs. 4836 EMR

SPECIMEN : colonic polyp 1 Bottle

COMPLICATION : None Complication

ESTIMATED BLOOD LOSS : - ml.

BLOOD TRANSFUSION : - ml.

PLAN : N/A



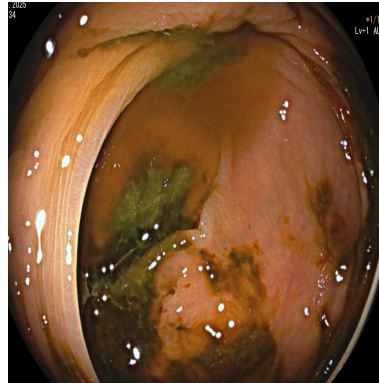

[1]Cecum



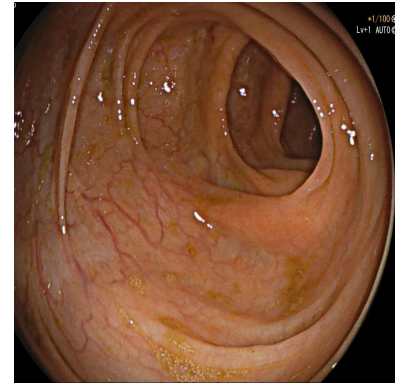

[2]Ascending Colon



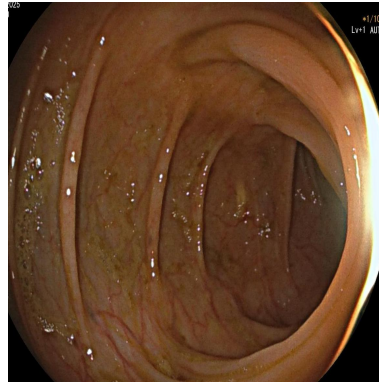

[3]Hepatic flexure



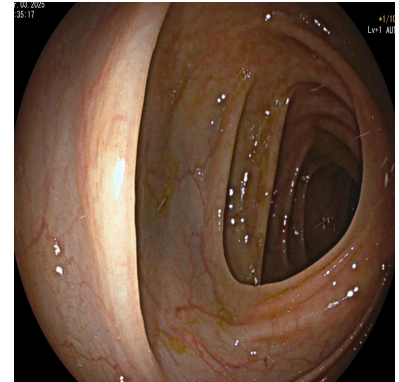

[4]Transverse Colon



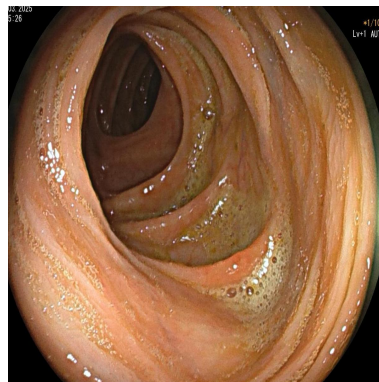

[5]Splenic flexure



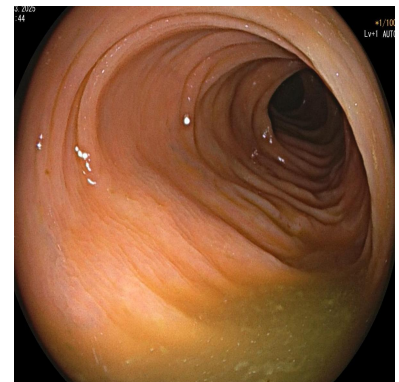

[6]Descending Colon



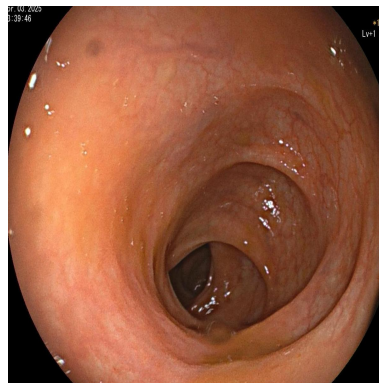

[7]Sigmoid Colon



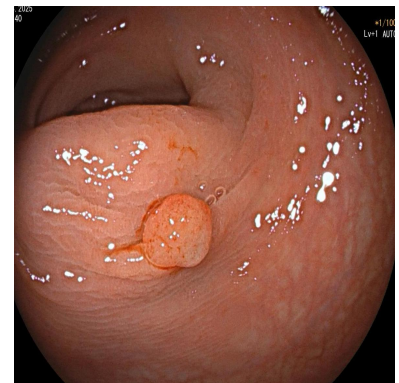

[8]Sigmoid Colon
polyp NICE 2 at 30 cm from AV
Reported by EndoCAPTURE

Signature _____ endocapture



โรงพยาบาลมะเร็งชลบุรี
หมู่ที่ 2 300 ตำบล เสม็ด
อำเภอเมืองชลบุรี ชลบุรี 20000

HN : 1799-68

Name : นายชวิน ภัทรบุรุษ

Age : 01-01-1970 (55 ปี)

Operation Date : 03-04-2568 13:22:31

Treatment Coverage :

AN :

Gender: Male

Location :

โครงการคัดกรองมะเร็งลำไส้

(Colonoscopy Screening)

Screening Report (Colonoscopy)



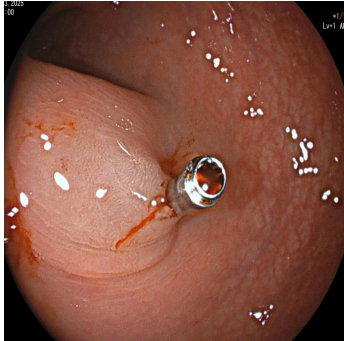

[9] Sigmoid Colon
EMR + hemoclip



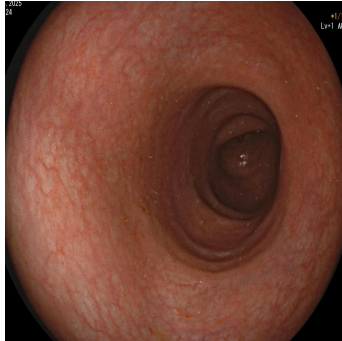

[10] Rectum



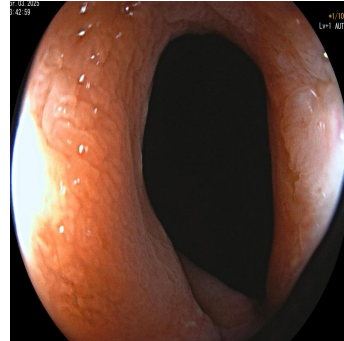

[11] Anal canal

Signature_____endocapture

Reported by EndoCAPTURE