



โรงพยาบาลมะเร็งชลบุรี
หมู่ที่ 2 300 ตำบล เสนีต
อำเภอเมืองชลบุรี ชลบุรี 20000

HN : 1846-66

Name : นางสาวอ้อย มีเชาว์

Age : 01-01-1973 (52 ปี)

Operation Date : 03-04-2568 12:34:46

Treatment Coverage :

AN :

Gender: Female

Location :

โครงการคัดกรองมะเร็งลำไส้

(Colonoscopy Screening)

Screening Report (Colonoscopy)

ENDOSCOPIST

ASSISTANTS

นพ.พงศ์พัฒน์ อมรวัฒนพงษ์ N/A

ATTENDENT

PATIENT IN: 12:34:46

OPERATION TIME : 12:34:46 - 13:16:01 (41 Minutes)

WITHDRAWAL TIME :

INSERTION TIME :

PLACE :

ENDOSCOPE USED : medica SN 00000 [medica]

BRIEF HISTORY : LGIB

INDICATION : LGIB

ANESTHESIA : IV sedation

MEDICATION : N/A

PRE-DIAGNOSTIC : CA cervix S/P RT with LGIB

BOWEL PREPARATION : Poor

TECHNIQUE : None

FINDINGS:

Anal canal:

normal

Rectum:

rectal ulcer

Sigmoid Colon:

telangiectasia with
contact bleeding at 20-40
cm of AV (upper rectum
to sigmoid)

Descending Colon:

normal

Splenic flexure:

N/A

Transverse Colon:

N/A

Hepatic flexure:

N/A

Ascending Colon:

N/A

Appendiceal Orifice:

N/A

Cecum:

N/A

Terminal ileum:

N/A

POST-DIAGNOSTIC

K627 Radiation proctitis

rectal ulcer

PROCEDURE

4523 Colonoscopy

45433 APC

COMPLICATION : None Complication

ESTIMATED BLOOD LOSS : N/A

BLOOD TRANSFUSION : N/A

PLAN : N/A



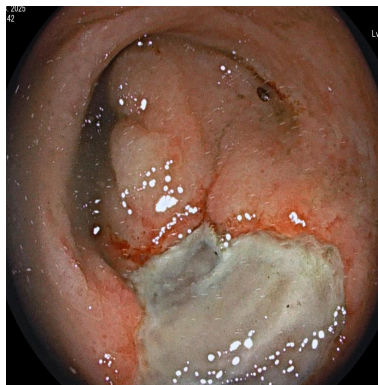

[1]



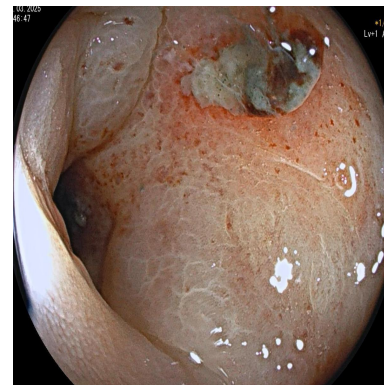

[2]



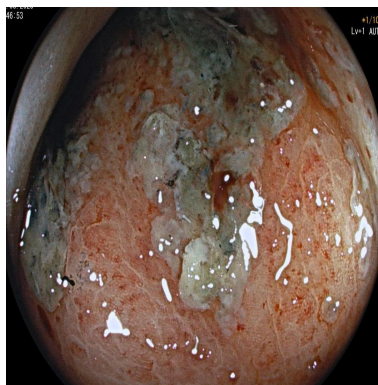

[3]



[4]



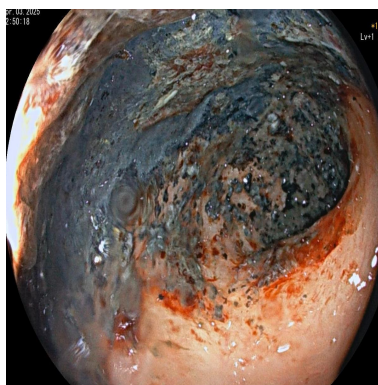

[5]



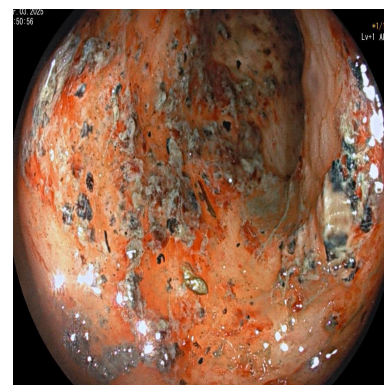

[6]



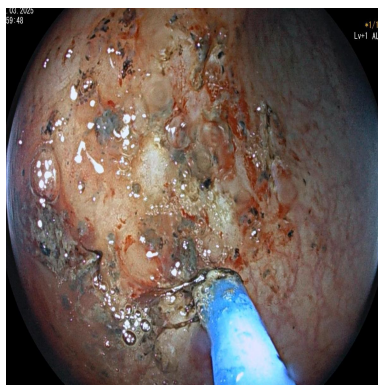

[7]



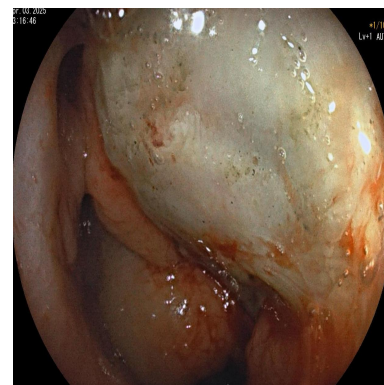

[8]

Signature _____ นพ.พงศ์พัฒน์ อมรวัฒนพงษ์

Reported by EndoCAPTURE