



โรงพยาบาลมະเร็งชลบุรี
หมู่ที่ 2 300 ตำบล เสมัด
อำเภอเมืองชลบุรี ชลบุรี 20000

HN : 1877-64

Name : นายธนวัตร พันธุ์วงษ์

Age : 01-01-1975 (50 ปี)

Operation Date : 04-04-2568 11:30:22

Treatment Coverage :

AN :

Gender: Male

Location :

โครงการคัดกรองมะเร็งลำไส้

(Colonoscopy Screening)

Screening Report (Colonoscopy)

ENDOSCOPIST

นพ.ณัฐชนน ชาติธนวัฒน์

ASSISTANTS

N/A

ATTENDENT

PATIENT IN: 11:30:22

OPERATION TIME : 11:30:22 - 11:59:34 (29 Minutes)

WITHDRAWAL TIME :

INSERTION TIME :

PLACE :

ENDOSCOPE USED : medica SN 00000 [medica]

BRIEF HISTORY : colonoscopy surveillance

INDICATION : CRC screening

ANESTHESIA : IV sedation

MEDICATION : N/A

PRE-DIAGNOSTIC :

BOWEL PREPARATION : Poor

TECHNIQUE : None

FINDINGS:

Anal canal:

Normal

Rectum:

Normal

Sigmoid Colon:

Normal

Descending Colon:

polyp NICE II 35 cm from AV-->polypectomy

Splenic flexure:

Normal

Transverse Colon:

Normal

Hepatic flexure:

Normal

Ascending Colon:

Normal

Appendiceal Orifice:

Normal

Cecum:

Normal

Terminal ileum:

Normal

POST-DIAGNOSTIC

K635 Colonic polyp

PROCEDURE

4542 Polypectomy

COMPLICATION : None Complication

ESTIMATED BLOOD LOSS : N/A

BLOOD TRANSFUSION : N/A

PLAN : N/A



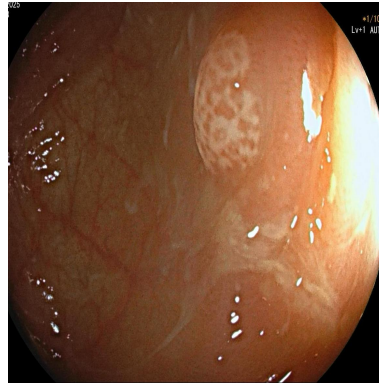

[1]Descending Colon



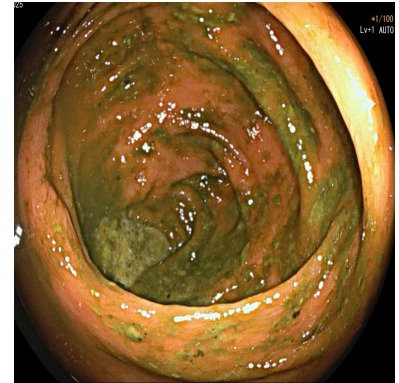

[2]Cecum



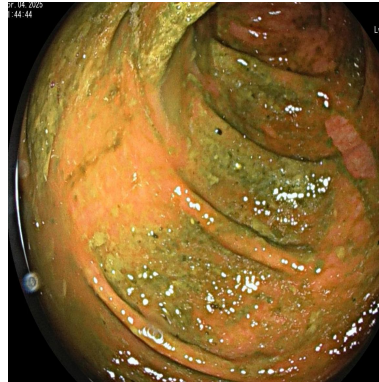

[3]Descending Colon



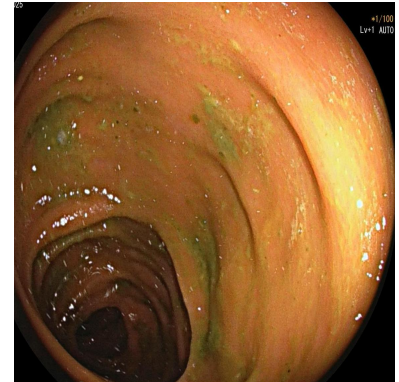

[4]Splenic flexure



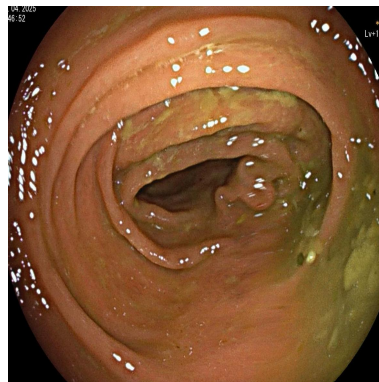

[5]Descending Colon



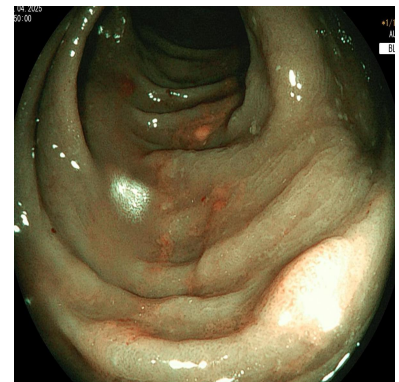

[6]Descending Colon



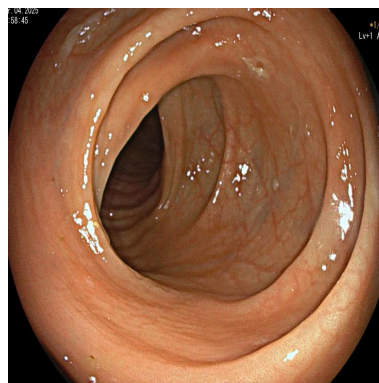

[7]Sigmoid Colon



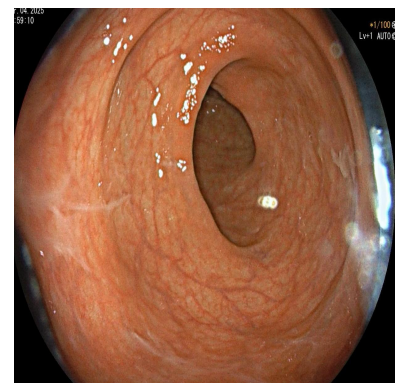

[8]Rectum

Signature _____ นพ.ณัฐชนน ชาติธนวัฒน์

Reported by EndoCAPTURE