



โรงพยาบาลมະเร็งชลบุรี  
หมู่ที่ 2 300 ตำบล เสม็ด  
อำเภอเมืองชลบุรี ชลบุรี 20000

HN : 1888-68

Name : พ.ล.สมศรี เชนจาม

Age : 01-01-1977 ( 48 ปี )

Operation Date : 03-04-2568 08:31:07

Treatment Coverage :

AN :

Gender: Male

Location :

โครงการคัดกรองมะเร็งลำไส้

(Colonoscopy Screening)

Screening Report (Colonoscopy)

#### ENDOSCOPIST

นพ.ชัยยุทธ สิงห์นิยม

#### ASSISTANTS

N/A

#### ATTENDENT

PATIENT IN: 08:31:07

OPERATION TIME : 08:31:07 - 08:44:11 ( 13 Minutes )

WITHDRAWAL TIME :

INSERTION TIME :

PLACE :

ENDOSCOPE USED : medica SN 00000 [medica]

BRIEF HISTORY : CRC screening

INDICATION : CRC screening

ANESTHESIA : IV sedation

MEDICATION : N/A

PRE-DIAGNOSTIC : CRC screening

BOWEL PREPARATION : Good

TECHNIQUE : Water Infusion

#### FINDINGS:

|                      |        |
|----------------------|--------|
| Anal canal:          | Normal |
| Rectum:              | Normal |
| Sigmoid Colon:       | Normal |
| Descending Colon:    | Normal |
| Splenic flexure:     | Normal |
| Transverse Colon:    | Normal |
| Hepatic flexure:     | Normal |
| Ascending Colon:     | Normal |
| Appendiceal Orifice: | Normal |
| Cecum:               | Normal |
| Terminal ileum:      | Normal |

#### POST-DIAGNOSTIC

Normal colonoscope

#### PROCEDURE

4523 Colonoscopy

COMPLICATION : No Immediate Complication

ESTIMATED BLOOD LOSS : - ml.

BLOOD TRANSFUSION : - ml.

PLAN : N/A



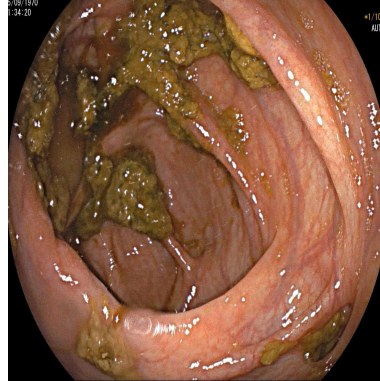

[1]Cecum



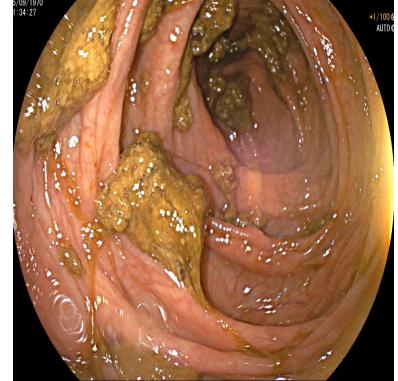

[2]Ascending Colon



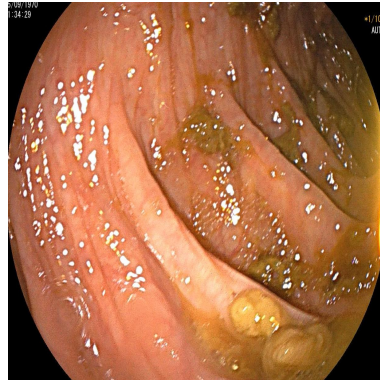

[3]Hepatic flexure



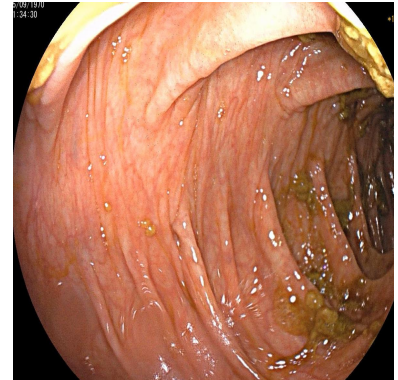

[4]Transverse Colon



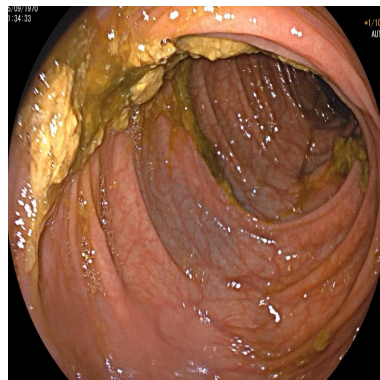

[5]Splenic flexure



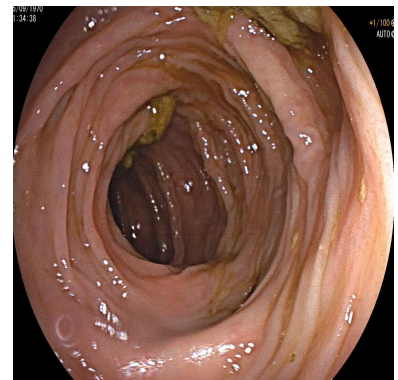

[6]Descending Colon



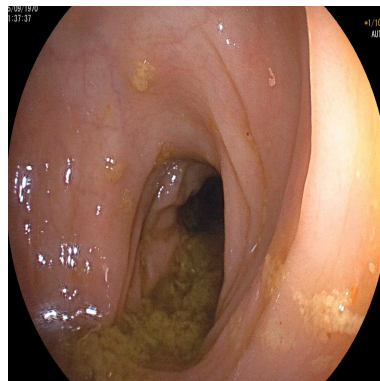

[7]Sigmoid Colon



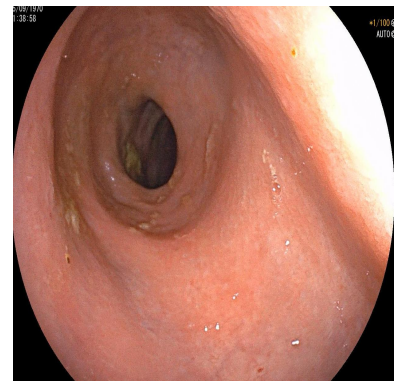

[8]Rectum

Signature \_\_\_\_\_ นพ.ชัยยุทธ สิงห์นิยม

Reported by EndoCAPTURE