



โรงพยาบาลมะเร็งชลบุรี
หมู่ที่ 2 300 ตำบล เสน็ด
อำเภอเมืองชลบุรี ชลบุรี 20000

HN : 1890-68

Name : นางสมร สายแก้ว
Age : 01-01-1957 (68 ปี)

AN :

Gender: Female
Location :

โครงการคัดกรองมะเร็งลำไส้
(Colonoscopy Screening)

Operation Date : 03-04-2568 08:24:25
Treatment Coverage :

Screening Report (Colonoscopy)

ENDOSCOPIST

พญ.ธิดารัตน์ สุขสีดา

ASSISTANTS

N/A

ATTENDENT

PATIENT IN: 08:24:25

OPERATION TIME : 08:24:25 - 09:04:06 (39 Minutes)

WITHDRAWAL TIME :

INSERTION TIME :

PLACE :

ENDOSCOPE USED : medica SN 00000 [medica]

BRIEF HISTORY :

INDICATION : CRC screening

ANESTHESIA : IV sedation

MEDICATION : N/A

BOWEL PREPARATION : Good

TECHNIQUE : None

FINDINGS:

Anal canal:	Normal
Rectum:	Normal
Sigmoid Colon:	Normal
Descending Colon:	Normal
Splenic flexure:	Normal
Transverse Colon:	Normal
Hepatic flexure:	Normal
Ascending Colon:	Normal
Appendiceal Orifice:	Normal
Cecum:	Normal
Terminal ileum:	Normal

POST-DIAGNOSTIC

Normal Colonoscopy

PROCEDURE

4523 Colonoscopy

COMPLICATION : None Complication

ESTIMATED BLOOD LOSS : N/A

BLOOD TRANSFUSION : N/A

PLAN : N/A



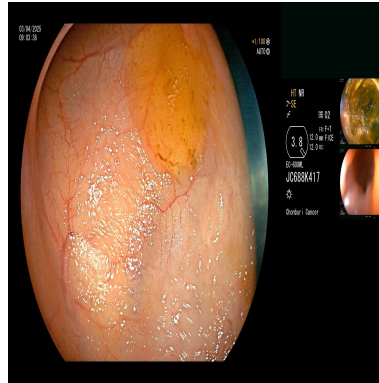

[1]



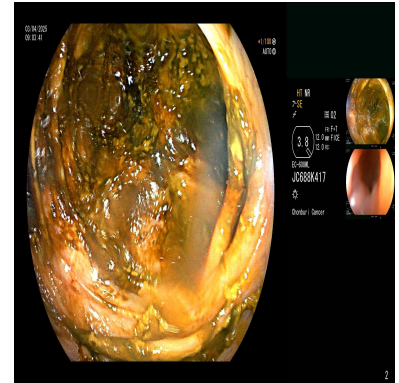

[2]



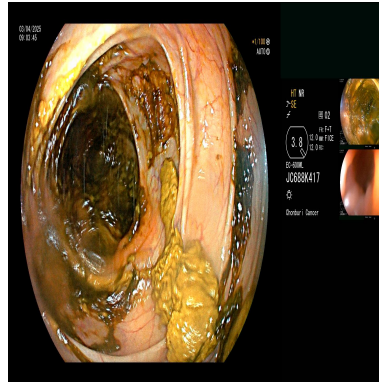

[3]



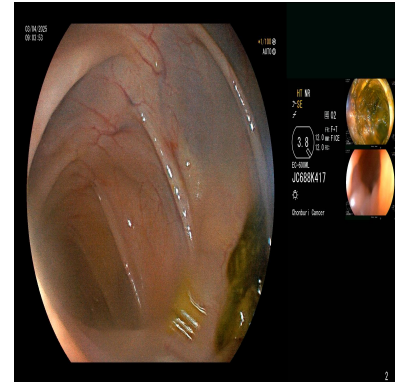

[4]



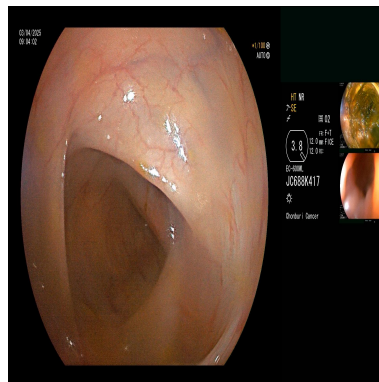

[5]



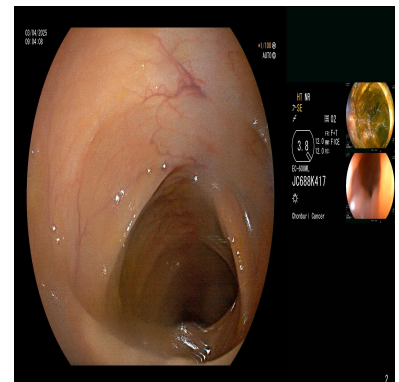

[6]



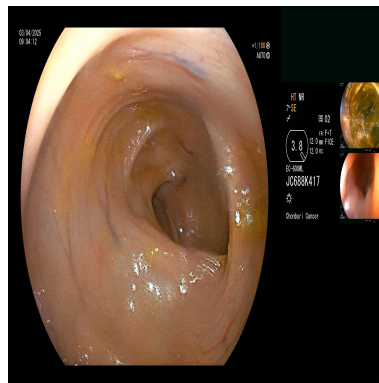

[7]



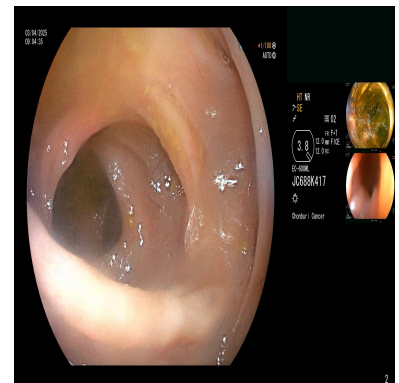

[8]

Signature _____ พญ.ธิดารัตน์ สุขสีดา

Reported by EndoCAPTURE



โรงพยาบาลมะเร็งชลบุรี
หมู่ที่ 2 300 ตำบล เสนีต
อำเภอเมืองชลบุรี ชลบุรี 20000

HN : 1890-68

Name : นางสมร สายแก้ว
Age : 01-01-1957 (68 ปี)

AN :

Gender: Female
Location :

โครงการคัดกรองมะเร็งลำไส้
(Colonoscopy Screening)

Operation Date : 03-04-2568 08:24:25

Treatment Coverage :

Screening Report (Colonoscopy)



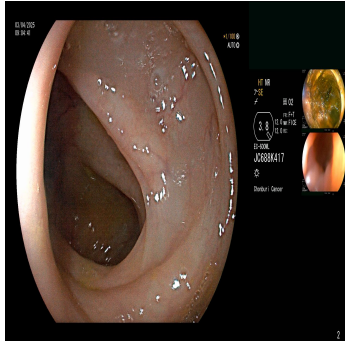

[9]



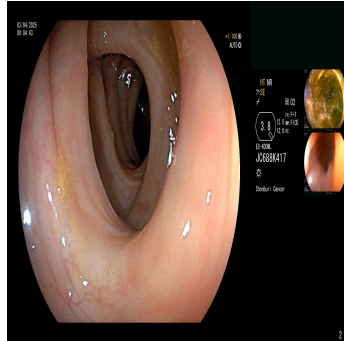

[10]



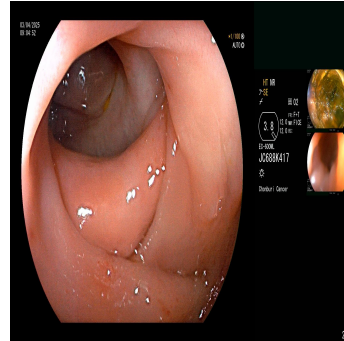

[11]



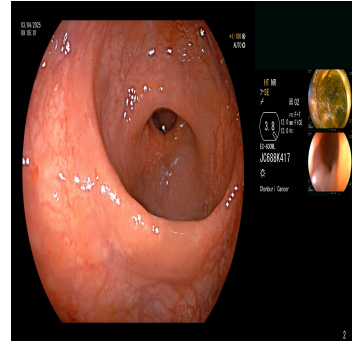

[12]



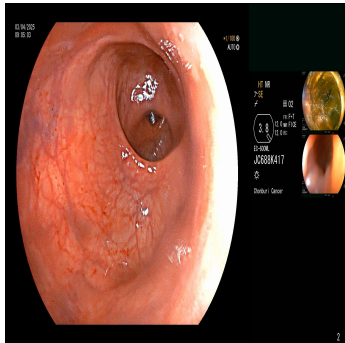

[13]

Signature _____ พญ.ธิดารัตน์ สุขสีดา

Reported by EndoCAPTURE