



โรงพยาบาลมะเร็งชลบุรี
หมู่ที่ 2 300 ตำบล เสม็ด
อำเภอเมืองชลบุรี ชลบุรี 20000

HN : 1891-68

Name : นายยอด ถ้วนถี่
Age : 01-01-1973 (52 ปี)

Operation Date : 03-04-2568 12:19:35

Treatment Coverage :

AN :

Gender: Male

Location :

โครงการคัดกรองมะเร็งลำไส้
(Colonoscopy Screening)

Screening Report (Colonoscopy)

ENDOSCOPIST

endocapture

ASSISTANTS

N/A

ATTENDENT

นพ.พงศ์พัฒน์ อมรวัณนพงษ์

PATIENT IN: 12:19:35

OPERATION TIME : 12:19:35 - 12:34:04 (14 Minutes)

WITHDRAWAL TIME :

INSERTION TIME :

PLACE :

ENDOSCOPE USED : medica SN 00000 [medica]

BRIEF HISTORY : CRC screening

INDICATION : CRC screening

ANESTHESIA : IV sedation

MEDICATION : N/A

PRE-DIAGNOSTIC : CRC screening

BOWEL PREPARATION : Good

TECHNIQUE : Water Infusion

FINDINGS:

Anal canal:	Normal
Rectum:	Normal
Sigmoid Colon:	mild colitis
Descending Colon:	Normal
Splenic flexure:	Normal
Transverse Colon:	Normal
Hepatic flexure:	Normal
Ascending Colon:	Normal
Appendiceal Orifice:	Normal
Cecum:	Normal
Terminal ileum:	Normal

POST-DIAGNOSTIC

colitis

PROCEDURE

4523 Colonoscopy

SPECIMEN : - Bottle

COMPLICATION : None Complication

ESTIMATED BLOOD LOSS : - ml.

BLOOD TRANSFUSION : - ml.

PLAN : - mild colitis at sigmoidplan conservative



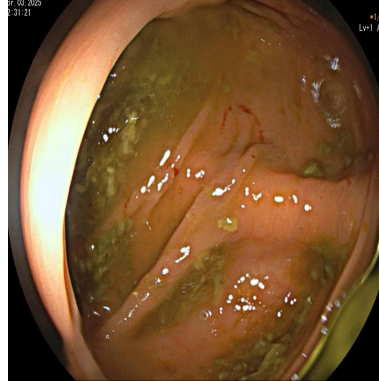

[1]Cecum



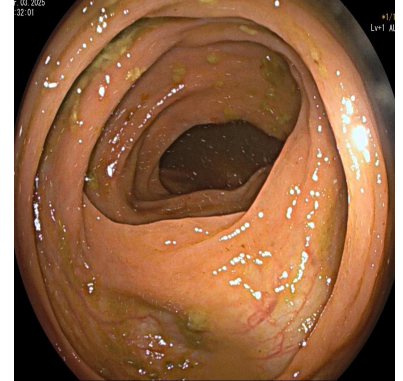

[2]Ascending Colon



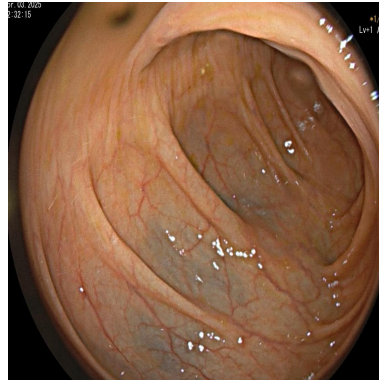

[3]Hepatic flexure



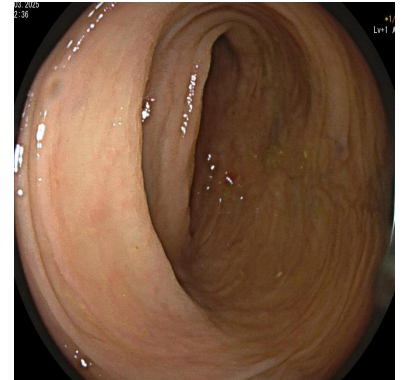

[4]Transverse Colon



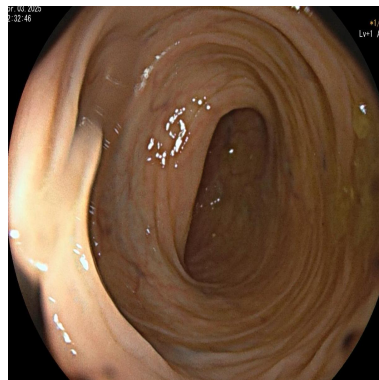

[5]Splenic flexure



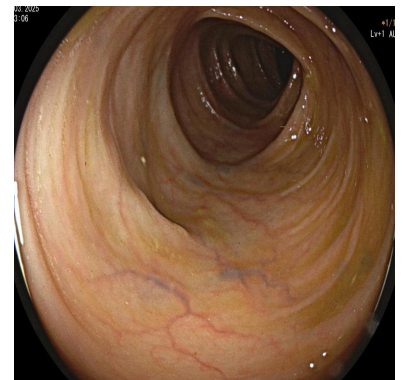

[6]Descending Colon



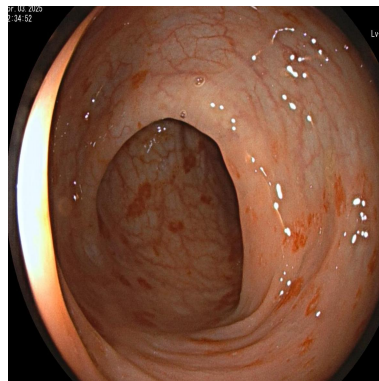

[7]Sigmoid Colon



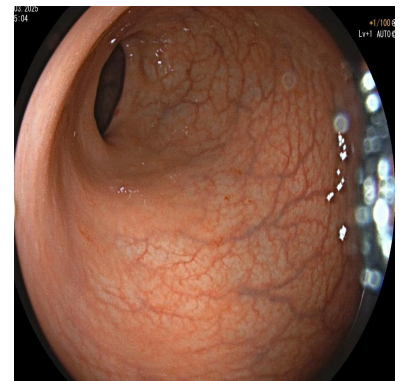

[8]Rectum

Signature_____endocapture

Reported by EndoCAPTURE



โรงพยาบาลมະเร็งชลบุรี
หมู่ที่ 2 300 ตำบล เสมัด
อำเภอเมืองชลบุรี ชลบุรี 20000

HN : 1891-68

Name : นายยอด ถ้วนถี่
Age : 01-01-1973 (52 ปี)

Operation Date : 03-04-2568 12:19:35

Treatment Coverage :

AN :

Gender: Male

Location :

โครงการคัดกรองมะเร็งลำไส้

(Colonoscopy Screening)

Screening Report (Colonoscopy)



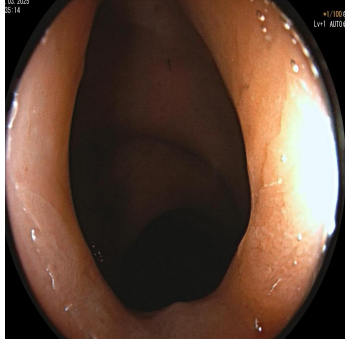

[9] Anal canal

Signature_____endocapture

Reported by EndoCAPTURE