



โรงพยาบาลมะเร็งชลบุรี
หมู่ที่ 2 300 ตำบล เสน็ด
อำเภอเมืองชลบุรี ชลบุรี 20000

โครงการคัดกรองมะเร็งลำไส้
(Colonoscopy Screening)

Screening Report (Colonoscopy)

HN : 1980-68

Name : นางสุภัทรา ชลพนารักษ์

Age : 01-01-1970 (55 ปี)

Operation Date : 03-04-2568 11:31:38

Treatment Coverage :

AN :

Gender: Female

Location :

ENDOSCOPIST

ASSISTANTS

นพ.พงศ์พัฒน์ อมรวัฒน์พงษ์ N/A

ATTENDENT

PATIENT IN: 11:31:38

OPERATION TIME : 11:31:38 - 11:47:39 (16 Minutes)

WITHDRAWAL TIME :

INSERTION TIME :

PLACE :

ENDOSCOPE USED : medica SN 00000 [medica]

BRIEF HISTORY : FIT +

INDICATION : CRC screening

ANESTHESIA : N/A

MEDICATION : N/A

PRE-DIAGNOSTIC :

BOWEL PREPARATION : Fair

TECHNIQUE : None

FINDINGS:

Anal canal:

Normal

Rectum:

Normal

Sigmoid Colon:

Normal

Descending Colon:

Normal

Splenic flexure:

Normal

Transverse Colon:

Normal

Hepatic flexure:

Normal

Ascending Colon:

Normal

Appendiceal Orifice:

Normal

Cecum:

Normal

Terminal ileum:

N/A

POST-DIAGNOSTIC

Normal Colonoscopy

PROCEDURE

4523 Colonoscopy

COMPLICATION : None Complication

ESTIMATED BLOOD LOSS : N/A

BLOOD TRANSFUSION : N/A

PLAN : N/A



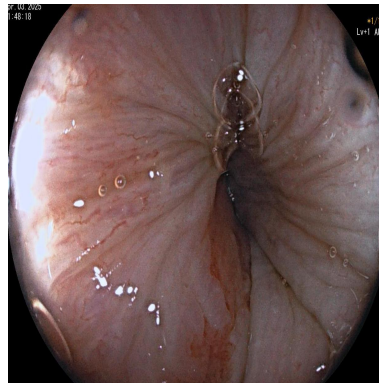

[1]



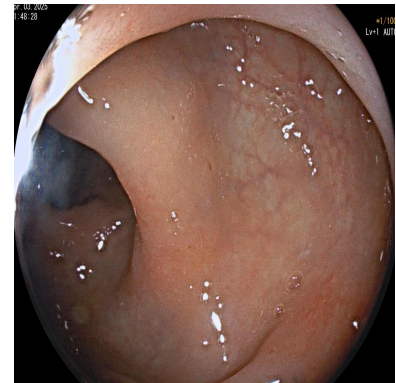

[2]



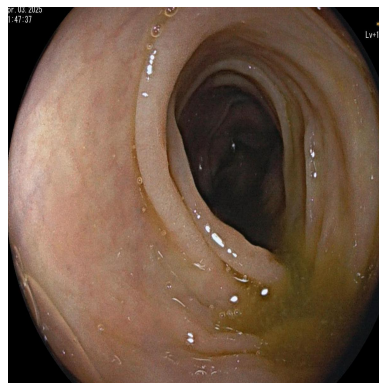

[3]



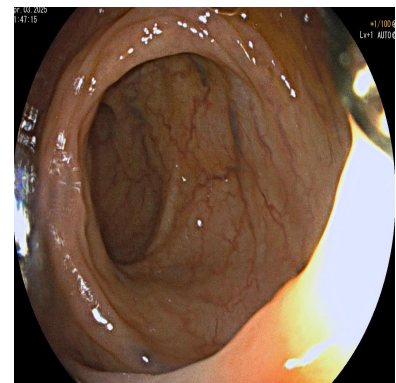

[4]



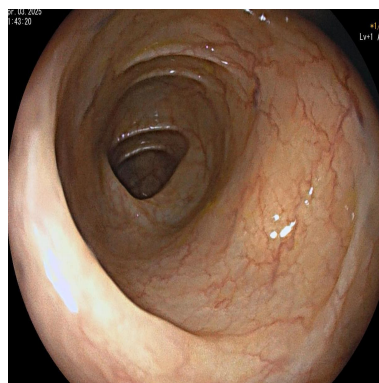

[5]



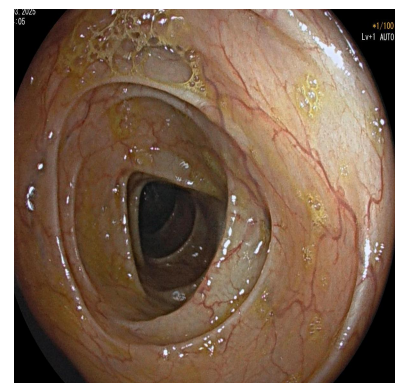

[6]



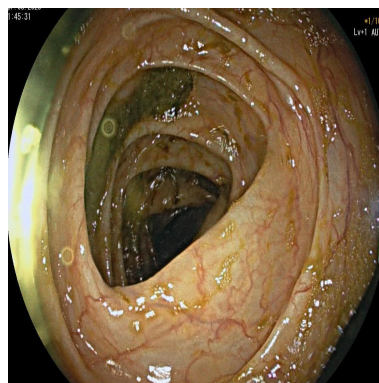

[7]



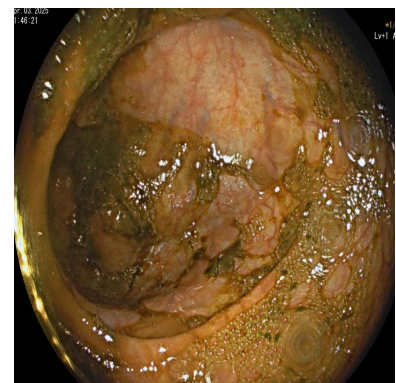

[8]

Signature _____ นพ.พงศ์พัฒน์ อมรวัฒน์พงษ์

Reported by EndoCAPTURE