



โรงพยาบาลมะเร็ิงชลบุรี
หมู่ที่ 2 300 ตำบล เสน็ด
อำเภอเมืองชลบุรี ชลบุรี 20000

HN : 2030-68

Name : นางสาวกรรณิการ์ เพียรสวา

Age : 01-01-1994 (31 ปี)

Operation Date : 03-04-2568 13:53:13

Treatment Coverage :

AN :

Gender: Female

Location :

โครงการคัดกรองมะเร็ิงลำไส้

(Colonoscopy Screening)

Screening Report (Colonoscopy)

ENDOSCOPIST

นพ.ชัยยุทธ สิงห์นิยม

ASSISTANTS

N/A

ATTENDENT

PATIENT IN: 13:53:13

OPERATION TIME : 13:53:13 - 14:02:47 (9 Minutes)

WITHDRAWAL TIME :

INSERTION TIME :

PLACE :

ENDOSCOPE USED : medica SN 00000 [medica]

BRIEF HISTORY : CRC screening

INDICATION : CRC screening

ANESTHESIA : IV sedation

MEDICATION : N/A

PRE-DIAGNOSTIC : CRC screening

BOWEL PREPARATION : Excellent

TECHNIQUE : Water Infusion

FINDINGS:

Anal canal:	Normal
Rectum:	Normal
Sigmoid Colon:	Normal
Descending Colon:	Normal
Splenic flexure:	Normal
Transverse Colon:	Normal
Hepatic flexure:	Normal
Ascending Colon:	Normal
Appendiceal Orifice:	Normal
Cecum:	Normal
Terminal ileum:	Normal

POST-DIAGNOSTIC

Normal Colonoscopy

PROCEDURE

4523 Colonoscopy

SPECIMEN : - Bottle

COMPLICATION : No Immediate Complication

ESTIMATED BLOOD LOSS : - ml.

BLOOD TRANSFUSION : - ml.

PLAN : N/A



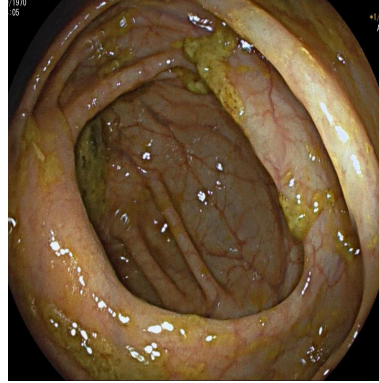

[1]Cecum



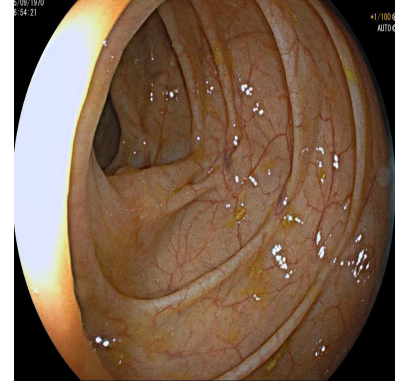

[2]Ascending Colon



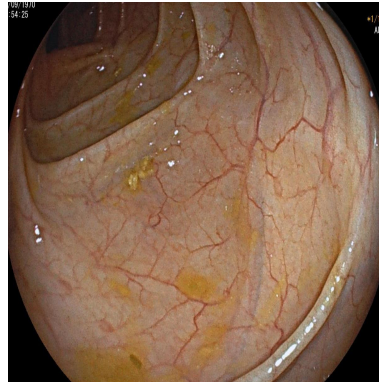

[3]Hepatic flexure



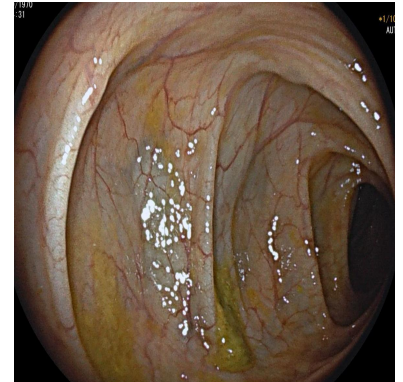

[4]Transverse Colon



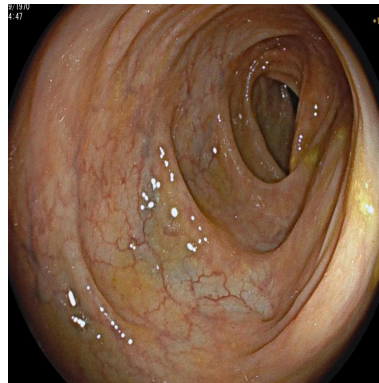

[5]Splenic flexure



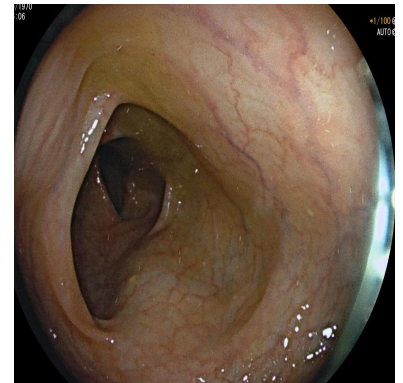

[6]Descending Colon



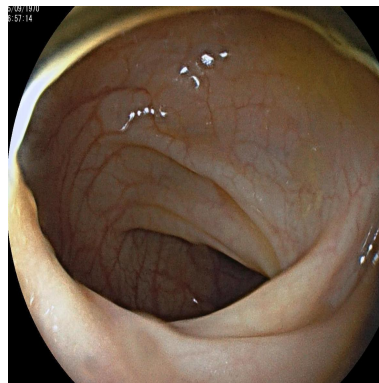

[7]Sigmoid Colon



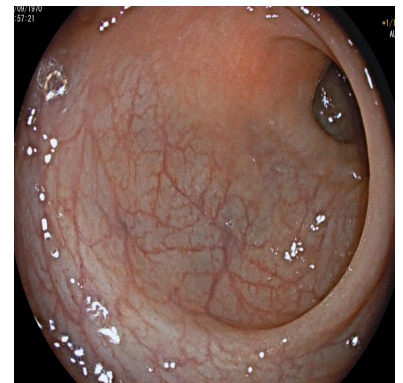

[8]Rectum

Signature _____ นพ.ชัยยุทธ สิงห์นิยม

Reported by EndoCAPTURE