



โรงพยาบาลมะเร็ิงชลบุรี
หมู่ที่ 2 300 ตำบล เสน็ด
อำเภอเมืองชลบุรี ชลบุรี 20000

HN : 2062-68

Name : นางกัญญา วสิกรัตน์
Age : 01-01-1974 (51 ปี)

AN :

Gender: Female
Location :

โครงการคัดกรองมะเร็ิงลำไส้
(Colonoscopy Screening)
Screening Report (Colonoscopy)

Operation Date : 04-04-2568 12:47:55
Treatment Coverage :

ENDOSCOPIST

ASSISTANTS

ATTENDENT

นพ.พงศ์พัฒน์ อมรรัตนพงษ์ N/A

PATIENT IN: 12:47:55
OPERATION TIME : 12:47:55 - 13:16:13 (28 Minutes)
WITHDRAWAL TIME :
INSERTION TIME :
PLACE :
ENDOSCOPE USED : medica SN 00000 [medica]
BRIEF HISTORY : FIT test positive
INDICATION : CRC screening
ANESTHESIA : N/A
MEDICATION : N/A
PRE-DIAGNOSTIC :
BOWEL PREPARATION : Good
TECHNIQUE : None
FINDINGS:

Anal canal:	Normal
Rectum:	Normal
Sigmoid Colon:	Normal
Descending Colon:	Normal
Splenic flexure:	Normal
Transverse Colon:	Normal
Hepatic flexure:	Normal
Ascending Colon:	Normal
Appendiceal Orifice:	Normal
Cecum:	Inverted appendix orifice
Terminal ileum:	Normal

POST-DIAGNOSTIC

Normal Colonoscopy

Inverted appendix orifice at cecum

PROCEDURE

4523 Colonoscopy

COMPLICATION : No Immediate Complication

ESTIMATED BLOOD LOSS : N/A

BLOOD TRANSFUSION : N/A

PLAN : N/A



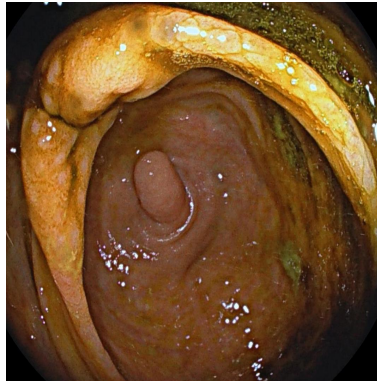

[1]Appendiceal Orifice



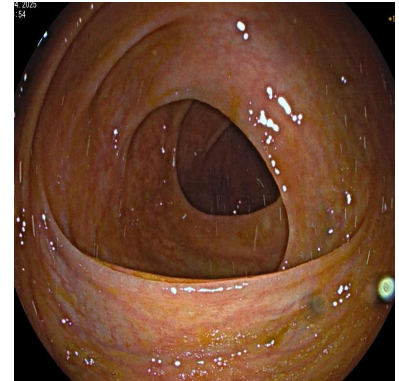

[2]Ascending Colon



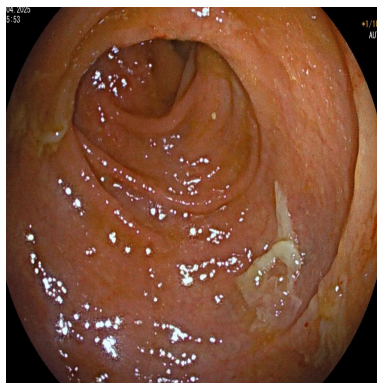

[3]Hepatic flexure



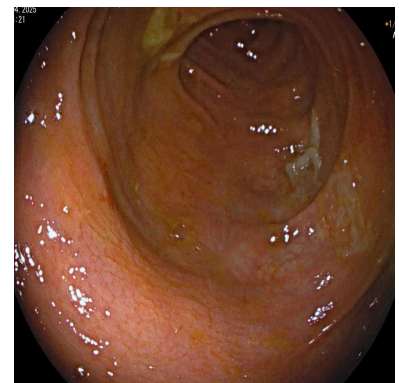

[4]Transverse Colon



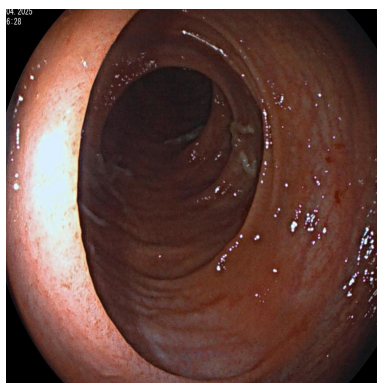

[5]Descending Colon



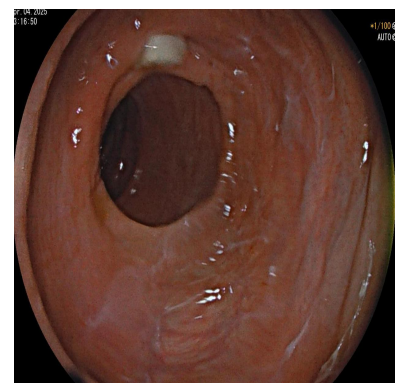

[6]Sigmoid Colon



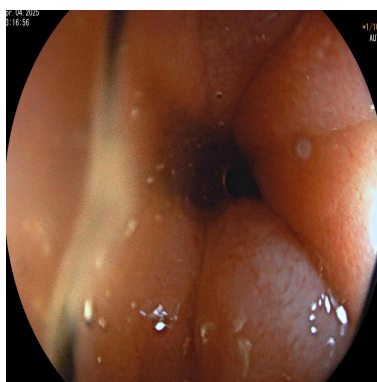

[7]Anal canal

Signature _____ นพ.พงศ์พัฒน์ อมรรัตนพงษ์

Reported by EndoCAPTURE