



โรงพยาบาลมະเร็งชลบุรี
หมู่ที่ 2 300 ตำบล เสนิด
อำเภอเมืองชลบุรี ชลบุรี 20000

HN : 2063-68

Name : นางสาวสนใจ พรพัฒนานิคม
Age : 01-01-1973 (52 ปี)
Operation Date : 04-04-2568 12:30:12
Treatment Coverage :

AN :
Gender: Female
Location :

โครงการคัดกรองมะเร็งลำไส้
(Colonoscopy Screening)
Screening Report (Colonoscopy)

ENDOSCOPIST

นพ.ชัยยุทธ สิงห์นิม

ASSISTANTS

N/A

ATTENDENT

PATIENT IN: 12:30:12
OPERATION TIME : 12:30:12 - 12:51:03 (20 Minutes)
WITHDRAWAL TIME :
INSERTION TIME :
PLACE :
ENDSCOPE USED : medica SN 00000 [medica]
BRIEF HISTORY : CRC screening
INDICATION : CRC screening
ANESTHESIA : IV sedation
MEDICATION : N/A
PRE-DIAGNOSTIC : CRC screening
BOWEL PREPARATION : Excellent
TECHNIQUE : Water Infusion
FINDINGS:

Anal canal:	Normal
Rectum:	Normal
Sigmoid Colon:	Normal
Descending Colon:	Normal
Splenic flexure:	Normal
Transverse Colon:	Normal
Hepatic flexure:	Normal
Ascending Colon:	Normal
Appendiceal Orifice:	Normal
Cecum:	Normal
Terminal ileum:	Normal

POST-DIAGNOSTIC

Normal Colonoscopy

PROCEDURE

4523 Colonoscopy

SPECIMEN : - Bottle

COMPLICATION : No Immediate Complication

ESTIMATED BLOOD LOSS : - ml.

BLOOD TRANSFUSION : - ml.

PLAN : N/A



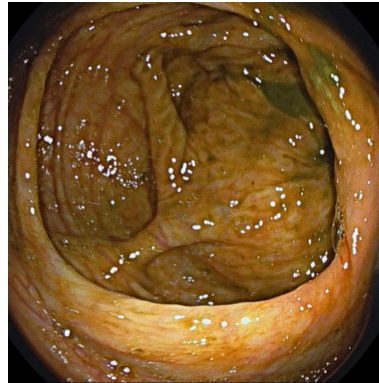

[1]Cecum



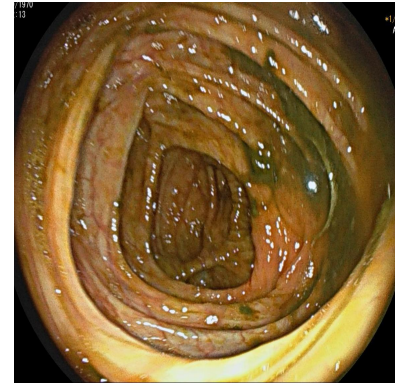

[2]Ascending Colon



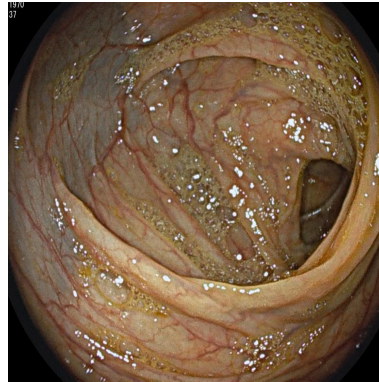

[3]Hepatic flexure



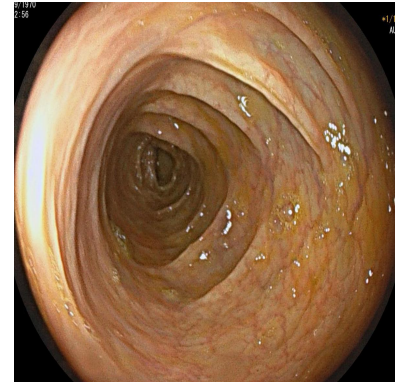

[4]Transverse Colon



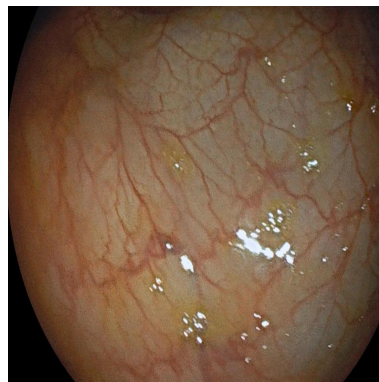

[5]Splenic flexure



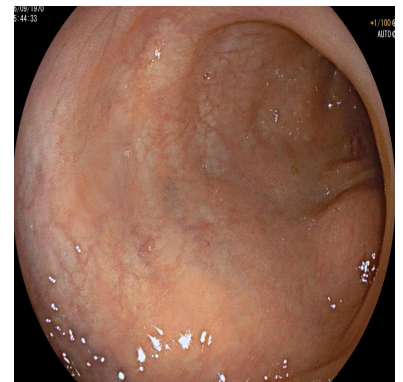

[6]Descending Colon



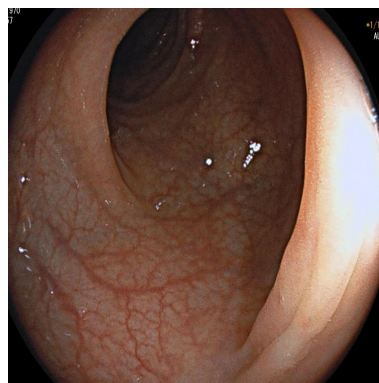

[7]Sigmoid Colon



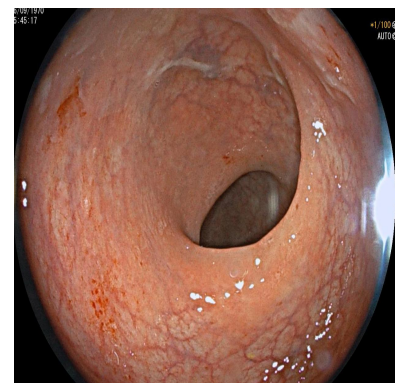

[8]Rectum

Signature _____ นพ.ชัยยุทธ สิงห์นิม

Reported by EndoCAPTURE