



โรงพยาบาลมะเร็งชลบุรี  
หมู่ที่ 2 300 ตำบล เสม็ด  
อำเภอเมืองชลบุรี ชลบุรี 20000

HN : 2066-68

Name : นายสมพงษ์ สุรินทร์

Age : 01-01-1961 ( 64 ปี )

Operation Date : 04-04-2568 14:11:40

Treatment Coverage :

AN :

Gender: Male

Location :

โครงการคัดกรองมะเร็งลำไส้

(Colonoscopy Screening)

Screening Report (Colonoscopy)

#### ENDOSCOPIST

#### ASSISTANTS

#### ATTENDENT

นพ.พงศ์พัฒน์ อมรวัฒน์พงษ์ N/A

PATIENT IN: 14:11:40

OPERATION TIME : 14:11:40 - 14:33:56 ( 22 Minutes )

WITHDRAWAL TIME :

INSERTION TIME :

PLACE :

ENDOSCOPE USED : medica SN 00000 [medica]

BRIEF HISTORY : FIT test positive

INDICATION : CRC screening

ANESTHESIA : N/A

MEDICATION : N/A

PRE-DIAGNOSTIC :

BOWEL PREPARATION : Good

TECHNIQUE : None

#### FINDINGS:

Anal canal:

Normal

Rectum:

Normal

Sigmoid Colon:

Normal

Descending Colon:

Normal

Splenic flexure:

Normal

Transverse Colon:

Normal

Hepatic flexure:

Normal

Ascending Colon:

Normal

Appendiceal Orifice:

Normal

Cecum:

Normal

Terminal ileum:

Normal

#### POST-DIAGNOSTIC

Normal Colonoscopy

#### PROCEDURE

4523 Colonoscopy

COMPLICATION : No Immediate Complication

ESTIMATED BLOOD LOSS : N/A

BLOOD TRANSFUSION : N/A

PLAN : N/A



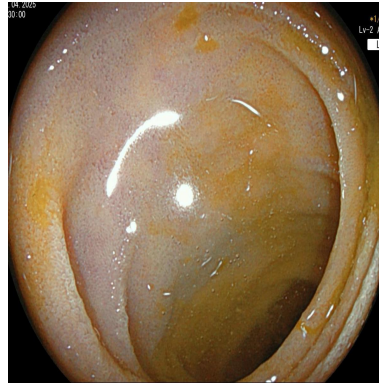

[1]Terminal ileum



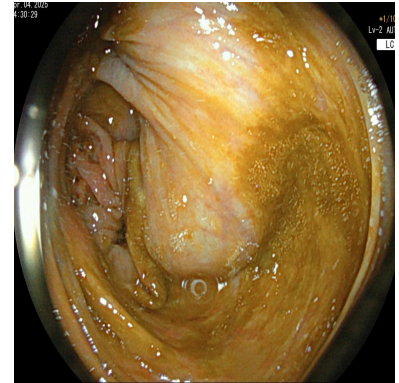

[2]Cecum



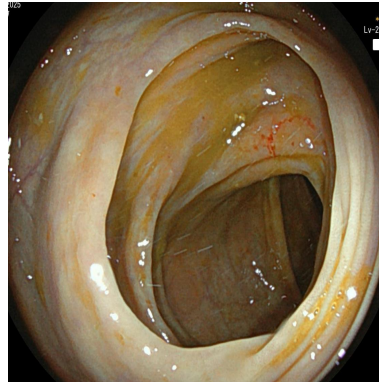

[3]Ascending Colon



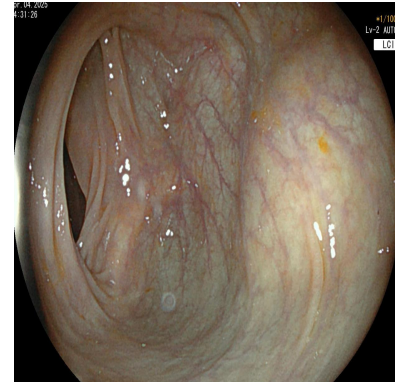

[4]Hepatic flexure



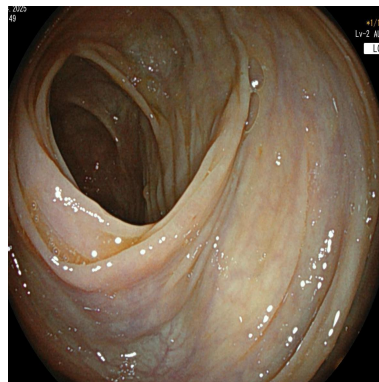

[5]Transverse Colon



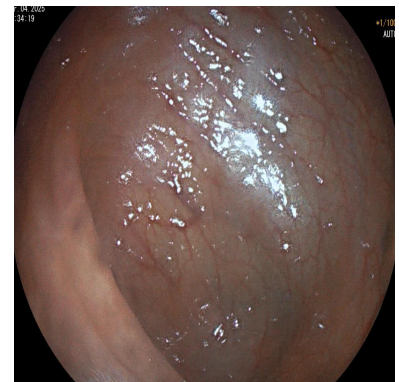

[6]Splenic flexure



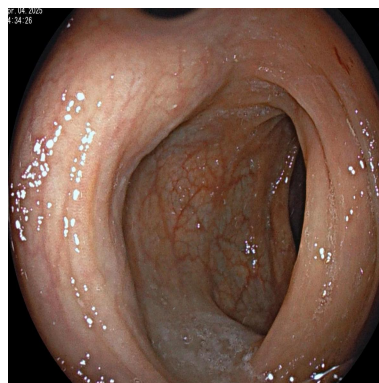

[7]Sigmoid Colon

Signature \_\_\_\_\_ นพ.พงศ์พัฒน์ อมรวัฒน์พงษ์

Reported by EndoCAPTURE