



โรงพยาบาลมะเร็งชลบุรี  
หมู่ที่ 2 300 ตำบล เสม็ด  
อำเภอเมืองชลบุรี ชลบุรี 20000

HN : 2100-68

Name : นายชาติ รุ่งเรือง  
Age : 01-01-1965 ( 60 ปี )

Operation Date : 04-04-2568 12:22:38

Treatment Coverage :

AN :

Gender: Male

Location :

โครงการคัดกรองมะเร็งลำไส้  
(Colonoscopy Screening)

Screening Report (Colonoscopy)

#### ENDOSCOPIST

#### ASSISTANTS

#### ATTENDENT

พญ.กนกวรรณ เจริญงามวงศ์วาน N/A

PATIENT IN: 12:22:38

OPERATION TIME : 12:22:38 - 12:38:29 ( 15 Minutes )

WITHDRAWAL TIME :

INSERTION TIME :

PLACE :

ENDOSCOPE USED : medica SN 00000 [medica]

BRIEF HISTORY :

INDICATION : CRC screening  
Fit Positive

ANESTHESIA : IV sedation

MEDICATION : N/A

PRE-DIAGNOSTIC : Colorectal cancer screening

BOWEL PREPARATION : Fair

TECHNIQUE : None

FINDINGS:

|                      |                     |
|----------------------|---------------------|
| Anal canal:          | Internal hemorrhoid |
| Rectum:              | Normal              |
| Sigmoid Colon:       | Normal              |
| Descending Colon:    | Normal              |
| Splenic flexure:     | Normal              |
| Transverse Colon:    | Normal              |
| Hepatic flexure:     | Normal              |
| Ascending Colon:     | Normal              |
| Appendiceal Orifice: | Normal              |
| Cecum:               | Normal              |

POST-DIAGNOSTIC

I842 Internal hemorrhoids without complication

PROCEDURE

4523 Colonoscopy

SPECIMEN : - Bottle

COMPLICATION : No Immediate Complication

ESTIMATED BLOOD LOSS : - ml.

BLOOD TRANSFUSION : - ml.

PLAN : N/A



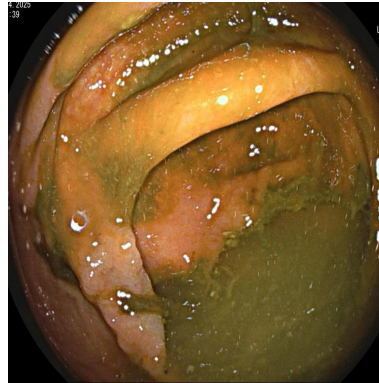

[1]Cecum



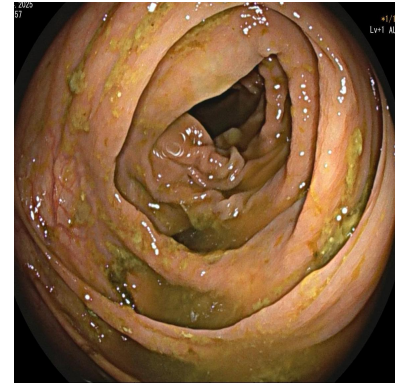

[2]Ascending Colon



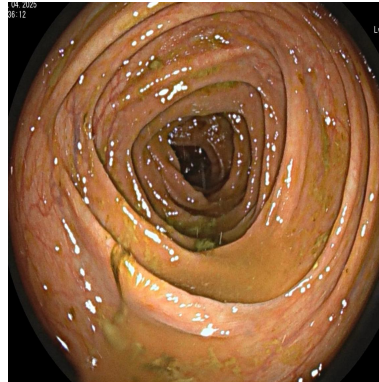

[3]Transverse Colon



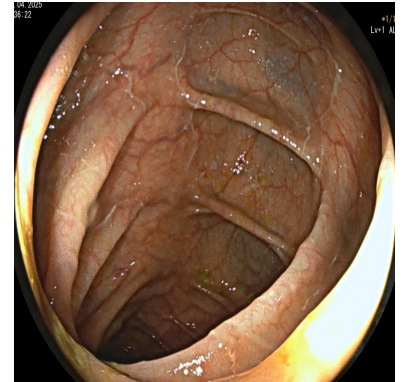

[4]Splenic flexure



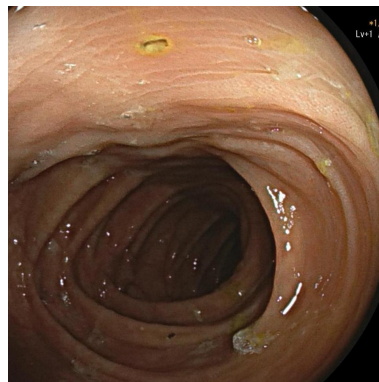

[5]Descending Colon



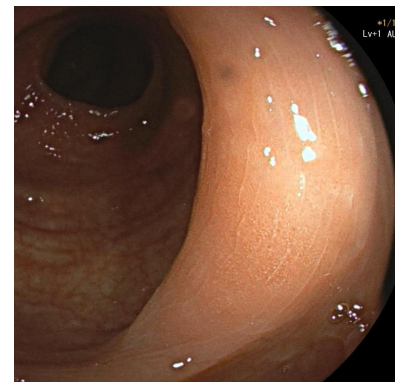

[6]Sigmoid Colon



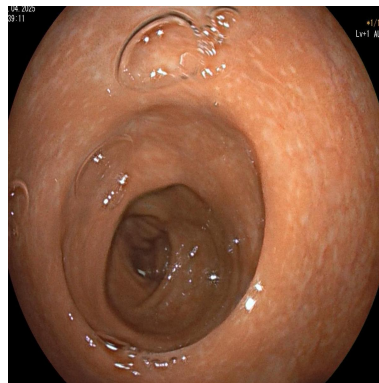

[7]Rectum



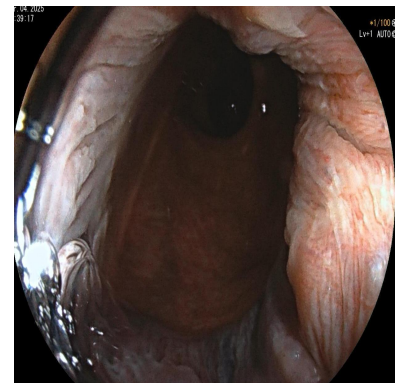

[8]Anal canal

Signature \_\_\_\_\_ พญ.กนกวรรณ เจริญงามวงศ์วาน

Reported by EndoCAPTURE