โรงพยาบาลมะเร็งชลบุรี

หมู่ที่ 2 300 ตำบล เสม็ด
อำเภอเมืองชลบุรี ชลบุรี 20000

HN : 2244-68

Name : นางสมศรี สุภากร
Age : 01-01-1965 ( 60 ปี )
Operation Date : 04-04-2568 09:00:37
Treatment Coverage :

AN :

Gender: Female
Location :

โครงการคัดกรองมะเร็งลำไส้
(Colonoscopy Screening)
Screening Report (Colonoscopy)

**ENDOSCOPIST**
พญ.ธิดารัตน์ สุขสีดา

**ASSISTANTS**
N/A

**ATTENDENT**

**PATIENT IN:** 09:00:37
**OPERATION TIME :** 09:00:37 - 09:52:51 ( 52 Minutes )
**WITHDRAWAL TIME :**
**INSERTION TIME :**
**PLACE :**
**ENDOSCOPE USED :** medica SN 00000 [medica]
**BRIEF HISTORY :**
**INDICATION :** CRC screening
Fit Positive
**ANESTHESIA :** IV sedation
**MEDICATION :** N/A
**PRE-DIAGNOSTIC :** None Pre-Diagnosis
**BOWEL PREPARATION :** Good
**TECHNIQUE :** None
**FINDINGS:**

| | |
|---|---|
| Anal canal: | Normal |
| Rectum: | polyp 2 cm at 10 cm from AV, polypectomy done |
| Sigmoid Colon: | Normal |
| Descending Colon: | Normal |
| Splenic flexure: | Normal |
| Transverse Colon: | Normal |
| Hepatic flexure: | Normal |
| Ascending Colon: | Normal |
| Appendiceal Orifice: | Normal |
| Cecum: | Normal |
| Terminal ileum: | Normal |

**POST-DIAGNOSTIC**
K621 Rectal polyp
**PROCEDURE**
4523 Colonoscopy
4542 Polypectomy

**COMPLICATION :** None Complication
**ESTIMATED BLOOD LOSS :** N/A
**BLOOD TRANSFUSION :** N/A
**PLAN :** N/A

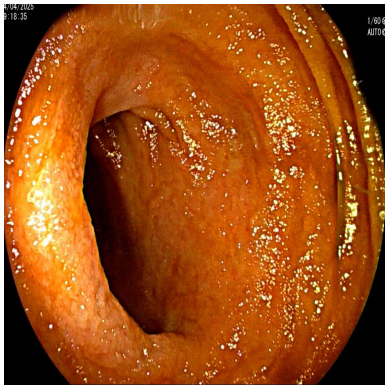
[1]

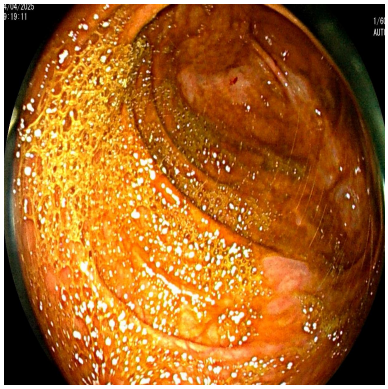
[2]

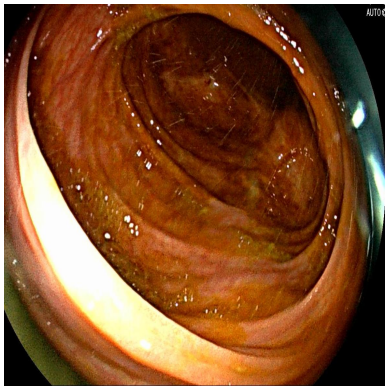
[3]

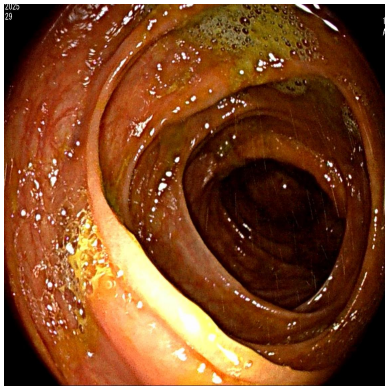
[4]

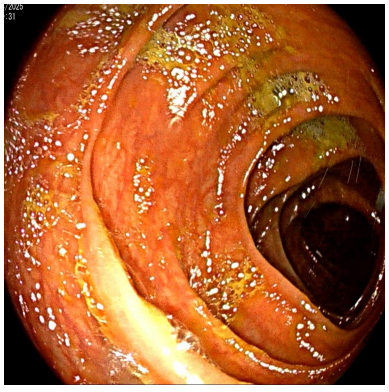
[5]

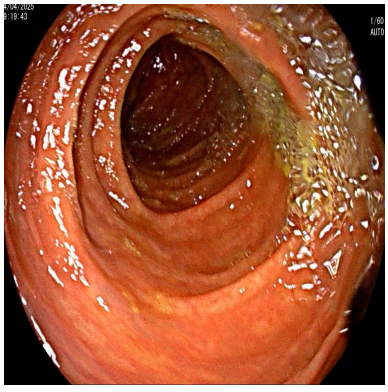
[6]

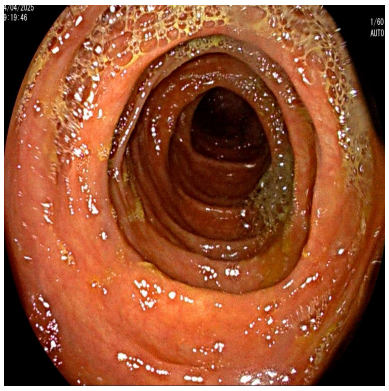
[7]

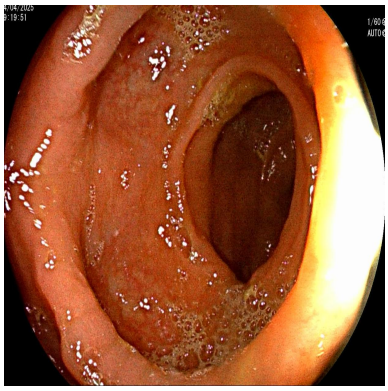
[8]

**Signature**_____ พญ.ธิดารัตน์ สุขสีดา

**Reported by EndoCAPTURE**

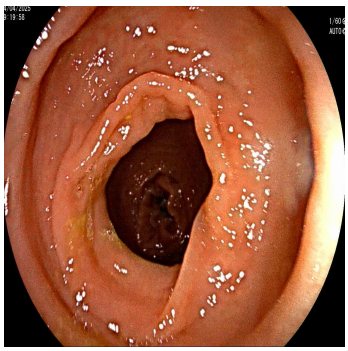

[9]

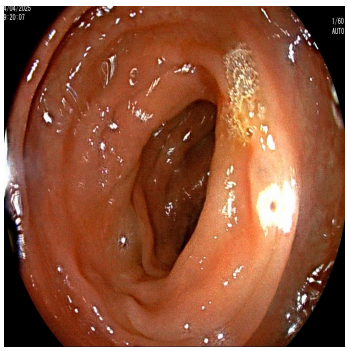

[10]

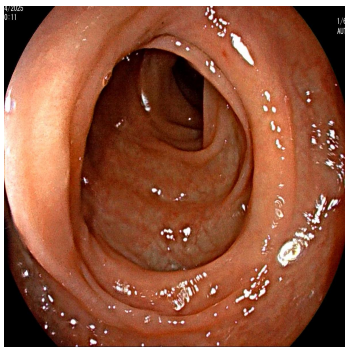

[11]

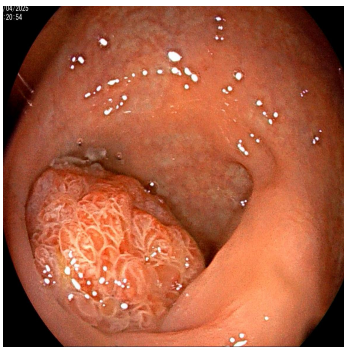

[12]

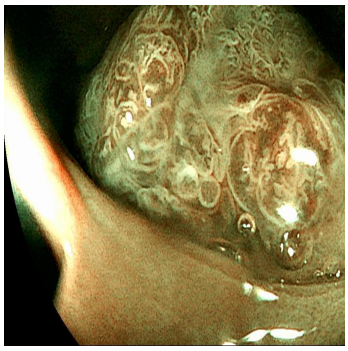

[13]

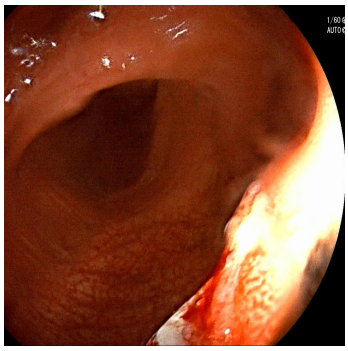

[14]

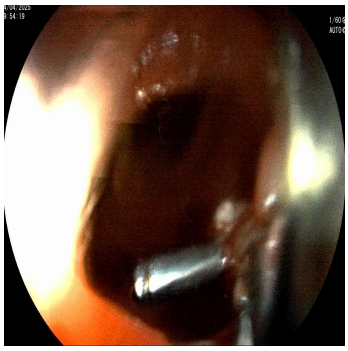

[15]

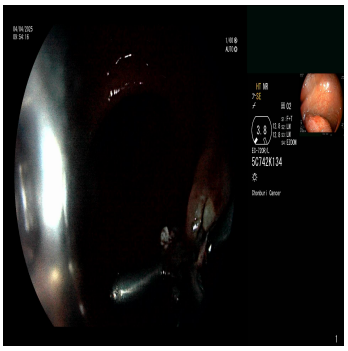

[16]