



โรงพยาบาลมหาราชนครเชียงใหม่
หมู่ที่ 2 300 ตำบล สเมิด
อำเภอเมืองชลบุรี ชลบุรี 20000

HN : 2799-65

Name : นายวิสาร แก้วขาว
Age : 01-01-1954 (71 ปี)

Operation Date : 03-04-2568 10:19:48

Treatment Coverage :

AN :

Gender: Male

Location :

โครงการคัดกรองมะเร็งลำไส้

(Colonoscopy Screening)

Screening Report (Colonoscopy)

ENDOSCOPIST

พว.ชัยยุทธ สิงห์นิยม

ASSISTANTS

N/A

ATTENDENT

PATIENT IN: 10:19:48

OPERATION TIME : 10:19:48 - 10:43:40 (23 Minutes)

WITHDRAWAL TIME :

INSERTION TIME :

PLACE :

ENDOSCOPE USED : medica SN 00000 [medica]

BRIEF HISTORY : CRC screening

INDICATION : CRC screening

ANESTHESIA : IV sedation

MEDICATION : N/A

PRE-DIAGNOSTIC : None

BOWEL PREPARATION : Excellent

TECHNIQUE : Water Infusion

FINDINGS:

Anal canal:

Normal

Rectum:

Normal

Sigmoid Colon:

Pedunculated polyp size
1.5 cm --> polypectomy
with hemoclip

Descending Colon:

Normal

Splenic flexure:

Normal

Transverse Colon:

Normal

Hepatic flexure:

Normal

Ascending Colon:

Normal

Appendiceal Orifice:

Normal

Cecum:

Normal

Terminal ileum:

Normal

POST-DIAGNOSTIC

Colonic polyp at sigmoid colon

PROCEDURE

4523 Colonoscopy

4542 Polypectomy

Hemoclip 1 pcs.

SPECIMEN : pedunculated polyp at sigmoid colon
Bottle

COMPLICATION : No Immediate Complication

ESTIMATED BLOOD LOSS : - ml.

BLOOD TRANSFUSION : - ml.

PLAN : N/A



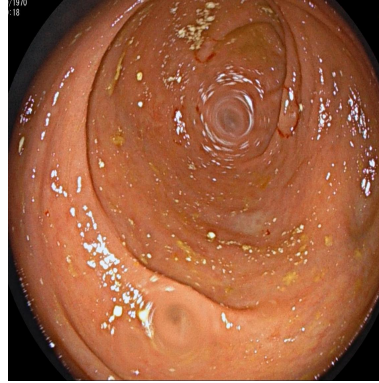

[1]Cecum



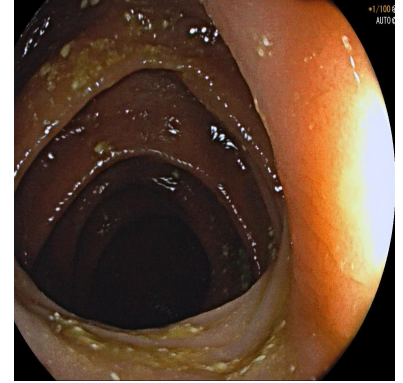

[2]Ascending Colon



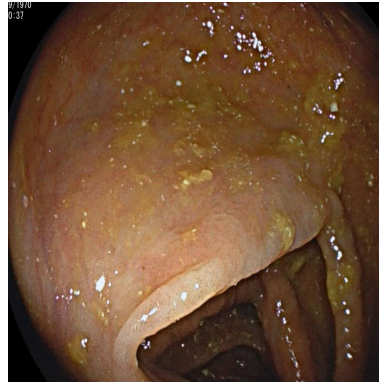

[3]Hepatic flexure



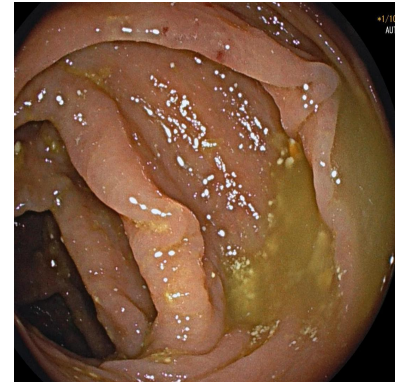

[4]Transverse Colon



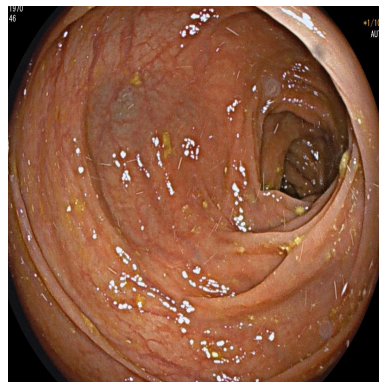

[5]Splenic flexure



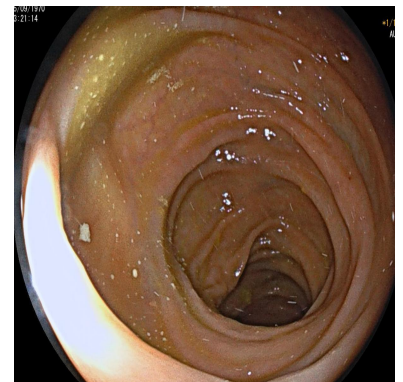

[6]Descending Colon



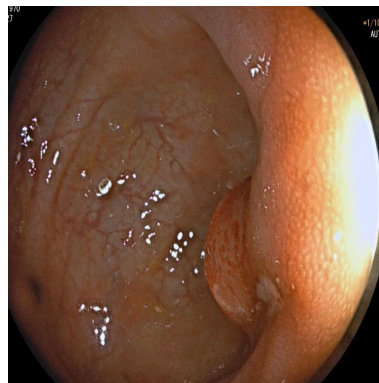

[7]Sigmoid Colon



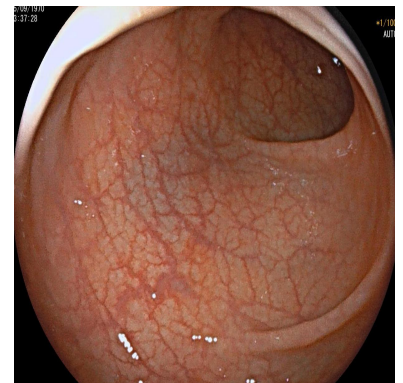

[8]Rectum

Signature _____ พว.ชัยยุทธ สิงห์นิยม

Reported by EndoCAPTURE