



โรงพยาบาลมะเร็งชลบุรี
หมู่ที่ 2 300 ตำบล เสม็ด
อำเภอเมืองชลบุรี ชลบุรี 20000

HN : 3388-50

Name : นายสอน แต่วันทอว

Age : 01-01-1946 (79 ปี)

Operation Date : 04-04-2568 10:54:53

Treatment Coverage :

AN :

Gender: Male

Location :

โครงการคัดกรองมะเร็งลำไส้

(Colonoscopy Screening)

Screening Report (Colonoscopy)

ENDOSCOPIST

ASSISTANTS

ATTENDENT

พญ.กนกวรรณ เจริญงามวงศ์วาน N/A

PATIENT IN: 10:54:53

OPERATION TIME : 10:54:53 - 11:24:16 (29 Minutes)

WITHDRAWAL TIME :

INSERTION TIME :

PLACE :

ENDOSCOPE USED : medica SN 00000 [medica]

BRIEF HISTORY :

INDICATION : CRC screening

Fit Positive

ANESTHESIA : IV sedation

MEDICATION : N/A

PRE-DIAGNOSTIC : Colorectal cancer screening

BOWEL PREPARATION : Good

TECHNIQUE : None

FINDINGS:

Anal canal: Normal

Rectum: Normal

Sigmoid Colon: Normal

Descending Colon: Sessile polyp 3 mm at descending colon (NICE 1) > Polypectomy with hemoclip * 2 > tissue patho

Splenic flexure: Normal

Transverse Colon: Normal

Hepatic flexure: Normal

Ascending Colon: Sessile polyp 2 mm at transverse colon (NICE1) > Polypectomy > Tissue loss

Appendiceal Orifice: Normal

Cecum: Normal

POST-DIAGNOSTIC

K635 Colonic polyp

PROCEDURE

4523 Colonoscopy

4542 Polypectomy

Hemoclip 3 pcs.

SPECIMEN : Sessile polyp 3 mm at descending colon Bottle

COMPLICATION : No Immediate Complication

ESTIMATED BLOOD LOSS : N/A

BLOOD TRANSFUSION : N/A

PLAN : N/A



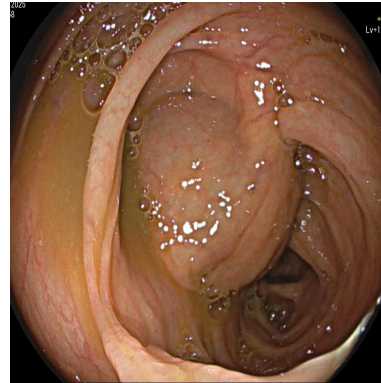

[1]Cecum



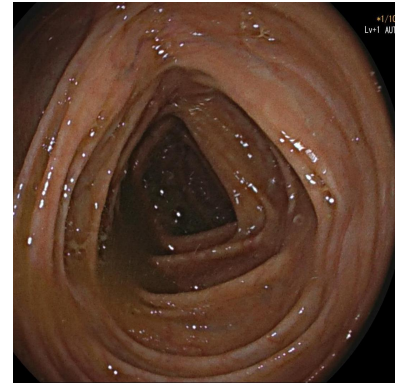

[2]Ascending Colon



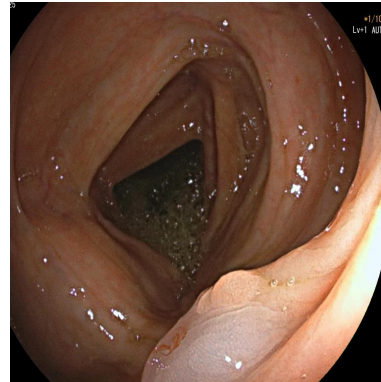

[3]Transverse Colon
Sessile polyp 2 mm at transverse colon (NICE1)



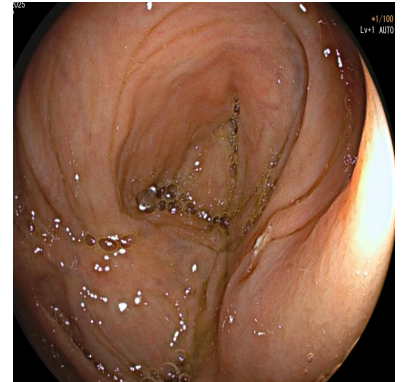

[4]Transverse Colon
S/P polypectomy



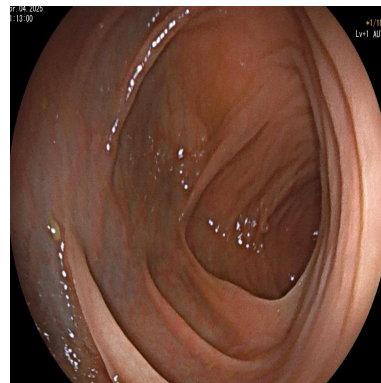

[5]Splenic flexure



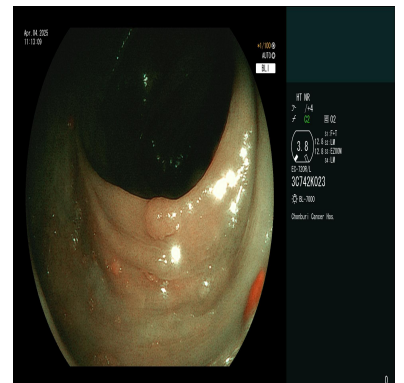

[6]Descending Colon
Sessile polyp 3 mm at descending colon



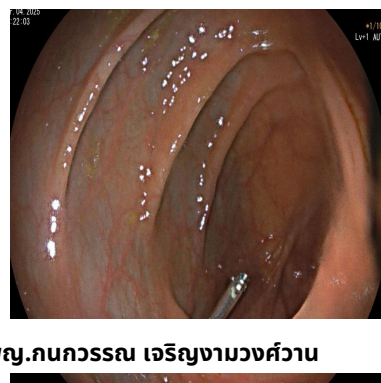

[7]S/P polypectomy with hemoclip



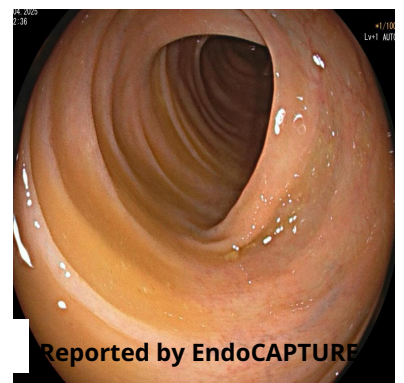

[8]Descending Colon

Signature _____ พญ.กนกวรรณ เจริญงามวงศ์วาน

Reported by EndoCAPTURE



โรงพยาบาลมะเร็ิงชลบุรี
หมู่ที่ 2 300 ตำบล เสม็ด
อำเภอเมืองชลบุรี ชลบุรี 20000

HN : 3388-50

Name : นายสอน แตบ้วนฮวด

Age : 01-01-1946 (79 ปี)

Operation Date : 04-04-2568 10:54:53

Treatment Coverage :

AN :

Gender: Male

Location :

โครงการคัดกรองมะเร็ิงลำไส้

(Colonoscopy Screening)

Screening Report (Colonoscopy)



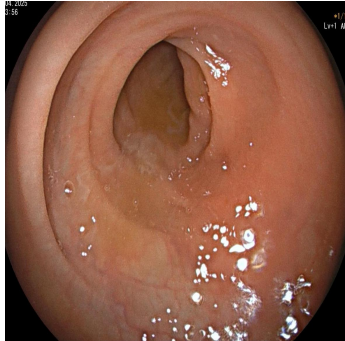

[9] Sigmoid Colon



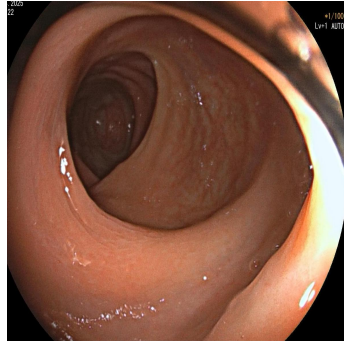

[10] Rectum