



โรงพยาบาลมะเร็ิงชลบุรี  
หมู่ที่ 2 300 ตำบล เสน็ด  
อำเภอเมืองชลบุรี ชลบุรี 20000

โครงการคัดกรองมะเร็ิงลำไส้  
(Colonoscopy Screening)

Screening Report (Colonoscopy)

HN : 4002-51

Name : นางสาวสาคร พรพจน์รณาศ

Age : 01-01-1968 ( 57 ปี )

Operation Date : 04-04-2568 08:33:23

Treatment Coverage :

AN :

Gender: Female

Location :

#### ENDOSCOPIST

พญ.ธิดารัตน์ สุขสีดา

#### ASSISTANTS

N/A

#### ATTENDENT

PATIENT IN: 08:33:23

OPERATION TIME : 08:33:23 - 08:53:30 ( 20 Minutes )

WITHDRAWAL TIME :

INSERTION TIME :

PLACE :

ENDOSCOPE USED : medica SN 00000 [medica]

BRIEF HISTORY :

INDICATION : CRC screening

ANESTHESIA : IV sedation

MEDICATION : N/A

PRE-DIAGNOSTIC : None Pre-Diagnosis

BOWEL PREPARATION : Good

TECHNIQUE : None

FINDINGS:

Anal canal:

Normal

Rectum:

Normal

Sigmoid Colon:

small polyp 0.5 cm at 50 cm from AV, polypectomy done

Descending Colon:

Normal

Splenic flexure:

Normal

Transverse Colon:

Normal

Hepatic flexure:

Normal

Ascending Colon:

Normal

Appendiceal Orifice:

Normal

Cecum:

Normal

Terminal ileum:

Normal

POST-DIAGNOSTIC

K635 Colonic polyp

PROCEDURE

4523 Colonoscopy

4542 Polypectomy

COMPLICATION : None Complication

ESTIMATED BLOOD LOSS : N/A

BLOOD TRANSFUSION : N/A

PLAN : N/A



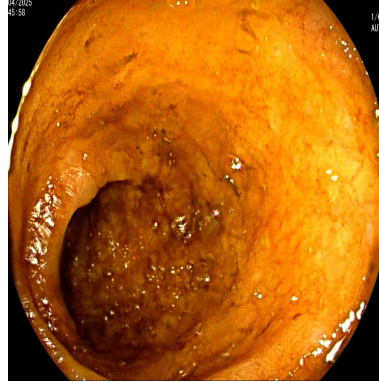

[1]



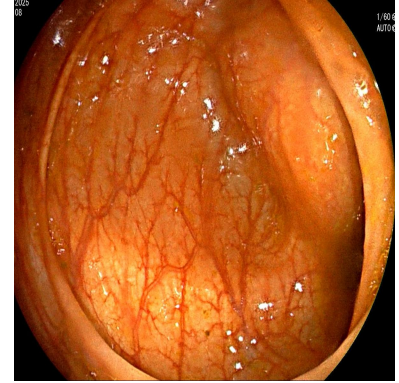

[2]



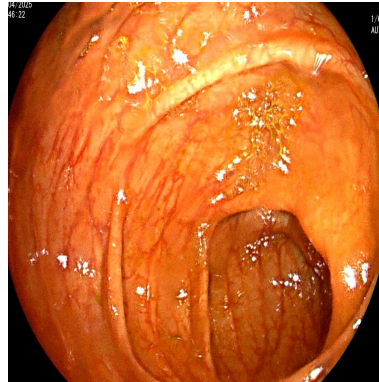

[3]



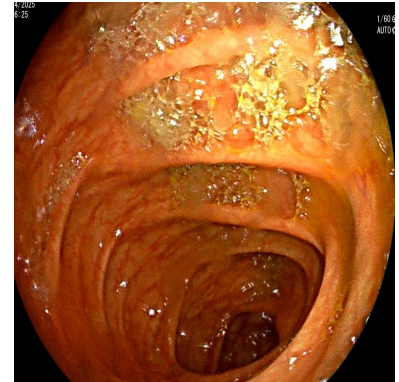

[4]



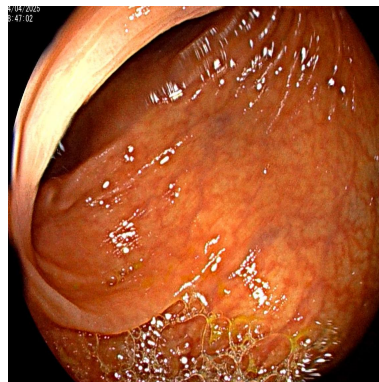

[5]



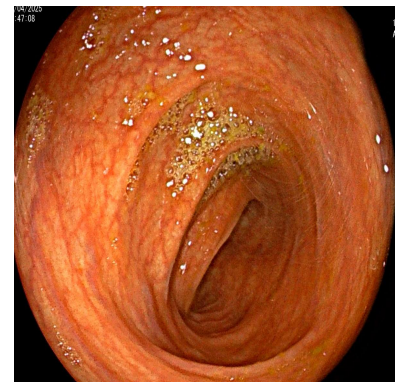

[6]



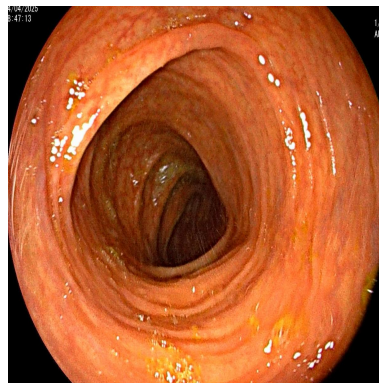

[7]



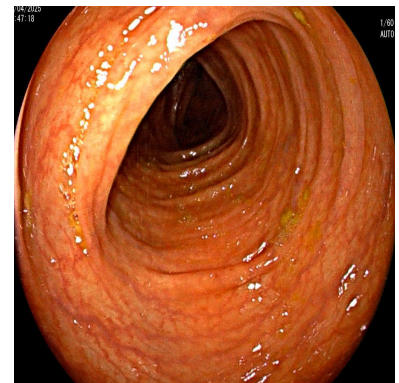

[8]

Signature \_\_\_\_\_ พญ.ธิดารัตน์ สุขสีดา

Reported by EndoCAPTURE



โรงพยาบาลมะเร็ิงชลบุรี  
หมู่ที่ 2 300 ตำบล เสน็ด  
อำเภอเมืองชลบุรี ชลบุรี 20000

โครงการคัดกรองมะเร็ิงลำไส้  
(Colonoscopy Screening)  
Screening Report (Colonoscopy)

HN : 4002-51

Name : นางสาวสาคร พรพจน์รณมาศ

Age : 01-01-1968 ( 57 ปี )

Operation Date : 04-04-2568 08:33:23

Treatment Coverage :

AN :

Gender: Female

Location :



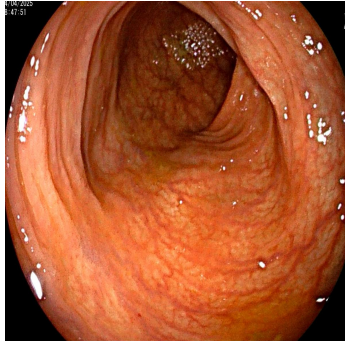

[9]



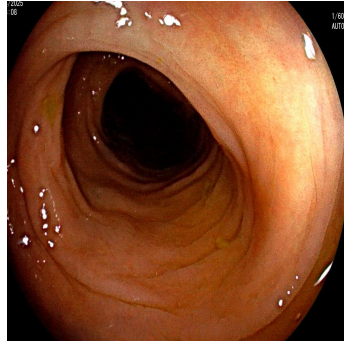

[10]



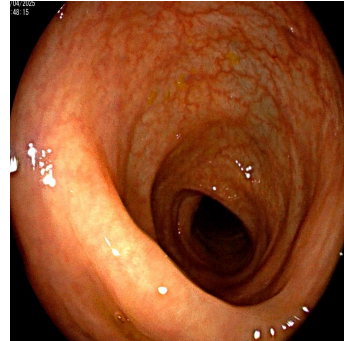

[11]



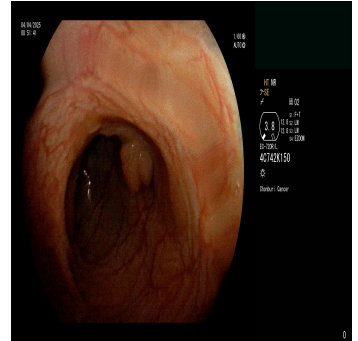

[12]



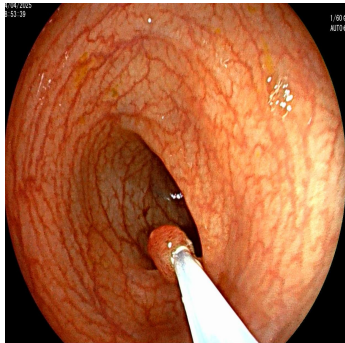

[13]



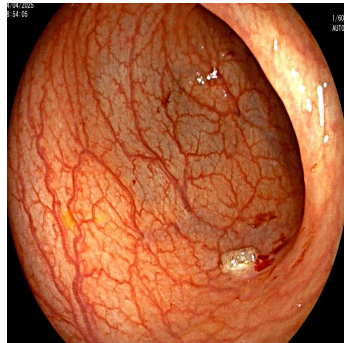

[14]



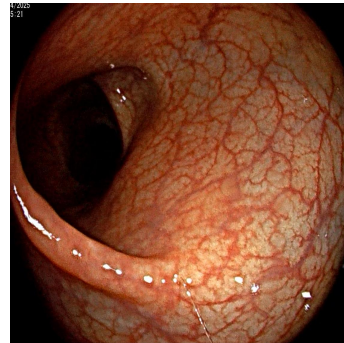

[15]

Signature \_\_\_\_\_ พญ.ธิดารัตน์ สุขสีดา

Reported by EndoCAPTURE