



โรงพยาบาลมหาราชนครเชียงใหม่
หมู่ที่ 2 300 ตำบล เสมัด
อำเภอเมืองชลบุรี ชลบุรี 20000

โครงการคัดกรองมะเร็งลำไส้
(Colonoscopy Screening)
Screening Report (Colonoscopy)

HN : TEST20250325
Name : นายtest test
Age : 01-01-1913 (12 ปี)
Operation Date : 25-03-2568 17:09:11
Treatment Coverage :

AN :
Gender: Male
Location :

ENDOSCOPIST
endocapture
ASSISTANTS
N/A

PATIENT IN: 17:09:11
OPERATION TIME : 17:09:11 - 17:11:36 (2 Minutes)
WITHDRAWAL TIME : - 17:11:36 (1031 Minutes)
INSERTION TIME : 17:09:11 - 00000000 (1029 Minutes)
PLACE :
ENDOSCOPE USED : medica SN 00000 [medica]
BRIEF HISTORY :
INDICATION :
ANESTHESIA : N/A
MEDICATION : N/A
BOWEL PREPARATION : None
TECHNIQUE : None
FINDINGS:

Anal canal:	Normal
Rectum:	Normal
Sigmoid Colon:	Normal
Descending Colon:	Normal
Splenic flexure:	Normal
Transverse Colon:	Normal
Hepatic flexure:	Normal
Ascending Colon:	Normal
Appendiceal Orifice:	Normal
Cecum:	Normal
Terminal ileum:	Normal

POST-DIAGNOSTIC
PROCEDURE
COMPLICATION : None Complication
ESTIMATED BLOOD LOSS : N/A
BLOOD TRANSFUSION : N/A
PLAN : N/A

ATTENDENT



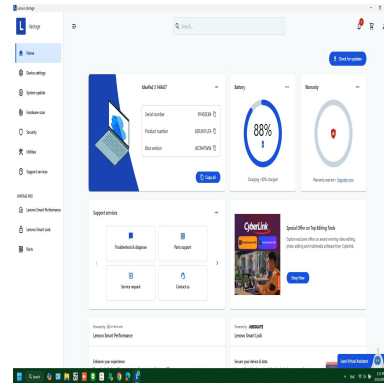

[1]



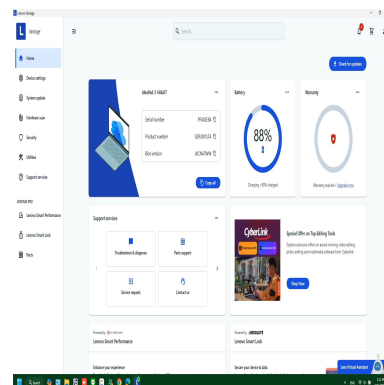

[3]



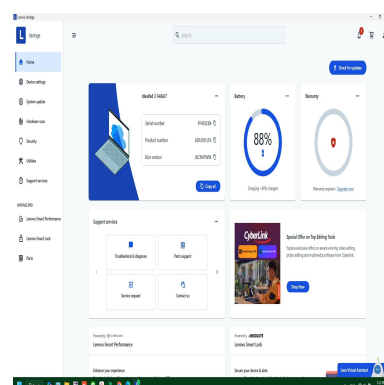

[5]



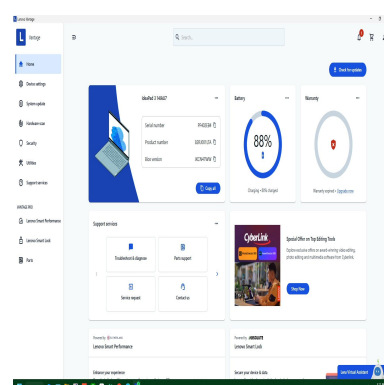

[7]



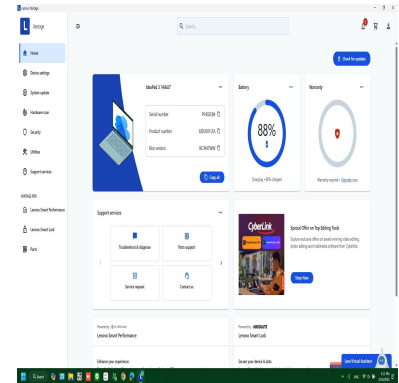

[2]



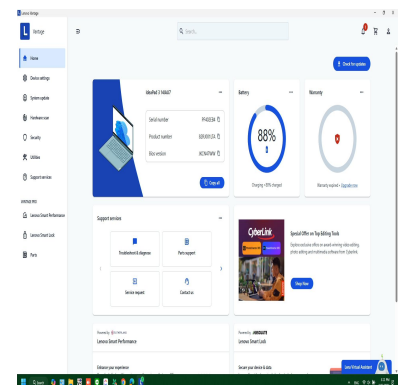

[4]



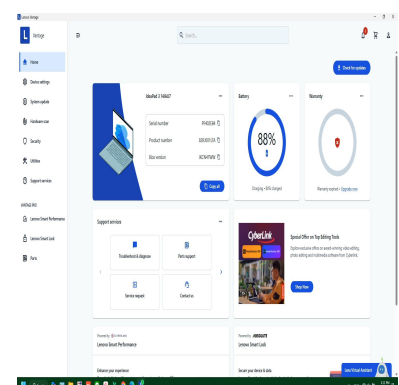

[6]



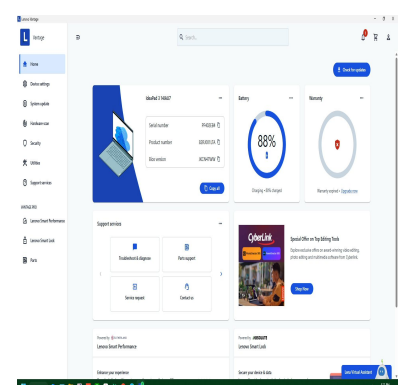

[8]

Signature_____endocapture

Reported by EndoCAPTURE



โรงพยาบาลมະเร็งชลบุรี
หมู่ที่ 2 300 ตำบล เสม็ด
อำเภอเมืองชลบุรี ชลบุรี 20000

HN : TEST20250325

Name : นายtest test
Age : 01-01-1913 (12 ปี)

Operation Date : 25-03-2568 17:09:11

Treatment Coverage :

AN :

Gender: Male
Location :

โครงการคัดกรองมะเร็งลำไส้
(Colonoscopy Screening)

Screening Report (Colonoscopy)



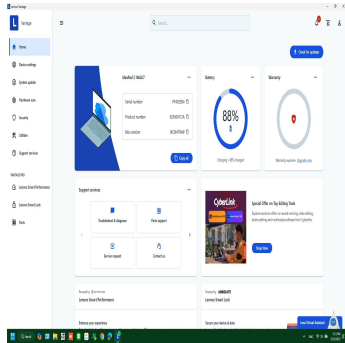

[9]



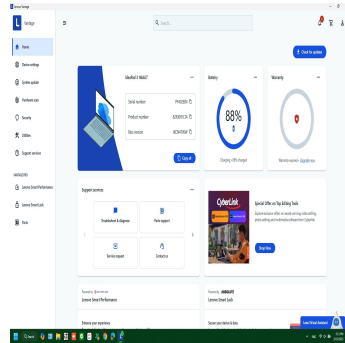

[10]



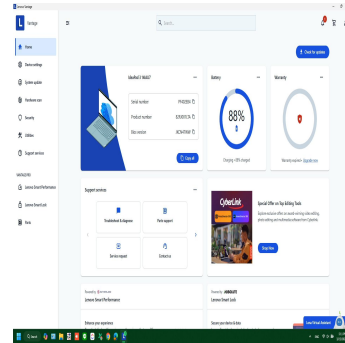

[11]



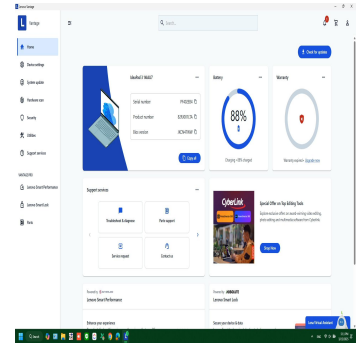

[12]



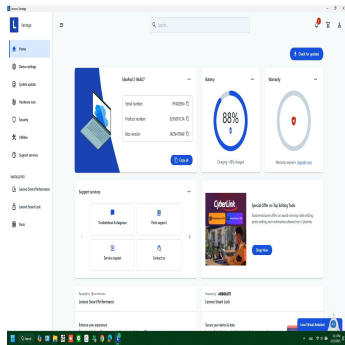

[13]



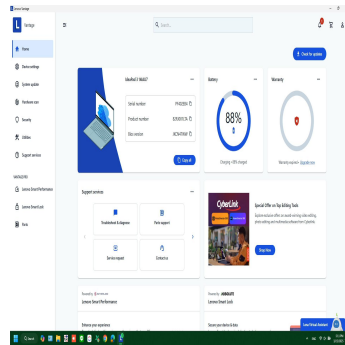

[14]

Signature_____endocapture

Reported by EndoCAPTURE