



โรงพยาบาลมะเร็งชลบุรี
หมู่ที่ 2 300 ตำบล เสม็ด
อำเภอเมืองชลบุรี ชลบุรี 20000

HN : TEST20250325

Name : นายtest test
Age : 01-01-1913 (12 ปี)

Operation Date : 25-03-2568 16:22:08

Treatment Coverage :

AN :

Gender: Male
Location :

โครงการคัดกรองมะเร็งลำไส้
(Colonoscopy Screening)

Screening Report (Colonoscopy)

ENDOSCOPIST

endocapture

ASSISTANTS

N/A

ATTENDENT

PATIENT IN: 16:22:08

OPERATION TIME : 16:22:08 - 00000000 (982 Minutes)

WITHDRAWAL TIME : - (0 Minutes)

INSERTION TIME : 16:22:08 - 00000000 (982 Minutes)

PLACE :

ENDOSCOPE USED : medica SN 00000 [medica]

BRIEF HISTORY :

INDICATION :

ANESTHESIA : N/A

MEDICATION : N/A

BOWEL PREPARATION : None

TECHNIQUE : None

FINDINGS:

Anal canal:

Rectum:

Sigmoid Colon:

Descending Colon:

Splenic flexure:

Transverse Colon:

Hepatic flexure:

Ascending Colon:

Appendiceal Orifice:

Cecum:

Terminal ileum:

POST-DIAGNOSTIC

PROCEDURE

COMPLICATION : None Complication

ESTIMATED BLOOD LOSS : N/A

BLOOD TRANSFUSION : N/A

PLAN : N/A

Normal
Normal
Normal
Normal
Normal
Normal
Normal
Normal
Normal
Normal
Normal



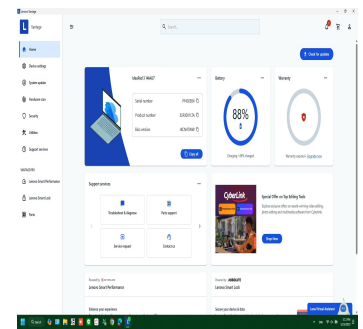

[1]



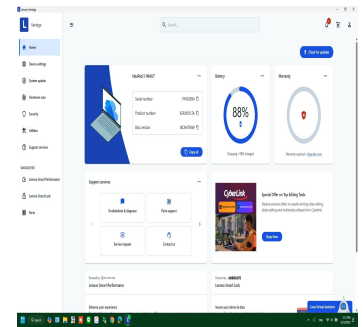

[2]



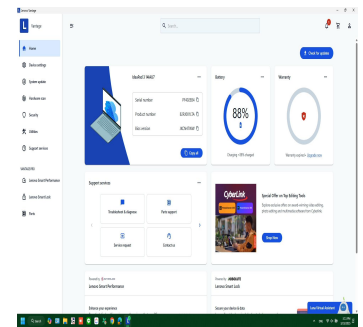

[3]

Signature_____endocapture

Reported by EndoCAPTURE



โรงพยาบาลมหาราชนครเชียงใหม่
หมู่ที่ 2 300 ตำบล เสด็จ
อำเภอเมืองชลบุรี ชลบุรี 20000

HN : TEST20250325

Name : นายtest test
Age : 01-01-1913 (12 ปี)

Operation Date : 25-03-2568 16:22:08

Treatment Coverage :

AN :

Gender: Male
Location :

โครงการคัดกรองมะเร็งลำไส้
(Colonoscopy Screening)
Screening Report (Colonoscopy)



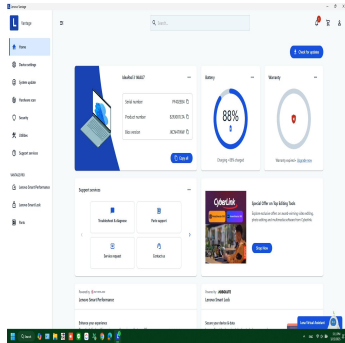

[5]



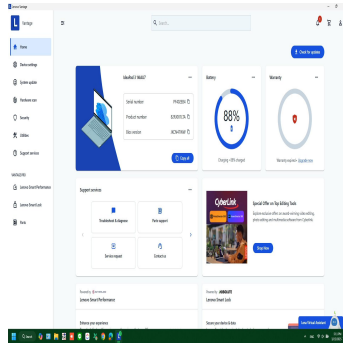

[6]



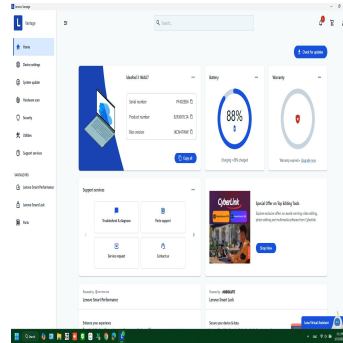

[7]



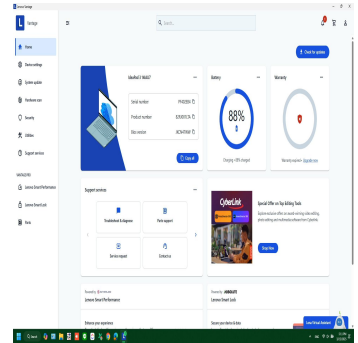

[8]



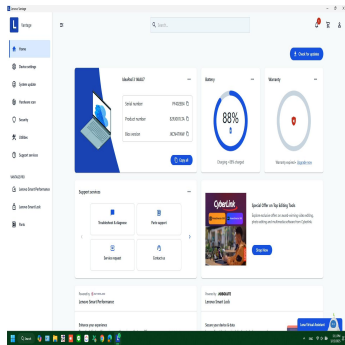

[9]



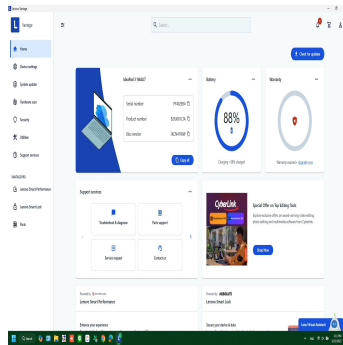

[10]



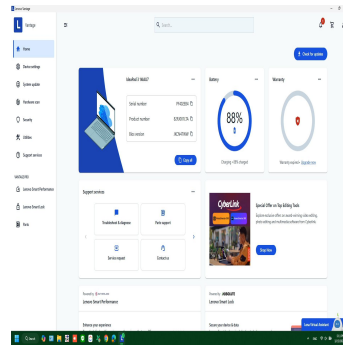

[11]



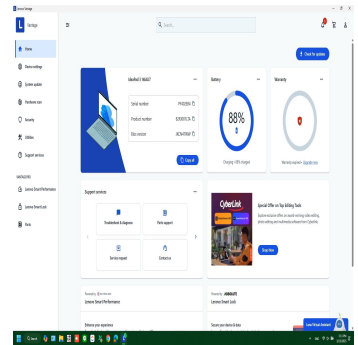

[12]



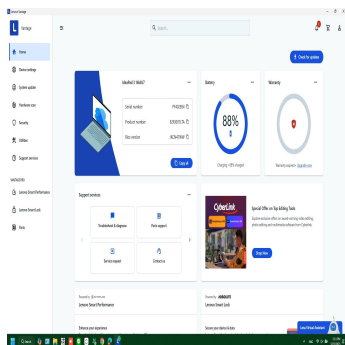

[13]



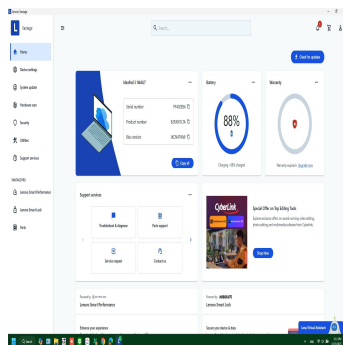

[14]



[15]

Signature_____endocapture

Reported by EndoCAPTURE