



โรงพยาบาลมะเร็งชลบุรี
หมู่ที่ 2 300 ตำบล เสมิต
อำเภอเมืองชลบุรี ชลบุรี 20000

HN : TEST20250325

Name : นายtest test
Age : 01-01-2013 (12 ปี)

Operation Date : 25-03-2568 16:22:08

Treatment Coverage :

AN :

Gender: Male
Location :

โครงการคัดกรองมะเร็งลำไส้
(Colonoscopy Screening)

Screening Report (Colonoscopy)

ENDOSCOPIST
endocapture

ASSISTANTS
N/A

ATTENDENT

PATIENT IN: 16:22:08
OPERATION TIME : 16:22:08 - 00000000 (982 Minutes)
WITHDRAWAL TIME : - (0 Minutes)
INSERTION TIME : 16:22:08 - 00000000 (982 Minutes)
PLACE :
ENDOSCOPE USED : medica SN 00000 [medica]
BRIEF HISTORY :
INDICATION :
ANESTHESIA : N/A
MEDICATION : N/A
BOWEL PREPARATION : None
TECHNIQUE : None
FINDINGS:

Anal canal:
Rectum:
Sigmoid Colon:
Descending Colon:
Splenic flexure:
Transverse Colon:
Hepatic flexure:
Ascending Colon:
Appendiceal Orifice:
Cecum:
Terminal ileum:

Normal
Normal
Normal
Normal
Normal
Normal
Normal
Normal
Normal
Normal
Normal

POST-DIAGNOSTIC
PROCEDURE

COMPLICATION : None Complication
ESTIMATED BLOOD LOSS : N/A
BLOOD TRANSFUSION : N/A
PLAN : N/A



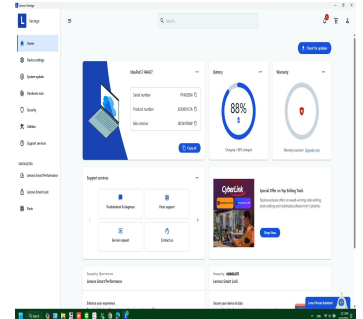

[1]



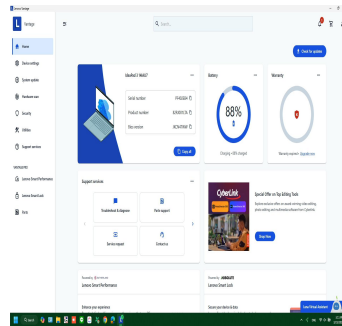

[2]



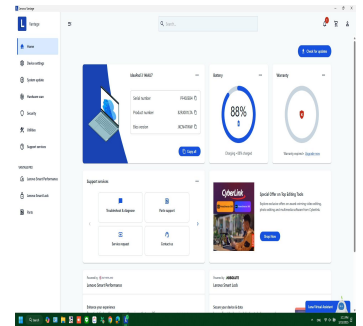

[3]



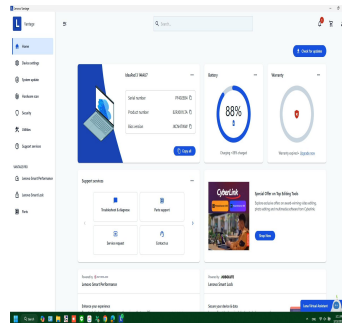

[4]



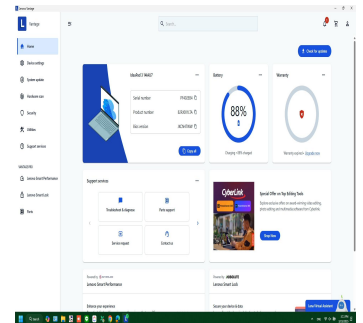

[5]



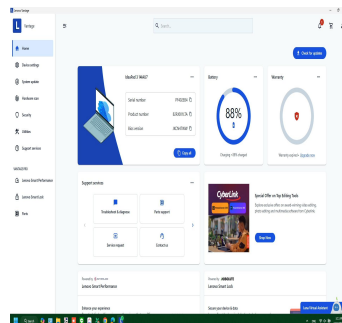

[6]



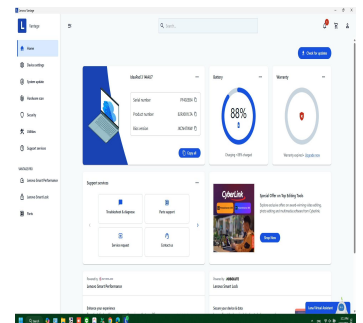

[7]

Signature_____endocapture

Reported by EndoCAPTURE



โรงพยาบาลเมธีชลบุรี
หมู่ที่ 2 300 ตำบล เสม็ด
อำเภอเมืองชลบุรี ชลบุรี 20000

HN : TEST20250325

Name : นายtest test
Age : 01-01-2013 (12 ปี)

Operation Date : 25-03-2568 16:22:08

Treatment Coverage :

AN :

Gender: Male
Location :

โครงการคัดกรองมะเร็งลำไส้
(Colonoscopy Screening)
Screening Report (Colonoscopy)



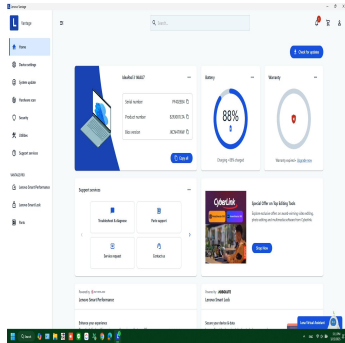

[8]



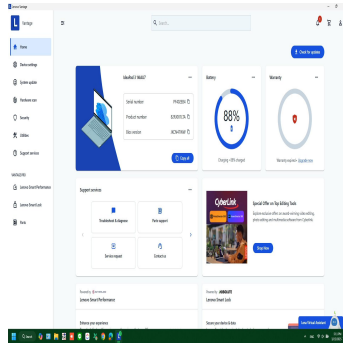

[9]



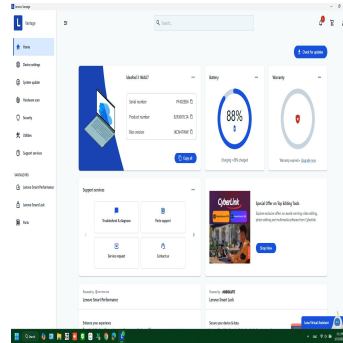

[10]



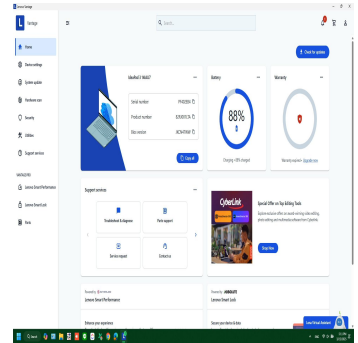

[11]



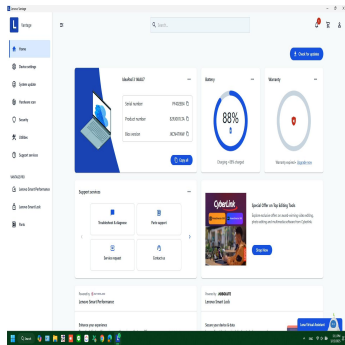

[12]



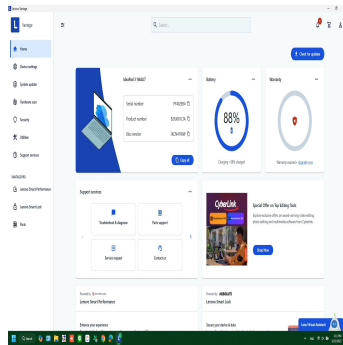

[13]



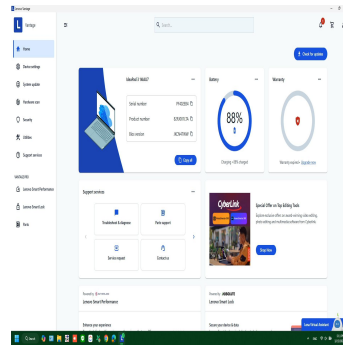

[14]



[15]

Signature_____endocapture

Reported by EndoCAPTURE