



โรงพยาบาลท่าวาง
259/6 ม.1 ต.ท่ายาง อ.ท่ายาง
จ.เพชรบุรี 76130

HN : 3333

Patient Name : นายtest test

Age : 57 ปี

Operation Date : 15-10-2566

AN :

Gender: Male

หน่วยส่องกล้องทางเดินอาหาร

Digestive Endoscopy Department

Digestive Endoscopy Report (EGD)

Treatment Coverage :

ENDOSCOPIST

พญ.วรมน เจริญศรีพงษ์ ว.17930

ASSISTANTS

N/A

ENDOSCOPY NURSE

N/A

ANES TEAM.

N/A

OPERATION TIME : -

PLACE : 4

ENDOSCOPE USED :

BRIEF HISTORY :Dyspnea for 2 days

INDICATION :

ANESTHESIA : N/A

MEDICATION : N/A

PRE-DIAGNOSTIC : Pulmonary TB

GASTRIC CONTENT : Clear

FINDINGS:

Oropharynx : Unremarkable
Esophagus : Unremarkable
EG Junction : Unremarkable
Cardia : Unremarkable
Fundus : Unremarkable
Body : Unremarkable
Incisura : Unremarkable
Antrum : Unremarkable
Pylorus : Unremarkable
Duodenal Bulb : Unremarkable
2nd part Duo. : Unremarkable

POST-DIAGNOSTIC (ICD-10) :

Achalasia
Gastric polyp
Duodenitis

PROCEDURE (ICD-9) :

RAPID UREASE TEST : N/A

SPECIMEN :

COMPLICATION : No immediate complication

PLAN : N/A



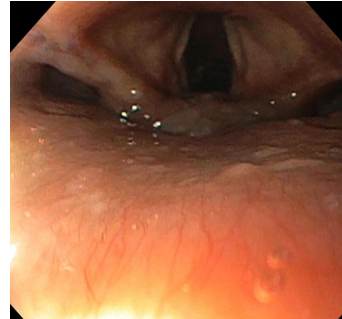

[1]



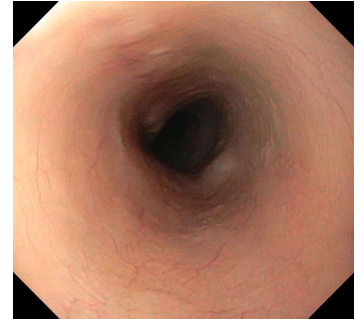

[2]



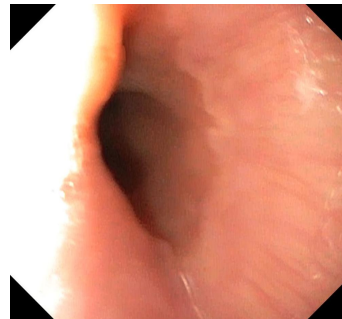

[3]



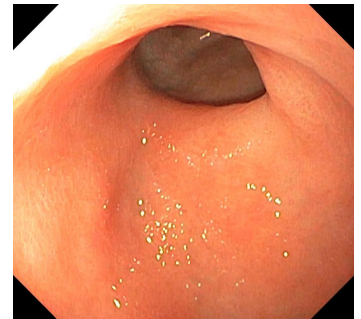

[4]



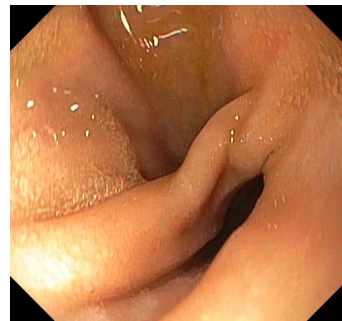

[5]

Signature _____ พญ.วรมน เจริญศรีพงษ์ ว.17930

Reported by EndoINDEX